



THE ROLE OF p53 PROTEIN EXPRESSION IN RETINOBLASTOMA

Hendrian Dwikoloso Soebago¹*, Susy Fatmariyanti², Delfitri Lutfi³, Aulanni'am⁴, Sutiman Bambang Sumitro⁵

^{1,2,3}Department of Ophthalmology, Faculty of Medicine Airlangga University, Dr. Soetomo Hospital Surabaya, East Java, Indonesia.

⁴Biochemistry Laboratory, Department of Chemistry, Mathematics and Natural Sciences Faculty of Brawijaya University, Malang, East Java, Indonesia.

⁵Department of Biology, Mathematic and Natural Sciences Faculty of Brawijaya University, Malang, East Java, Indonesia.

*** Corresponding Author: Hendrian Dwikoloso Soebago**

Department of Ophthalmology, Faculty of Medicine Airlangga University, Dr. Soetomo Hospital Surabaya, East Java, Indonesia.

Article Received on 23/04/2016

Article Revised on 13/05/2016

Article Accepted on 02/06/2016

ABSTRACT

This study was undertaken to demonstrate the expression of p53 in retinoblastoma. Thirty three retinoblastoma tissue samples of intratumoral retinoblastoma were tested with SDS-PAGE to find the expression of retinoblastoma protein, followed by Western blotting and immunohistochemistry to confirm p53 expression. The electrophoresis examination identified 10 major protein fractions with molecular weight from 103 – 14 kDa. Poorly differentiated retinoblastoma samples revealed 10 protein fractions (molecular weight 103 – 14 kDa) and well differentiated retinoblastoma revealed 9 protein fractions (molecular weight from 97 – 14 kDa). Western blot and immunohistochemistry assay using monoclonal antibody p53 showed that samples are positively expressed p53. No significant correlation was found between p53 expression and differentiation of retinoblastoma ($p < 0.429$, $C = 0,214$).

KEYWORDS: retinoblastoma, differentiation, p53 expression.

INTRODUCTION

Retinoblastoma is the most common primary intraocular malignancy in children. The incidence of retinoblastoma reported in the literature ranges from 1 in 10.000 to 1 in 34.000 live birth (Meel et al., 2012; Moll et al. 1997). Retinoblastoma arise within the retina to form soft white tumor masses that expand within the posterior chamber of the eye and if untreated commonly invade through the sclera or along the optic nerve with poor prognosis (Divan et al., 2001).

Several approaches have been undertaken for detection, diagnosis and screening of retinoblastoma. Protein expression of retinoblastoma has been reported in few studies. Combination of markers such as RB1, E2F, p53 and polycomb group has resulted in improved diagnostic of retinoblastoma. Divan et al. (2001) reported that p53 might mediate cell cycle arrest in differentiating retinoblasts, in which a differentiation program could be initiated by induction of p21. p53 is a tumor suppressor gene, located on the short arm of chromosome 17, producing a 53 kDa nuclear protein. p53 is associated with many human cancers and p53 suppressor gene pathway are present in more than 50% of all human

tumors (Holstein et al., 1991; Kumamoto H et al., 2004). p53 gene is a well known tumor suppressor gene and its product is a transcriptional factor that plays an important role in response to DNA cellular damage. It induces G1/S cell cycle arrest in order to proceed to DNA repair or apoptosis, the latter in case of irreparable damage. DNA damage, hypoxia, oncogene activation and senescence can activate p53-mediated response (Martinez J-C et al., 2005).

Retinoblastoma is one of the few tumors in which the initial genetic mutation is known. Laurie et al., (2006) suggested that retinoblastoma bypasses p53 tumor suppressor pathway because it arises from intrinsically death-resistant cells. That study proposed that inactivation of the p53 pathway promotes the transition from differentiated retinoblastoma cells with amacrine/horizontal cell features to a more immature cell with retinal progenitor cell features.

Most of the reports cited concern in various cancer. Thus very little information is available on retinoblastoma and differential type of retinoblastoma. In present study, we collected samples from tumor tissue of intratumoral

retinoblastoma then tested by electrophoresis with SDS-PAGE (sodium dodecyl polyacrylamide gel electrophoresis) to find protein expression of retinoblastoma and compare with the differentiation of retinoblastoma then confirmed the characteristic of protein by using Western blotting and immunohistochemistry assay.

MATERIAL AND METHODS

Tissue samples.

We selected 33 retinoblastoma tissue samples from Dr. Soetomo Hospital –Faculty of Medicine Airlangga University, Surabaya, Indonesia. The tissues were collected after getting informed consent from the patients. Fresh surgical specimens were immediately frozen and transported to the pathology laboratory. Samples of adjacent soft tissue and tumour were dissected and immediately frozen at -80°C. These samples were useful for immunohistochemistry test and SDS-PAGE then confirmed to Western Blotting. The presence of gross tumour tissue was assessed by histological evaluation of tissue adjacent to the fragments homogenized by the hospital's pathologist.

SDS-PAGE

SDS-PAGE is a useful tool to determine the protein profiles of tissues. Basically, the proteins of tissue can be extracted into a buffer. The gel itself was made two parts an upper "stacking gel" and a lower "separating gel." Separating gel compounded by LGB (lower gel buffer) 2600 µL, acrylamide (T-Akri) 4000 µL, ddH₂O 3400 µL, ammonium persulphate (APS) 140 µL and Tetra Methyl Diamine (TEMED) 14 µL. Stacking gel was compounded by UGB (upper gel buffer) 830 µL, acrylamide (T-Akri) 534 µL, ddH₂O 1950 µL, ammonium persulphate (APS) 40 µL and Tetra Methyl Diamine (TEMED) 4 µL. Sample was prepared 3 µL with 12 µL Tris-cl + 15 µL RSB (*Reducing Sample Buffer*).

All samples were separated by loading in respectively. The gel was then electrophoresed at constant voltage of 100V. The gel was stained by using Coomassie Brilliant Blue R-250. The molecular weight of each protein fraction was determined by using molecular weight markers as standard. The raw volume was calculated the Rf (*Retardation factor*) value of band which was a measure of relative quality of protein in each sample. The distance migrated by a polypeptide was inversely proportional to the log of the polypeptide molecular weight.

$$Rf = \frac{\text{distance migrated}}{\text{gel length}}$$

Western Blot

Western Blotting was performed as immunological analysis for specificity test of protein. Proteins were transferred to nitrocellulose PVDF membrane on <35 mA for 90 minutes. Protein result was stained with Ponceau for 5-10 minutes. Then nitrocellulose membrane

containing antigen were cut into strips and blocked for 1 hour in 5% skim milk containing PBS at room temperature. The strips were washed in PBS-tween 3 times for 5 minutes. Membrane nitrocellulose incubated with primary antibodies (*Mouse Anti-P53(wt-p53) (D2F7) Monoclonal Antibody-Bioss*) 1:600 diluted in PBS-tween skim milk 5% overnight at 4°C and washed 3 times for 5 minutes with TBST. Then membrane nitrocellulose was incubated with secondary antibody *Goat anti mouse IgG Biotin labeled* (1:1000) for 1 hour at room temperature and then washed with TBST for 3 times for 5 minutes. Then membrane nitrocellulose PVDF was incubated with SA-HRP (1:2000) peroxidase-conjugated streptavidin for 40 minutes at room temperature and then washed with TBST for 2 times for 5 minutes, added by substrat AEC or western blue substrat for 30 minutes and stopped by ddH₂O until band appear. Protein result was confirmed with nalcil marker stained.

Immunohistochemistry Test

The immunohistochemistry test was performed on formalin-fixed, paraffin embedded retinoblastoma tissue samples. Three-micrometer tissue sections were placed on coated slides and allowed to dry overnight. After deparaffinization and rehydration, antigen unmasking was performed by using citrate buffer for 25 minutes. Endogenous peroxidase activity was quenched by using 15 minutes incubation in 3% diluted hydrogen peroxide (H₂O₂). For blocking nonspecific binding, Dakocytomation (*Peroxidase blocking reagen S200/30-2*) was applied to the sections and then they were incubated at room temperature, with primary antibodies against p53 (CME298 AK,BK; *BIOCARE®*) at a dilution of 1:50 for 1 hour. After washing with phosphate-buffered saline (PBS), slides were incubated with biotin-labeled secondary antibody (*Trekkte Universal Link*) for 20 minutes.

Primary antibody binding was localized in tissues using peroxidase-conjugated streptavidin (*Trekavidin-HRP Label*) and 3,3-diaminobenzidine tetrahydrochloride (DAB) was used as the chromogen, according to manufacturer's instructions. The slides were counterstained with hematoxylin, dehydrated and mounted. In parallel, known positive and negative controls were used. As positive control for p53, colorectal cancer sections were used. The immunohistochemistry slides were evaluated by an experienced pathologist, who was blind to the clinical and pathological features of the patients. The intensity of the staining was graded with proportion of percentage of positive staining in two categories: <10% and ≥ 10%.

Statistical Analysis

Statistical analysis was carried out by using the Mann-Whitney test to assess the statistical significant difference between protein expression of differentiated retinoblastoma. The correlations between immunohistochemical results and clinicopathologic

variables were analyzed by the Chi-Square Test. Data were presented as percentage and mean \pm SD and differences between groups were analyzed by using SPSS 15 software. A p value <0.05 was statistically significant.

The current study was undertaken on 33 patients with retinoblastoma. Retinoblastoma patients were at the age of 1-154 months with mean of 45.70 ± 32.165 months and consisted of 57.6% (19) male and 42.4% (14) female patients (table.1).

RESULTS

Table 1. Clinical data, histopathology grading, and molecular weight of protein (kDa) in the 33 patients with retinoblastoma.

Patient no.	Age (months)/ Sex	Differentiated	Molecular Weight (kDa)									
			103	98	85	72	66	60	53	36	33	14
1	63/M	Poorly	ND	ND	D	D	ND	D	D	D	ND	D
2	105/F	Poorly	ND	ND	D	ND	ND	ND	D	ND	ND	D
3	19/M	Poorly	ND	ND	D	D	ND	D	D	D	ND	D
4	98/M	Poorly	ND	ND	D	D	ND	D	D	ND	D	D
5	24/F	Poorly	ND	D	D	D	ND	ND	D	ND	ND	D
6	62/F	Poorly	ND	D	D	D	ND	ND	D	ND	ND	D
7	30/M	Well	ND	ND	D	ND	ND	ND	D	ND	ND	D
8	36/F	Poorly	ND	D	D	D	ND	ND	D	ND	D	D
9	18/M	Poorly	D	D	D	D	D	D	D	D	ND	D
10	45/M	Well	ND	ND	D	D	ND	D	D	D	ND	D
11	84/F	Poorly	ND	D	D	ND	D	D	D	ND	ND	D
12	36/M	Well	ND	ND	D	ND	ND	ND	D	ND	ND	D
13	40/F	Well	ND	ND	D	D	ND	ND	D	ND	ND	D
14	54/M	Poorly	ND	D	D	D	D	D	D	ND	D	D
15	18/M	Well	ND	D	D	D	D	D	D		D	D
16	3/F	Poorly	ND	ND	D	D	ND	ND	D	D	ND	D
17	34/F	Poorly	ND	D	D	D	ND	ND	D	ND	ND	D
18	1/F	Well	ND	ND	D	D	ND	ND	D	ND	ND	D
19	42/M	Poorly	ND	D	D	D	ND	ND	D	ND	ND	D
20	54/M	Poorly	ND	D	D	D	ND	D	D	ND	D	D
21	60/M	Well	ND	ND	D	ND	ND	ND	D	ND	ND	D
22	12/M	Poorly	ND	D	D	D	D	D	D	D	ND	D
23	30/F	Poorly	ND	ND	D	D	ND	D	D	ND	ND	D
24	55/F	Poorly	ND	ND	D	D	ND	ND	D	ND	D	D
25	35/F	Poorly	ND	D	D	D	ND	ND	D	D	ND	D
26	154/F	Poorly	ND	ND	D	D	D	D	D	D	ND	D
27	36/M	Poorly	ND	ND	D	ND	ND	ND	D	ND	ND	D
28	29/M	Well	ND	ND	D	D	ND	D	D	ND	ND	D
29	36/F	Well	ND	ND	D	D	ND	ND	D	ND	ND	D
30	30/M	Poorly	ND	ND	D	D	D	D	D	ND	ND	D
31	33/M	Poorly	ND	D	D	ND	ND	ND	D	ND	ND	D
32	32/M	Well	ND	D	D	D	ND	ND	D	ND	ND	D
33	100/M	Poorly	ND	ND	D	D	ND	ND	D	ND	ND	D

D = done

ND = not done

This study was conducted on 33 retinoblastoma tissue samples, 23 samples (69.70%) from patients with poorly differentiated retinoblastoma, 0 sample (0%) moderate differentiated retinoblastoma and 10 samples (30.30%) from patient with well differentiated retinoblastoma. Detection of these variations in protein expression level was a measure of qualitative analysis. This procedure identified 10 major protein fractions with molecular weight from 103 – 14 kDa.

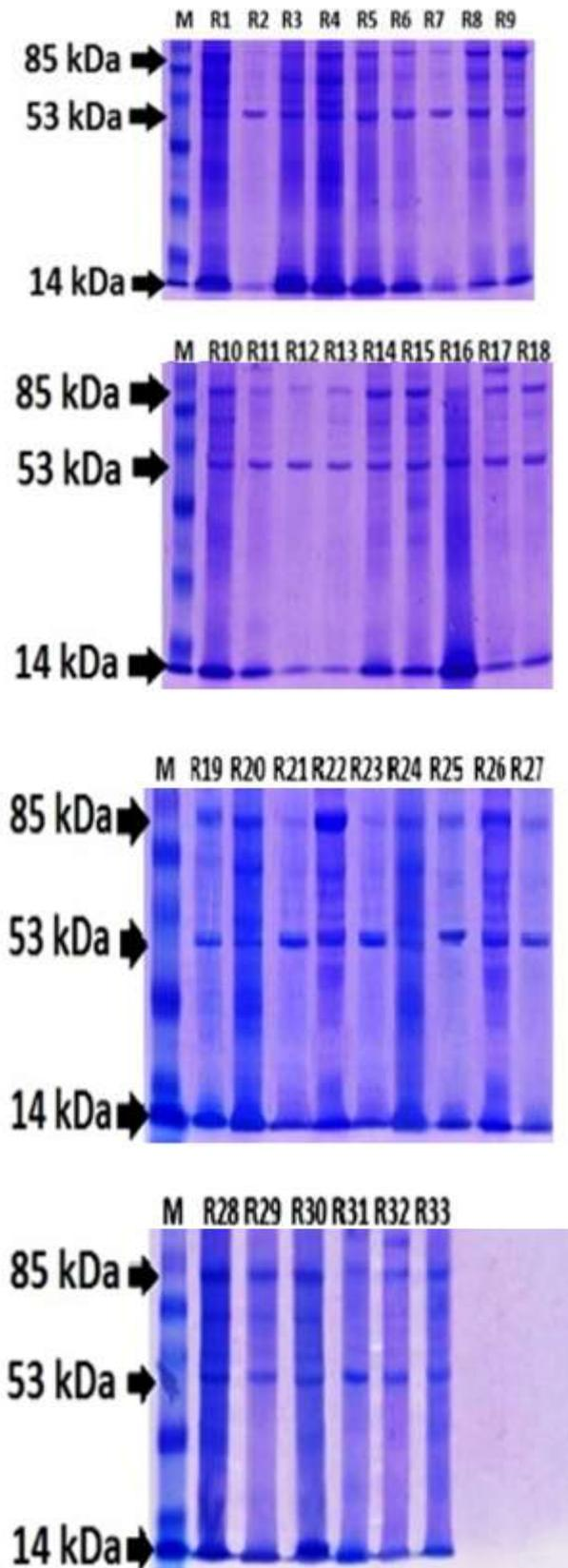

Figure 1. Protein Profile of Retinoblastoma by SDS-PAGE.

M: Protein size markers (from bottom to top): 21, 28, 37, 47, 61, 59, 116, and 200 kDa; 1-33: sample number

(poorly differentiated retinoblastoma: R1-6, R8-9, R11, R14, R16-17, R19-20, 22-27; well differentiated retinoblastoma: R7, R10, R12, R13, R15, R18, R21, R28, R29, R32).

Electrophoresis examination of 23 poorly differentiated samples revealed 10 protein fractions with molecular weight from 103 – 14 kDa. Protein fractions of molecular weight 103 kDa appeared in sample R9, R22 and R26. Protein fractions of minimal molecular weight 14 kDa were expressed in all poorly differentiated retinoblastoma samples.

Well differentiated retinoblastoma had 9 protein fractions with molecular weight from 97 – 14 kDa. Protein fractions of maximal molecular weight was expressed in sample R15 and R32. Meanwhile the minimal molecular weight was expressed in all well differentiated retinoblastoma samples.

The expression of protein fractions from all samples revealed an equal pattern of electrophoresis result. Electrophoresis examination from all samples showed that 3 protein fractions which were always expressed were 85 kDa, 53 kDa and 14 kDa. The third protein was expressed both on poorly differentiated retinoblastoma and well differentiated retinoblastoma (**Figure 1**). Statistical analysis of molecular weight was not significantly different in poorly differentiated retinoblastoma and well differentiated retinoblastoma ($p=0.169, \alpha<0.05$).

Three protein fractions which were always expressed from electrophoresis examination, it was followed by Western Blotting only 53 kDa to confirm the molecular weight of the p53.

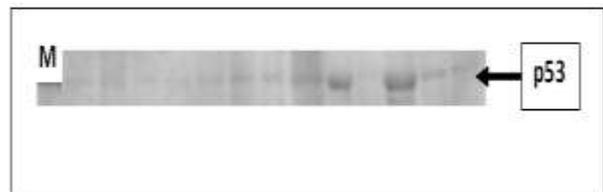

Figure 2. Result of Confirmation of p53 antibody by Western Blotting

Retinoblastoma antigen react with p53 monoclonal antibody in WB method. Positive reaction of antigen-antibody is indicated by appearance of bold band. The result confirm a positive reaction of p53 at 53 kDa region. From 33 samples only 6 samples (18%) confirmed positive reaction with p53 monoclonal antibody. From 33 retinoblastoma samples being tested, 13% (3/23) poor differentiated retinoblastoma samples express positive p53 and 30% (3/10) well differentiated retinoblastoma samples express positive p53. No significant correlation was found between p53 and differentiated retinoblastoma ($p < 0.246, C = 0,198$).

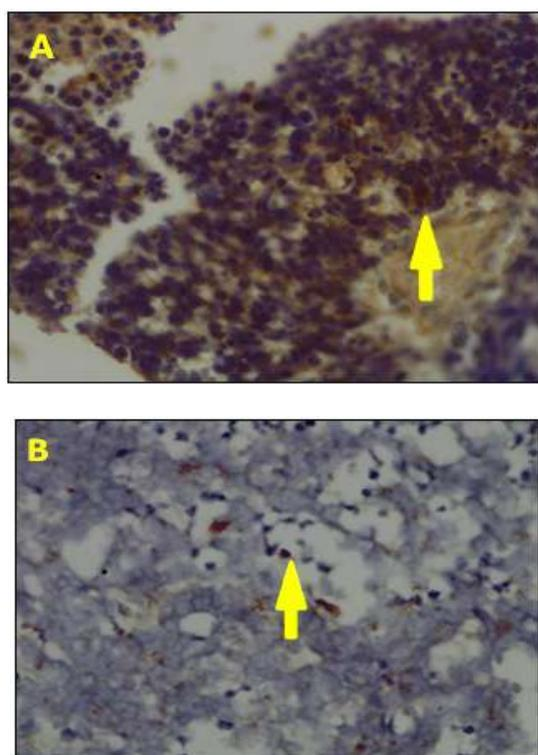

Figure 3. Immunohistochemical determination of p53 in a well differentiated (A) and a poor differentiated (B) retinoblastoma sample. Shown are positive p53 cells (arrow) with brown nucleoplasm (Magnification 400x).

This was in accordance with immunohistochemistry result. From 33 retinoblastoma samples being tested, 21% (5/23) poor differentiated retinoblastoma samples express positive p53 and 21% (2/10) well differentiated retinoblastoma samples express positive p53. No significant correlation was found between p53 and differentiated retinoblastoma ($p < 0.911$, $C = 0,020$).

Table 3: Correlation of p53 immunohistochemistry expression with differentiated Retinoblastoma in Western Blotting and Immunohistochemistry

Methods	Poor Differentiated	Well Differentiated	p-value
Western Blotting	3/23(13%)	3/10 (30%)	0.429
Immunohistochemistry	5/23 (21%)	2/10 (20%)	

No significant correlation was found between p53 and differentiated retinoblastoma using both methods ($p < 0.429$, $C = 0,214$).

DISCUSSION

Electrophoresis examination from all retinoblastoma samples showed that 10 fraction proteins expressed, 103 kDa, 98 kDa, 85 kDa, 72 kDa, 66 kDa, 60 kDa, 53 kDa, 36 kDa, 33 kDa and 14 kDa. But from all samples, three protein fractions were always seen both in poorly and well differentiated retinoblastoma, which are 85 kDa, 52 kDa and 14 kDa. It has shown that the proteins play a role in retinoblastoma, both poorly differentiated retinoblastoma and well differentiated retinoblastoma.

Poor differentiated and well differentiated retinoblastoma showed insignificant result from SDS-PAGE. All samples express protein with molecular weight 53 kDa. This result confirmed with Western Blot test and showed 18% from all protein expression with molecular weight 53 kDa is p53. It is indicated that protein with molecular weight 53 kDa in retinoblastoma mostly not p53. Western Blott test result reinforced with immunohistochemistry test that showed expression between poor differentiated and well differentiated retinoblastoma has no significant difference ($p < 0.429$, $C = 0,214$).

While the protein with a molecular weight of 53 might include the p53. p53 is a 53 kDa. p53's most recognised functions of eliciting apoptosis, cell cycle arrest and senescence, more recent studies had discovered that limit angiogenesis, regulate autophagy and directly influence survival proteins in the mitochondria, mRNA processing and DNA repair pathways. p53 is frequently mutated in about 50% of human tumours and the remainings seem to have malfunctions in its pathways. This strongly suggests that most cancer cells are defective either in p53 or in its pathways and p53 malfunction is considered one of the most common mechanisms in tumor development. (Kim and Dass, 2011; Teodoro JG et al., 2007; Maiuri MC et al., 2010; Brown CJ et al., 2009).

Protein with molecular weight 53 kDa apparently not only p53. Protein that play a role in formation neoplasia process in retinoblastoma could have a variety protein with molecular weight 53 kDa, including Ca binding glycoprotein that function as Ca²⁺-pump protein (Lehotsky et al., 1993), CH-ILKBP (calponin homology domain-containing integrin-linked kinase (ILK)-binding protein that function as cell-matrix adhesion) (Zamir and Geiger, 2001; Fukuda et al., 2003) and filensin on lens

filament (Sandilands A *et al.*, 1995), ACTL6A actin like 6A that function on cell transcription process and express in cell nucleus (Anagnostopoulos AK *et al.*, 2005). All of these protein have the possibility to express on retinoblastoma and another cancer. Beside that, there is enzyme with molecular weight 53 kDa which is EPHX-1 (epoxide hydrolase-1) that play a role in microsomal epoxide catabolic process that change hydrocarbon polycyclic into metabolite carcinogenic, there are lots in lung and kidney cancer (Lin, *et al.*, 2007).

Sitorus (2009) said that retinoblastoma possessed paradox appearance in apoptosis. Retinoblastoma grow because the homeostatic control mechanisms that maintain the appropriate number of cells in normal tissues are defective, leading to an imbalance between cell proliferation and cell death. Generally, retinoblastoma possess an increasing proliferative appearance and so does apoptosis. Divan *et al.* (2001) said that apoptosis was spatially associated with increased p53 expression and might be p53 mediated in poorly differentiated tumors, but in well-differentiated tumors apoptosis did not colocalize with p53 and maybe p53 independent.

Loss of RB1 gene in retinoblastoma process is the early key of inactivation process of p53 pathway. When Rb pathway inactivated, retina formation and proliferation process begin from activation of Arf-MDM/MDMX-p53 pathway. MDM2 (*mouse double minute 2*), which encodes a protein capable of binding to the N-terminal region of p53 and negatively regulate its function. Besides, MDM2 protein (Mdm2) functions as an E3 ubiquitin ligase, which promotes degradation of p53, triggering its nuclear exportation and proteasomal destruction (Wallace *et al.*, 2006). MDM2 as p53 suppressor play a role in neoplasia process in retinoblastoma (Ying *et al.*, 2008).

Role of p53 protein in research result showed there is no difference in retinoblastoma differentiated process (well or poor). This is showed that p53 do not play a specific role and retinoblastoma malignancy do not depend on p53.

CONCLUSION

p53 isolated from retinoblastoma patient has a 53 kDa molecular weight. p53 is tumor suppressor gene, but p53 in both poor and well differentiated retinoblastoma are inactive with low expression p53 on Western Blotting 18% (6/33) and 21% (7/33) on immunohistochemistry test. It showed that p53 do not play significant role in retinoblastoma.

REFERENCES

1. Anagnostopoulos AK, Vougas K, Kolialexi A, *et al.* (2005). The Protein Profile of the Human Immature T-cell Line CCRF-CEM. *Cancer Genomics & Proteomics*, 2: 271-300.
2. Brown CJ, Lain S, Verma CS, *et al.* (2009). Awakening guardian angels: drugging the p53 pathway. *Nat Rev Cancer*, 9: 862-73.
3. Burkhart DL, Sage J (2008). Cellular mechanisms of tumour suppression by the retinoblastoma gene. *Nat Rev Cancer*, 8: 671-82.
4. Caganova, M (2011). The Role of Ezh2 in B Cell Development and Adaptive Immunity. Dissertation. European School of Molecular Medicine (SEMM), University of Milan and University of Naples "Federico II". Faculty of Medicine, Divan A, Lawry J, *et al.* (2001). p53 and p21waf-1 Expression Correlates with Apoptosis or Cell Survival in Poorly Differentiated, but not Well-Differentiated, Retinoblastomas. *Cancer Research*, 61: 3157-63.
5. Dominguez-Brauer C, Brauer PM, *et al.* (2010). Tumor suppression by ARF. Gatekeeper and caretaker. *Cell Cycle*, 9: 86-9.
6. Eagle, RC (2009). High-risk features and tumor differentiation in retinoblastoma. A retrospective histopathologic study. *J. Arch. Pathol Lab Med*, 133: 1203-9.
7. Fukuda T, Guo L, *et al.* (2003). CH-ILKBP regulates cell survival by facilitating the membrane translocation of protein kinase B/Akt. *The Journal of Cell Biology*, 160: 7.
8. Gupta, A, Cao W, Sadashivaiah K, *et al.* (2013). Promising Noninvasive Cellular Phenotype in Prostate Cancer Cells Knockdown of Matrix Metalloproteinase 9. *J Sci World. Hindawi Pub Co*, 1-13.
9. Hollstein M, Sidransky D, *et al.* (1991). p53 mutations in human cancers. *Science*, 253: 49.
10. Kim SH, Dass CR (2011). p53-targeted cancer pharmacotherapy: move towards small molecule compounds. *J Pharm and Pharmacol*, 63: 603-10.
11. Knudson, AG (2001). Two genetic hits (more or less) to cancer. *Nature Reviews*, 1: 157-70.
12. Kumamoto H *et al.* (2004). p53 gene status and expression of p53, MDM2 and p14ARF proteins in ameloblastomas. *Journal of Oral Pathology and Medicine*, 33: 292-9.
13. Laurie NA, Donovan SL, Shih CS, *et al.* (2006). Inactivation of the p53 pathway in retinoblastoma. *Nature*, 444(7115): 61-6.
14. Lin TS, Huang HH, Fan YH, *et al.* (2007). Genetic polymorphism and gene expression of microsomal epoxide hydrolase in non-small cell lung cancer. *Oncology Reports*, 17: 565-72.
15. Maiuri MC, Galluzzi L, Morselli E, *et al.* (2010). Autophagy regulation by p53. *Curr Opin Cell Biol*, 22: 181-5.
16. Martinez J-C *et al.* (2005). MDM2 overexpression and focal loss of p14/ARF expression may deregulate the p53 tumour suppressor pathway in meningeal haemangiopericytomas. Study by double immunofluorescence and laser scanning confocal microscopy. *Histopathology*, 46: 184-94.
17. Meel R, Radhakrishnan V, Bakhshi S (2012). Current therapy and recent advances in the

- management of retinoblastoma. *Indian J Med Paediatr Oncol*, 33(2): 80–8.
18. Moll AC, Kuik DJ, Bouter LM, Otter et al. (1997). Incidence and survival of retinoblastoma in the Netherlands: a register based study 1862–1995. *British J Ophthalm*, 81: 559–62.
 19. Sitorus RS, Gumay S, Valk PVD (2009). The apoptosis paradox in retinoblastoma. Natural compounds and their role in apoptotic cell signaling pathways. *Ann NY Acad Sci*, 1171: 77-86.
 20. Teodoro, JG, Evans SK, Green MR (2007). Inhibition of tumor angiogenesis by p53: a new role for the guardian of the genome. *J Mol Med*, 85: 1175–86.
 21. Viatour P, Sage J (2011). Newly identified aspects of tumor suppression by RB. *Disease Models & Mechanisms*, 4: 581-5.
 22. Wallace VA (2006). Second step to retinal tumours. *Nature*, 444: 2.
 23. Yu JC, Shen CY (2002). Two-hit Hypothesis of Tumor Suppressor Gene and Revisions. *J Med Sci*, 22(1): 13-8.