

Volume - 10

No. 7

July-2017

ISSN: 0972-8988

EISSN: 2231-0916



NAAS Rating : 5.71

Indexed in ESCI-Thomson Reuters, PubMed,  
PubMed Central, DOAJ, Scopus, CABI, CAS etc.

---

---

# Veterinary World

Open access and peer reviewed journal

---

---



**Editorial office**

Veterinary World,  
Star, Gulshan Park,  
NH-8A, Chandrapur Road,  
Wankaner - 363621,  
Dist. Morbi, Gujarat, India  
Website: [www.veterinaryworld.org](http://www.veterinaryworld.org)  
E-mail: [editorveterinaryworld@gmail.com](mailto:editorveterinaryworld@gmail.com)



# Veterinary World

**Editorial Office:** Veterinary World, Star, Gulshan Park, NH-8A, Chandrapur Road, Wankaner - 363621, Dist. Morbi, Gujarat, India

ISSN: 0972-8988, EISSN: 2231-0916, [www.veterinaryworld.org](http://www.veterinaryworld.org)

## Editor-in-Chief

Anjum V. Sherasiya - Ex-Veterinary Officer, Department of Animal Husbandry, Gujarat State, India

## Associate Editors

Shambhunath Choudhary - Department of Biomedical & Diagnostic Sciences, College of Veterinary Medicine, The University of Tennessee, 2407 River Drive, Room A 201, Knoxville, TN 37996, U.S.A.

Suresh H. Basagoudanavar - FMD Vaccine Research Laboratory, IVRI, Bangalore, Bangalore- 560024, Karnataka, India

## Editorial board

R. G. Jani - Coordinator Wildlife Health, Western Region Centre, Indo-US Project, Department of Veterinary Medicine, Veterinary College, Anand - 388001, Gujarat, India

G. N. Gongal - Technical Officer, WHO South-East Asia Regional Office, New Delhi -110002, India

Ranganath Mamidi - Dr. Julian E Stelzer's Lab, Department of Physiology & Biophysics, Medical School, Case Western Reserve University, Cleveland, OH - 44106, U.S.A.

Md. Tanvir Rahman - Department of Microbiology and Hygiene, Faculty of Veterinary Science, Bangladesh Agricultural University, Mymensingh-2202, Bangladesh

Deepmala Agarwal - Cancer Prevention Laboratory, Pennington Biomedical Research Center, Baton Rouge, LA, U.S.A.

Foud Kasim Mohammad - Professor, Department of Pharmacology & Toxicology, Vice President for Administrative & Financial Affairs, University of Mosul, P.O. Box 11136, Mosul, Iraq

Abdel-Baset Nasr Sayed Ahmed - Professor and Head, Department of Animal Nutrition and Clinical Nutrition, Faculty of Veterinary Medicine, Assiut University, Assiut, Egypt

Nicole Borel - Department of Pathology, Vetsuisse Faculty, University of Zurich, CH-8057 Zürich, Switzerland

B. A. Lubisi - Virology, MED Programme, ARC - Onderstepoort Veterinary Institute, No. 100 Old Soutpan Road, Onderstepoort, Tshwane, 0110, South Africa

Kumar Venkitanarayan - Associate Professor, Graduate Programs Chair, Honors and Pre-Vet Programs Advisor, Department of Animal Science, University of Connecticut, Storrs, CT 06269, U.S.A.

Kemin Xu - Department of Veterinary Medicine, University of Maryland, College Park College Park, MD, 20742, U.S.A.

Vassilis Papatziros - Faculty of Veterinary Medicine, Department of Medicine (Porcine Medicine), University of Thessaly, Thessaly, Greece

Mathias Devreese - Laboratory of Pharmacology and Toxicology, Faculty of Veterinary Medicine, Ghent University, Belgium

Sumeet Sharma - Edmonton North Animal Hospital, Edmonton, Alberta, T5X 3Y7, Canada

K. P. Singh - School of Medicine and Dentistry, University of Rochester, Department of Environmental Medicine, Room: 4-6820, 601 Elmwood Avenue, Box-EHSC, Rochester, New York-14620, U.S.A.

Raj Mohan Raja Muthiah - Massachusetts General Hospital, Harvard Medical School, Boston, Massachusetts, U.S.A.

Ashok K. Chockalingam - Division of Applied Regulatory Science, U.S. Food and Drug Administration, 10903, New Hampshire Avenue, Silver Spring, Maryland 20993, U.S.A.

Ashutosh Wadhwa - Poxvirus and Rabies Branch, Division of High-Consequence Pathogens and Pathology, National Center for Emerging and Zoonotic Infectious Diseases, Centers for Disease Control and Prevention, 1600 Clifton Road, NE, Mail Stop G33, Atlanta, GA 30333, U.S.A.

Luiz Otavio Pereira Carvalho - Laboratory of Immunomodulation and Protozoology, Oswaldo Cruz Institute, Ministry of Health (Brazil), Pavilhão "108" - Sala: 09, Av. Brasil, 4365 - Manguinhos, Rio de Janeiro - RJ, CEP: 21040-360, Brazil.

Editorial office contact person: Anjum V. Sherasiya, email: [editorveterinaryworld@gmail.com](mailto:editorveterinaryworld@gmail.com)

**Ratings of Veterinary World:** NAAS - National Academy of Agricultural Sciences - 5.71, Scimago Journal Rank - 0.265, Citescore - 0.49, SNIP - Source Normalized Impact per Paper - 0.600

## Indexing and abstracting

Academic Journals Database, AGORA, AGRICOLA, AGRIS, CABI, CAS, DOAJ, EBSCO, ESCI - Thomson Reuters, Gale, Google Scholar, HINARI, Index Scholar, Indian Animal Science Abstracts, Indian Science Abstracts, JournalSeek, Open J-gate, ProQuest, PubMed, PubMed Central, SCOPUS, TEEAL

## Publisher: Veterinary World

Veterinary World is an open access journal, each issue available free of cost at [www.veterinaryworld.org](http://www.veterinaryworld.org).

We accept online submission only. For more information regarding submission and publication charges, please visit [www.veterinaryworld.org](http://www.veterinaryworld.org)

Printed and Published by Dr. Anjum V. Sherasiya on behalf of Veterinary World. Printed and Published at Star, Gulshan Park, N.H. 8A, Chandrapur Road, Wankaner-363621, Dist. Morbi, Gujarat, India.  
Editor-in-Chief: Dr. Anjum V. Sherasiya

---

# Veterinary World

---

ISSN: 0972-8988, EISSN: 2231-0916, [www.veterinaryworld.org](http://www.veterinaryworld.org)

---

**Volume-10**

**No.7**

**July-2017**

---

The articles in Veterinary World are open access articles licensed under the terms of the Creative Commons Attribution 4.0 International License (<http://creativecommons.org/licenses/by/4.0/>), which permits unrestricted use, distribution, and reproduction in any medium, provided you give appropriate credit to the original author(s) and the source, provide a link to the Creative Commons license, and indicate if changes were made. The Creative Commons Public Domain Dedication waiver (<http://creativecommons.org/publicdomain/zero/1.0/>) applies to the data made available in this article, unless otherwise stated.

---

Research (Published online: 01-07-2017)

1. Screening method for *Staphylococcus aureus* identification in subclinical bovine mastitis from dairy farms  
Natapol Pumipuntu, Suphang Kulpeanprasit, Sirijan Santajit, Witawat Tunyong, Thida Kong-ngoen, Woranich Hinthong and Nitaya Indrawattana  
Veterinary World, 10(7): 721-726

Research (Published online: 02-07-2017)

2. Performance of broiler chicken fed multicarbohydrases supplemented low energy diet  
Kumar Govil, Sunil Nayak, R. P. S. Baghel, A. K. Patil, C. D. Malapure and Dinesh Thakur  
Veterinary World, 10(7): 727-731

Research (Published online: 03-07-2017)

3. Cuticular surface damage of *Ascaridia galli* adult worms treated with *Veitchia merrillii* betel nuts extract in vitro  
Ummu Balqis, Muhammad Hambal, Rinidar, Farida Athaillah, Ismail, Azhar, Henni Vanda and Darmawi  
Veterinary World, 10(7): 732-737

Research (Published online: 04-07-2017)

4. Detection and characterization of pathogenic *Pseudomonas aeruginosa* from bovine subclinical mastitis in West Bengal, India  
S. Banerjee, K. Batabyal, S. N. Joardar, D. P. Isore, S. Dey, I. Samanta, T. K. Samanta and S. Murmu  
Veterinary World, 10(7): 738-742

Research (Published online: 05-07-2017)

5. Anti-diarrhea activity of the aqueous root bark extract of *Byrsocarpus coccineus* on castor oil-induced diarrhea in Wistar rats  
Sunday A. Ejeh, Patrick Onyeyili and Samson E. Abalaka  
Veterinary World, 10(7): 743-747

Research (Published online: 06-07-2017)

6. Noninvasive assessment of gastrointestinal parasites infection in freeranging wild herbivores and adjoining livestock of Panna Tiger Reserve, Madhya Pradesh, India  
Abhay Sengar, A. B. Shrivastav, K. P. Singh and Amol Rokde  
Veterinary World, 10(7): 748-751

Research (Published online: 07-07-2017)

7. Repair of segmental radial defect with autologous bone marrow aspirate and hydroxyapatite in rabbit radius: A clinical and radiographic evaluation  
Kalbaza Ahmed Yassine, Benchohra Mokhtar, Hemida Houari, Amara Karim, and Melizi Mohamed  
Veterinary World, 10(7): 752-757

Research (Published online: 08-07-2017)

8. Evaluation of crude larval protein and recombinant somatic protein 26/23 (rHcp26/23) immunization against *Haemonchus contortus* in sheep  
Omnia M. Kandil, Khaled A. Abdelrahman, Hatem A. Shalaby, Seham H. M. Hendawy, Nadia M. T. Abu El Ezz, Somia A. Nassar and James E. Miller  
Veterinary World, 10(7): 758-763

Research (Published online: 10-07-2017)

9. Effects of commonly used chemical fertilizers on development of free-living stages of *Haemonchus contortus* in experimentally infected pasture  
Tapas Kumar Roul, Mitra Rajan Panda, Bijayendranath Mohanty, Kautuk Kumar Sardar, Manaswini Dehuri, Ananta Hembram and Trilochan Mohapatra  
Veterinary World, 10(7): 764-768

---

Research (Published online: 11-07-2017)

10. Serotyping, antibiotic susceptibility, and virulence genes screening of *Escherichia coli* isolates obtained from diarrheic buffalo calves in Egyptian farms

Ashraf S. Hakim, Shimaa T. Omara, Sohier M. Syame and Ehab A. Fouad

Veterinary World, 10(7): 769-773

Research (Published online: 13-07-2017)

11. Prevalence and antimicrobial resistance pattern of Shiga toxigenic *Escherichia coli* in diarrheic buffalo calves

M. Srivani, Y. Narasimha Reddy, K. V. Subramanyam, M. Ramakoti Reddy and T. Srinivasa Rao

Veterinary World, 10(7): 774-778

Research (Published online: 15-07-2017)

12. Semen characteristics, extension, and cryopreservation of Rusa deer (*Rusa timorensis*)

Wan-Nor Fitri, Haron Wahid, Yusoff Rosnina, Faez Firdaus Abdullah Jesse, Zainal Abidin Aimi-Sarah, Mohd Lila Mohd-Azmi, Che' Amat Azlan, Muhammad Rashid Azrolharith, Innocent Damudu Peter and Falah Hasan Ali Baiee

Veterinary World, 10(7): 779-785

Research (Published online: 16-07-2017)

13. Alterations in lipid profile in neonatal calves affected by diarrhea

K. Bozukluhan, O. Merhan, H. I. Gokce, H. A. Deveci, G. Gokce, M. Ogun and S. Marasli

Veterinary World, 10(7): 786-789

Research (Published online: 19-07-2017)

14. Phenotypic approach artemisinin resistance in malaria rodent as in vivo model

Lilik Maslachah, Thomas V. Widiyatno, Lita Rakhma Yustinasari and Hani Plumeriastuti

Veterinary World, 10(7): 790-797

Research (Published online: 20-07-2017)

15. Identification of *Toxocara* spp. eggs in dog hair and associated risk factors

Tania O. Rojas, Camilo Romero, Rafael Heredia, Linda G. Bautista and Galia Sheinberg

Veterinary World, 10(7): 798-802

Research (Published online: 21-07-2017)

16. Antibiotic and heavy metal resistance of *Aeromonas hydrophila* and *Edwardsiella tarda* isolated from red hybrid tilapia (*Oreochromis* spp.) coinfecting with motile aeromonas septicemia and edwardsiellosis

S. W. Lee and W. Wendy

Veterinary World, 10(7): 803-807

Research (Published online: 23-07-2017)

17. Effects of herbal ointment containing the leaf extracts of Madeira vine (*Anredera cordifolia* (Ten.) Steenis) for burn wound healing process on albino rats

✓ Wiwik Misaco Yuniarti and Bambang Sektiari Lukiswanto

Veterinary World, 10(7): 808-813

Research (Published online: 23-07-2017)

18. Characterization of *Salmonella Gallinarum* isolates from backyard poultry by polymerase chain reaction detection of invasion (*invA*) and *Salmonella* plasmid virulence (*spvC*) genes

Susmita Pal, Samir Dey, Kunal Batabyal, Abhiroop Banerjee, Siddhartha Narayan Joardar, Indranil Samanta and Devi Prasad Isore

Veterinary World, 10(7): 814-817

Research (Published online: 24-07-2017)

19. Baseline hematology and serum biochemistry results for Indian leopards (*Panthera pardus fusca*)

Arun Attur Shanmugam, Sanath Krishna Muliya, Ajay Deshmukh, Sujay Suresh, Anukul Nath, Pa Kalaigan, Manjunath Venkataravanappa and Lyju Jose

Veterinary World, 10(7): 818-824

Research (Published online: 28-07-2017)

20. Probiotic characterization of lactic acid bacteria isolated from swine intestine

K. Balasingham, C. Valli, L. Radhakrishnan and D. Balasuramanyam

Veterinary World, 10(7): 825-829

Research (Published online: 29-07-2017)

21. Serogrouping and antibiotic resistance of *Escherichia coli* isolated from broiler chicken with colibacillosis in center of Algeria

Zehor Halfaoui, Nabil Mohamed Menoueri and Lyes Mohamed Bendali

Veterinary World, 10(7): 830-835

Research (Published online: 31-07-2017)

22. Effect of paddy straw plus nonforage fiber sources based complete rations with different levels of neutral detergent fiber on hemato-biochemical and mineral profile of lactating dairy cows

Biju Chacko, K. M. Syam Mohan, K. Ally, K. Shyama, K. S. Anil and C. T. Sathian

Veterinary World, 10(7): 836-842

\*\*\*\*\*



## Effects of herbal ointment containing the leaf extracts of Madeira vine (*Anredera cordifolia* (Ten.) Steenis) for burn wound healing process on albino rats

Wiwik Misaco Yuniarti and Bambang Sektiari Lukiswanto

Department of Clinical Science, Faculty of Veterinary Medicine, Universitas Airlangga, Mulyorejo, Kampus C Unair, Surabaya 60115, Indonesia.

**Corresponding author:** Wiwik Misaco Yuniarti, e-mail: [wiwikmisaco@yahoo.com](mailto:wiwikmisaco@yahoo.com)

**Co-author:** BSL: [bamsekti@yahoo.com](mailto:bamsekti@yahoo.com)

**Received:** 03-02-2017, **Accepted:** 12-06-2017, **Published online:** 23-07-2017

**doi:** 10.14202/vetworld.2017.808-813 **How to cite this article:** Yuniarti WM, Lukiswanto BS (2017) Effects of herbal ointment containing the leaf extracts of Madeira vine (*Anredera cordifolia* (Ten.) Steenis) for burn wound healing process on albino rats, *Veterinary World*, 10(7): 808-813.

### Abstract

**Aim:** Skin burn is a health problem that requires fast and accurate treatment. If not well-treated, the burn will cause various damaging conditions for the patient. The leaf extract of Madeira vine (*Anredera cordifolia* (Ten.) Steenis), or popularly known as Binahong in Indonesia, has been used to treat various diseases. The purpose of this research is to determine the effects of leaf extracts of Madeira vine (*A. cordifolia* (Ten.) Steenis) on skin burn healing process in rats as an animal model.

**Materials and Methods:** In this research, there were four treatment groups: G0, G1, G2, and G3, each consisting of five rats. All these rats were given skin burns, using hot metal plates. Then, sulfadiazine was given to G0, 2.5% leaf extract of Madeira vine was given to G1, 5% extract was given to G2, and 10% extract was given to G3, for straight 14 days topically, 3 times a day. At the end of the treatment period, skin excisions were conducted, and histopathological examination was carried out.

**Result:** Microscopic observation on the wound healing process on the collagen deposition, polymorphonuclear infiltration, angiogenesis, and fibrosis showed that G2 had a significant difference with G0, G1, and G3 ( $p < 0.05$ ), while group G0 was significantly different from G1 and G3 ( $p < 0.05$ ). The better burn healing process on G2 allegedly because of the activity of flavonoid, saponin, and tannin, contained in the Madeira vine, which have the antioxidant, anti-inflammatory, and antibacterial effects.

**Conclusion:** The ointment from the 5% leaf extract of Madeira vine (*A. cordifolia* (Ten.) Steenis) has been proven to be effective to be used for topical burn therapy.

**Keywords:** burn wound, leaf extract of Madeira vine, wound healing.

### Introduction

Burn is defined as destruction found in the epidermal tissue, dermal tissue, or deeper tissues, due to contact with thermal, chemical, or electrical agents [1]. Burn does not only cause skin damage, but this also affects the entire system of the patient's body. In patients with extensive burns, their bodies might not be able to tolerate the condition any longer which causes various complications including death, and thus require special treatments [2].

World Health Organization estimates that every year there are approximately 265 thousand deaths caused by burns on humans. The incidence and burn-related death are 7 times higher in areas with low to middle per capita incomes, and almost half of these occurred in South East Asia [3].

The process of wound healing, including burn wound, can be divided into three phases; inflammation,

proliferation, and remodeling [4]. The healing process of burn wound involves one of the key components in the wound healing phase, which is the formation of collagen. Collagen is the most found protein in human tissues, including in skin. Collagen also helps the hemostatic process, interacts with thrombocytes and fibronectin, and accelerates the cellular components and growth factor [5].

Burn wound treatment needs to be carried out as immediately as possible to prevent mild as well as severe complications, such as hypovolemic shock and sepsis. As from the cost factor, burn wound treatment is relatively expensive [6].

People commonly use herbal medication to heal various diseases because the cost is relatively low and it is easily accessible. Binahong or Madeira vine (*Anredera cordifolia* (Ten.) Steenis) is a herbal plant that is most frequently used to cure various kinds of diseases in a number of Asian countries, such as Vietnam, Taiwan, China, and Korea [7]. Several parts of this plant, particularly the leaves, are often used as herbal medicine [8]. Some people in Indonesia proved that the plant can treat diabetes mellitus, tuberculosis, rheumatic, uric acid, asthma, typhoid, hypertension, hemorrhoids, use as diuretic, postpartum recovery, wound healing and post-circumcision operating,

Copyright: Yuniarti and Lukiswanto, Open Access. This article is distributed under the terms of the Creative Commons Attribution 4.0 International License (<http://creativecommons.org/licenses/by/4.0/>), which permits unrestricted use, distribution, and reproduction in any medium, provided you give appropriate credit to the original author(s) and the source, provide a link to the Creative Commons license, and indicate if changes were made. The Creative Commons Public Domain Dedication waiver (<http://creativecommons.org/publicdomain/zero/1.0/>) applies to the data made available in this article, unless otherwise stated.

gastritis, colitis, and cancer [7]. Another activity of this plant is as hepatoprotector, antiobesity, increase breast milk, and lowering blood pressure [9].

Madeira vine (*A. cordifolia* (Ten.) Steenis) leaves have such benefits as anti-inflammation, antioxidant, antibacterial, and analgesics [7,8]. The leaves contain bioactive compounds such as flavonoid, saponin, and tannin. The flavonoid in the leaves of Binahong has an anti-inflammation effect, while saponin works as an antiseptic that can terminate or prevent the growth of microorganism in the wound to avoid an infection, increase the number of fibroblast cells, and stimulate the formation of collagen [10].

The aim of this research is to determine the effects of the leaf extracts of Madeira vine (*A. cordifolia* (Ten.) Steenis) toward the wound healing process in rats (*Rattus norvegicus*) that suffered from burns. The result will then be compared to that of treatment with sulfadiazine in a standard burn wound therapy.

## Materials and Methods

### Ethical approval

The entire research was conducted appropriately following the ethics in using experimental animals and has been approved by the Ethics Commission of the Faculty of Veterinary Medicine, Universitas Airlangga.

### The leaf extract preparation of madeira vine

The leaves of Madeira vine (*A. cordifolia* (Ten.) Steenis) that had been picked, washed, drained, and chopped, were then dried by exposing them to direct sunlight. The drying process was then continued using an oven, heated at 40°C to reach complete dried leaves.

The dried leaves were then mashed by soaking them in a 96% ethanol solution with a ratio of 1:10, in accordance with the Indonesian Pharmacopoeia for 5 days in a measuring cup, and the soak was then stirred occasionally. After 5 days, the first debris and filtrate were separated with a filter paper. The first debris was then soaked again with a 96% ethanol solution for another 2 days and stirred occasionally. The second debris and filtrate were then separated with filter paper.

The first and second filtrates were *R. norvegicus* and filtered again to make sure that there was no debris to acquire totally macerated leaves. The filtrates were then evaporated using a vacuum evaporator at a temperature of 60°C to acquire almost thick extracts and then continued with a water bath at 60°C to get thick extracts.

### The leaf extract ointment preparation of madeira vine

After a thick extract had been acquired, the step was continued with the making of an ointment with the ointment bases, adeps lanae, and vaselin album. The ointment was made in a mortar and stamper that had been sterilized before. Adeps lanae (15 g) was put first in the mortar, then stirred slowly with a stamper until

miscible. Vaseline album (85 g) was put in the mortar and stirred slowly at a constant speed until adeps lanae and vaselin albums were evenly mixed. Leaf extracts of the Madeira vine were added based on the following respective concentrations 2.5%, 5%, and 10% to each group, and then stirred to get a homogenous ointment [11].

### Burn wound making on rats

The rats were anesthetized with the combination of ketamine and diazepam (100 mg/kg body weight [BW]: 5 mg/kg BW). The rats' backs were shaved in the size of 3 cm × 3 cm and smeared with betadine. After the anesthesia, the next process was the burn wound making. An iron plate with the size of 2.5 cm × 2.5 cm was soaked in 100°C boiling water for 5 min. The burns were made on the back of the rats near the vertebrae thoracalis by patching the plate on the rats back for 30 s [12].

### Burn treatment on the rats

A total of 20 male, white rats were put randomly in five groups, each receiving five repeated treatments. The types of treatment are:

- G0: Rats with skin burns, treated with silver sulfadiazine
- G1: Rats with skin burns, treated with extract ointment 2.5%
- G2: Rats with skin burns, treated with extract ointment 5%
- G3: Rats with skin burns, treated with extract ointment 10%.

The treatment was carried out topically by smearing the leaf extract ointment of Madeira vine and silver sulfadiazine using clean cotton buds. The treatment was conducted 3 times daily with an interval of 8 h between treatments for 14 days [12].

### The histopathological slides preparation

The 3 cm × 3 cm excision on the white rats was conducted at the end of the experiment and was continued with the making of the histopathological slides. The histological parameters (polymorphonuclear [PMN] infiltration, collagen deposition, fibrosis, and angiogenesis) on the wound biopsy specimens were determined. The specimens were colored with Masson's trichrome. The histological criteria are as follows: Collagen deposition score – Normal bundle: Score=2, unorganized/edema: Score=1, amorphous: Score=0; number of PMN: 0-10: Score=2, 11-40: Score=1, >40: Score=0; degree of angiogenesis, namely, mild, medium, and severe, and degree of fibrosis, by measuring the collagen bundles thickness in three degrees, namely, mild, medium, and severe [13].

## Results

The result variable of this research is the collagen deposition and PMN score, degree of angiogenesis and fibrosis (Table-1). The collagen deposition score and PMN score (2.0±0.00 and 2.0±0.00) on G2 are highest

and accompanied with mild angiogenesis and medium fibrosis. On the G1 and G3, the collagen deposition and PMN score ( $1.4 \pm 0.55$  and  $1.6 \pm 0.55$ ;  $1.6 \pm 0.55$  and  $1.6 \pm 0.55$ ) not as good as G2 with moderate angiogenesis and mild fibrosis. The same conditions are seen in G0, but with lowest collagen deposition and PMN score ( $1.0 \pm 0.00$  and  $1.4 \pm 0.55$ ) (Figures-1-4).

The result of this research showed that through observation and analysis of the wound healing indicators, comprise collagen deposition, PMN infiltration, angiogenesis, and fibrosis, G2 showed a significant difference from G0, G1, and G3 ( $p < 0.05$ ), and G0 was significantly different from G1 and G3 ( $p < 0.05$ ) (Table-2). The use leaf extract ointment of Madeira vine showed a better result in the burn healing process than the use of silver sulfadiazine.

The burn healing process is similar with the wound healing process in general, which is through the phases of inflammation, proliferation, and remodeling. This normal healing process can be obstructed in each of those phases, depending on the factors that influence the process. Various studies have proven that infection is the main cause for healing failure and can even cause mortality in burn patients [14]. Therefore, a lot of research has been conducted to prevent infection and to accelerate the healing process, one of which is through the use of topical antibiotics which has been proven effective in preventing death [15].

Silver Sulfadiazine ointment is the golden standard in the treatment of burn patients. Some of the reasons are because this ointment is easily applied, easy to find, does not hurt when being applied, has low toxicity, and has antibacterial effects [12]. Silver sulfadiazine has a positive effect in the proliferation of fibroblasts which produce collagen and fibronectin. This cream is able to stimulate cells such as macrophage to produce growth factor and cytokines during the



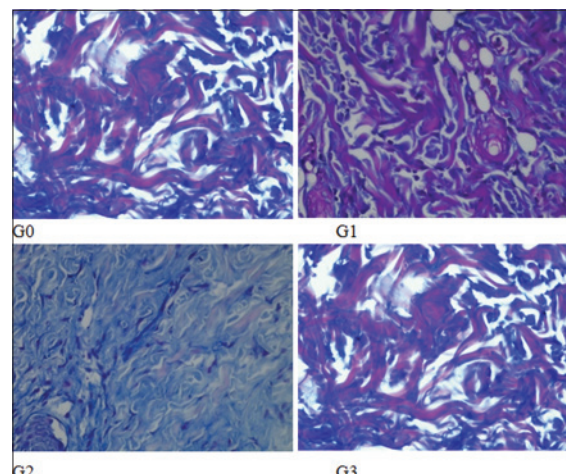

**Figure-1:** Collagen deposition on each group. Collagen deposition on G2 has the highest score compared to other groups.

**Table-1:** Result of collagen deposition, PMN score, angiogenesis, and fibrosis.

Group	Cycles	Collagen deposition score	PMN score	Degree of angiogenesis	Degree of fibrosis
G0	1	1	1	Medium	Mild
	2	1	1	Medium	Mild
	3	1	1	Medium	Mild
	4	1	2	Medium	Mild
	5	1	2	Medium	Mild
G1	1	1	2	Medium	Mild
	2	2	1	Medium	Mild
	3	2	2	Medium	Mild
	4	1	1	Medium	Mild
	5	1	2	Medium	Mild
G2	1	2	2	Mild	Medium
	2	2	2	Mild	Medium
	3	2	2	Mild	Medium
	4	2	2	Mild	Medium
	5	2	2	Mild	Medium
G3	1	2	1	Medium	Mild
	2	2	1	Medium	Mild
	3	2	2	Medium	Mild
	4	1	2	Medium	Mild
	5	1	2	Medium	Mild

PMN=Polymorphonuclear

**Table-2:** Comparison of healing processes in each treatment.

Treatment	Collagen deposition score	PMN score	Degree of angiogenesis	Degree fibrosis
G0	$1.0^a \pm 0.00$	$1.4^c \pm 0.55$	Medium	Mild
G1	$1.4^b \pm 0.55$	$1.6^b \pm 0.55$	Medium	Mild
G2	$2.0^a \pm 0.00$	$2.0^a \pm 0.00$	Mild	Medium
G3	$1.6^b \pm 0.55$	$1.6^b \pm 0.55$	Medium	Mild

Values are expressed as the mean of five individuals in each group  $\pm$  SD. Means with different superscripts letters are significant at  $p < 0.05$ . SD=Standard deviation, PMN=Polymorphonuclear

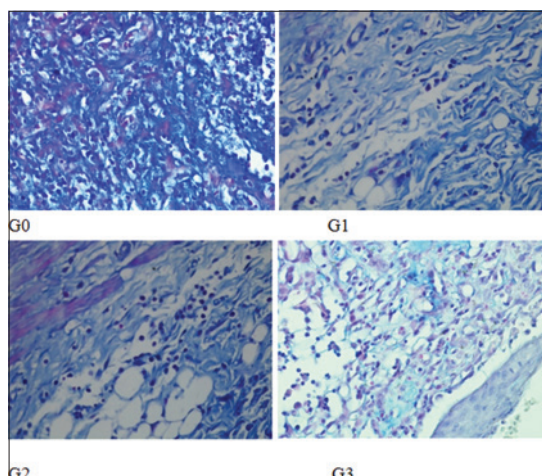

**Figure-2:** Polymorphonuclear (PMN) cell infiltration on each group. PMN infiltration on G2 has the highest score compared to other groups.



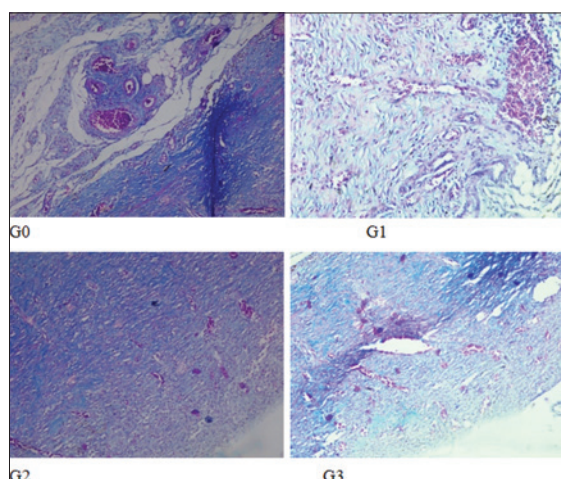

**Figure-3:** Degree of angiogenesis on each group. Degree of angiogenesis on G2 lighter (mild) than other groups (medium).



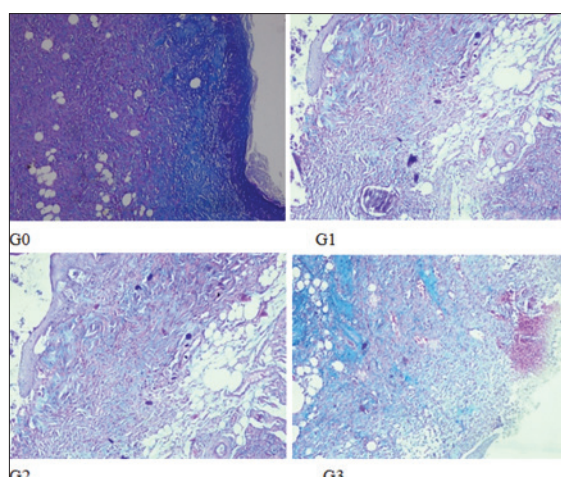

**Figure-4:** Degree of fibrosis on each group. Degree of fibrosis on G2 was at the medium level; while on the other groups were mild.

wound healing process [16]. Nonetheless, silver sulfadiazine also has side effects, such as neutropenia, erythema multiforme, crystalluria, methemoglobinemia,

and wound healing process delay [17]. These are the reasons why the wound healing process in G0 was not as good as those in other treatment groups.

In G1 (2.5% extract) and G3 (10% extract), the results showed that the healing profiles were not as good as those in G2. Humidity was one of the conditions affected the wound healing process. Humidity has a permeability character with oxygen and water vapor, but it is occlusive against bacteria and water, so the healing process is not affected [18]. Oxygen is a vital nutrition for cell metabolism and is extremely required in wound healing process [19].

The giving of the 2.5% leaf extract in G1 caused higher humidity level on the wound surface compared to the humidity levels on G2 (5% extract) and G3 (10% extract). This relatively high humidity level caused a high level of oxygen in the wound tissue. This condition can stimulate the deposition of collagen since the proliferation process of fibroblasts was increase [20].

In G3 (10% extract), the humidity level was lower than those in G1 (2.5% extract) and G2 (5% extract). The low humidity would cause decrease of oxygen pressure on the wound tissue, affecting the functions of neutrophils, macrophages, and fibroblasts, and obstruct the collagen synthesis process [19,21]. This is why at a 10% concentration, the wound healing process did not happen quite well [22].

It was found that the process of wound healing in G2 (5% extract) is better than the other groups. This result showed that the leaf extract of Madeira vine with a 5% concentration is an optimum dose that can fasten the wound healing process. This is connected to the secondary metabolites of Madeira vine that function as medicine. These metabolites are flavonoid, saponin, tannin, and ascorbic acid [23].

Flavonoid has the ability to be an antioxidant that can reduce free radicals. The antioxidant will bond with free radicals that damage cell membranes, making the cells unable to function perfectly. With this bond, damages in the cell membranes can be reduced and the proliferation phase in wound healing can occur expectedly well [24].

Flavonoid can also function as a destroyer of microbes, especially the Gram-negative bacteria. Flavonoid has a mechanism as an anti-bacterium by forming complex compounds with dissolved and extracellular proteins that can damage bacteria's cell wall, which is followed by the release of intracellular compounds [24].

Saponin can increase the proliferation of monocytes which eventually will increase the number of macrophages that secrete the growth factor which is crucial for the wound healing process. Saponin can also fasten the migration process of keratinocytes which have an important role in the process of reepithelialization [25].

Tannin in the Madeira vine leaves functions as an astringent that can cause skin pores to shrink and stop



exudates and mild bleeding, causing wound to close and preventing bleeding on the wound [26]. Tannin and saponin have a role in the migration and proliferation of fibroblasts in wound, making wound contract faster [25,26]. Ascorbic acid is important in activating prolyl hydroxylase that supports the hydroxylation stage in collagen deposition [27].

Improvement in the wound healing process was suspected to be because 5% Madeira vine or Binahong, has an antioxidant, anti-inflammation, and antibacterial activities. This is shown by the acceleration in the wound healing process, marked with the low number of PMN, high quality of collagen, and mild angiogenesis, and medium fibrosis. This condition is even better compared to the treatment group which received silver sulfadiazine as the standard therapy for burn patients.

### Conclusion

The burn treatment using 5% leaf extracts ointment of Madeira vine (*A. cordifolia* (Ten.) Steenis) was proven to accelerate the healing process of burn wound in the skins of white rats (*R. norvegicus*).

### Authors' Contributions

WMY and BSL carried out the main research works, performed the statistical analysis and analyzed the main data in the experiments and approved the final manuscript.

### Acknowledgments

The authors are very thankful to Faculty of Veterinary Medicine, Universitas Airlangga, Surabaya, for providing all the type of facilities to conduct this research. This study has not received any funding.

### Competing Interests

The authors declare that they have no competing interest.

### References

- Bhatia, N., Arunpreet, S., Rohit, S., Amandeep, S., Varinder, S., Gurjeet, S., Jaideep, B., Ravi, D. and Balwinder, S. (2014) Evaluation of burn wound healing potential of aqueous extract of *Morus alba* based cream in rats. *J. Phytopharmacol.*, 3(6): 378-383.
- Berrak, B.C. and Yegen, C. (2004) Systemic responses to burn injury. *Turk. J. Med. Sci.*, 34: 215-226.
- Ahmad, M., Adnan, Y., Muhammad, M., Nisar, A., Syed-Asad, M. and Mahmud, A. (2015) Epidemiology of burns in patients presenting to a tertiary care hospital. *J. Med. Sci.*, 23(1): 30-33.
- Orsted, H.L., Keast, D., Forest-Lalande, D. and Mégie, M.F. (2010) Basic principles of wound healing. *Wound Care Can.*, 9(2): 4-9.
- Holchstein, A.O. (2014) Collagen: Its role in wound healing. *Wound Manage.*, 4(1): 104-109.
- Rowan, M.P., Cancio, L.C., Elster, E.A., Burmeister, D.M., Rose, L.F., Natesan, S., Chan, R.K., Christy, R.J. and Chung, K.K. (2015) Burn wound healing and treatment: Review and advancements. *Crit. Care*, 19: 243-254.
- Astuti, S.M., Mimi, S.A.M., Retno, A.B.M. and Awalludin, R. (2011) Determination of saponin compound from *Anredera cordifolia* (Ten) steenis plant (Binahong) to potential treatment for several diseases. *J. Agric. Sci.*, 3(4): 224-232.
- Lestari, D., Sukandar, Y. and Fidrianny, I. (2015) *Anredera cordifolia* leaves extract as anti-hyperlipidemia and endothelial fat content reducer in male Wistar rat. *Int. J. Pharm. Clin. Res.*, 7(6): 435-439.
- Garmana, A.N., Sukandar, E.Y. and Fidrianny, I. (2016) Preliminary study of blood pressure lowering effect of *Anredera cordifolia* (Ten) steenis on Wistar rats. *Int. J. Pharm. Pharm. Res.*, 8(2): 300-304.
- Sasidharan, S., Nilawaty, R., Xavier, R., Latha, L.Y. and Amala, R. (2010) Wound healing potential of *Elaeis guineensis* Jacq leaves in an infected albino rat model. *Molecules*, 15: 3186-3199.
- Asadi, S.Y., Parsaei, P., Karimi, M., Ezzati, D., Zamiri, A., Mohammadzadeh, M. and Rafieian-kopaei, M. (2013) Effect of green tea (*Camellia sinensis*) extract on healing process of surgical wounds in rat. *Int. J. Surg.*, 11: 332-337.
- Akbari, H., Fatemi, M.J., Iranpour, M., Khodarahmi, A., Baghaee, M., Pedram, M.S., Saleh, S. and Araghi, S. (2015) The healing effect of nettle extract on second degree burn wounds. *World J. Plast. Surg.*, 4(1): 23-28.
- Kulac, M., Aktas, A., Tulubas, A., Uygur, R., Kanter, M., Erboga, M., Ceber, M., Topcu, B. and Ozen, O.A. (2012) The effects of topical treatment with curcumin on burn wound healing in rats. *J. Mol. Histol.*, 44: 83-90.
- Velnar, T., Bailey, T. and Smrkolj, V. (2009) The wound healing process: An overview of the cellular and molecular mechanisms. *J. Int. Med. Res.*, 37: 1528-1542.
- Laurie, C., D'Avignon, M.D., Jeffrey, R.S., Kevin, K.C. and Leopoldo, C. (2008) Prevention and management of infections associated with burns in the ombat casualty. *J. Trauma*, 64(3): 277-286.
- do Nascimento, E.G., Sampaio, B.T.M., Medeiros, A.C. and de Azevedo, E.P. (2009) Evaluation of chitosan gel with 1% silver sulfadiazine as an alternative for burn wound treatment in rats. *Acta Cir. Bras.*, 24(6): 460-465.
- Nasiri, E., Hosseini-mehr, S.J., Azadbakht, M., Akbari, J., Enayati-Fard, R. and Azizi, S. (2015) Effect of *Malva sylvestris* cream on burn injury and wounds in rat. *Aust. J. Pharm.*, 5(4): 341-354.
- Martins, S.S., Torres, O.J.M., dos Santos, O.J., Limeira, J.F.A., Filho, E.N.S., da Costa-Melo, S.P., Santos, R.H.P. and Silva, V.B. (2015) Analysis of the healing process of the wounds occurring in rats using laser therapy in association with hydrocolloid. *Acta Cir. Bras.*, 30(10): 681-685.
- Sen, C.K., Khanna, K., Gordillo, G., Bagchi, D., Bagchi, M. and Roy, S. (2002) Oxygen, oxidants, and antioxidants in wound healing an emerging paradigm. *Ann. N. Y. Acad. Sci.*, 957: 239-249.
- Kurahashi, T. and Fujii, J. (2015) Review: Roles of antioxidative enzymes in wound healing. *J. Dev. Biol.*, 3: 57-70.
- Koh, T.J. and DiPietro, L.A. (2013) Inflammation and wound healing: The role of the macrophage. *Exp. Rev. Mol. Med.*, 13(3): 1-14.
- Nijveldt, R.J., Van, N.E., Van, H.E., Boelens, P.G., Van, N.K. and Van, L. (2001) Flavonoids: A review of probable mechanisms of action and potential application. *Am. J. Clin. Nutr.*, 77(4): 418-425.
- Nayak, B.S., Vinutha, B., Geetha, B. and Sudha, B. (2005) Experimental evaluation of *Pentas lanceolata* flowers for wound healing activity in rats. *Fitoterapia*, 76(7-8): 671-675.
- Barku, V.Y.A., Boye, A. and Ayaba, S. (2013) Phytochemical screening and assessment of wound healing activity of the leaves of *Anogeissus leiocarpus*. *Eur. J. Exp. Bio.*, 3(4): 18-25.
- Kimura, Y., Sumiyoshi, M., Kawahira, K. and Sakanaka, M.

- (2006) Effects of ginseng saponins isolated from red ginseng roots on burn wound healing in mice. *Br. J. Pharmacol.*, 148: 860-870.
26. Ashok, P.K. and Upadhyaya, K. (2012) Tannins are astringent. *J. Pharmacogn. Phytochem.*, 1(3): 45-50.
27. Lima, C.C., Pereira, A.P.C., Silva, J.R.F., Oliveira, L.S., Resck, M.C.C., Grechi, C.O., Bernardes, M.T.C.P., Olimpio, F.M.P., Santos, A.M.M., Incerpi, E.K. and Garcia, J.A.D. (2009) Ascorbic acid for the healing of skin wounds in rats. *Braz. J. Biol.*, 69(4): 1195-1201.

\*\*\*\*\*