

15.Modified Transpetrosal- Transtentorial Approach for Resection of Large and Giant Petroclival Meningioma Technical Nuance and Surgical

by Irwan Barlian Immadoel Haq

Submission date: 06-Jul-2022 01:22PM (UTC+0800)

Submission ID: 1867192131

File name: d_Giant_Petroclival_Meningioma_Technical_Nuance_and_Surgical.pdf (970.43K)

Word count: 5664

Character count: 31024

Modified Transpetrosal–Transtentorial Approach for Resection of Large and Giant Petroclival Meningioma: Technical Nuance and Surgical Experiences

Irwan Barlian Immadoel Haq^{Q1,2} Joni Wahyuhadi^{1,2} Akhmad Suryonuraffi^{1,2}
 Muhammad Reza Arifianto^{1,2} Rahadian Indarto Susilo^{1,2} Alhusain Nagm³ Takeo Goto⁴ Kenji Ohata⁴

Q1



¹ Department of Neurosurgery, dr. Soetomo Academic General Hospital, Surabaya, Indonesia

² Faculty of Medicine, Universitas Airlangga, Surabaya, Indonesia

³ Department of Neurosurgery, Al-Azhar University/Faculty of Medicine Nasr City, Cairo, Egypt

⁴ Department of Neurosurgery, Osaka City University Graduate School of Medicine, Osaka, Japan

Address for correspondence Irwan Barlian Immadoel Haq, MD, Department of Neurosurgery, Faculty Medicine of Universitas Airlangga, Dr. Soetomo General Hospital/Jl. Mayjen Prof. Dr. Moestopo No.6-8, Airlangga, Cubeng, Surabaya, East Java, 60286, Indonesia (e-mail: immadoelhaq@gmail.com).

J Neurol Surg A Cent Eur Neurosurg 2021;00:1–11.

Abstract

Background Meningiomas arising from the petroclival area remain a challenge for neurosurgeons. Various approaches have been proposed to achieve maximum resection with minimal morbidity and mortality. Also, some articles correlated preservation of adjacent veins with less neurologic deficits.

Objective To describe the experiences in using a new technique to achieve maximal resection of petroclival meningiomas and preserving the superior petrosal veins (SPVs) and the superior petrosal sinus (SPS).

Methods A retrospective analysis of 26 patients harboring a true petroclival meningioma with a diameter ≥ 25 mm and undergoing surgery with the modified transpetrosal–transtentorial approach (MTTA) was performed.

Results Fifty-four percent of 22 patients complained of severe headache at presentation. There^{Q2} was also complaint of cranial nerve (CN) deficit, with CN VII deficit being the most common (present in 42% of patients). The average tumor size (measured as maximum diameter) was 45.2 mm, and most of the tumors compressed the brainstem. Total resection was achieved in 12 patients (46.2%), whereas the others were excised subtotally (54.8%). Most of the patients had WHO grade I (96.1%) meningioma; only one had a grade II (3.8%) meningioma. In addition, clinical improvement and persistence of symptoms were observed in 17 (65.4%) and 8 (30.7%) patients, respectively, and postoperative permanent CN injury was observed in 3 (11.5%) patients.

Conclusion Using the MTTA, maximal resection with preservation of the CNs and neurovascular SPV-SPS complex can be achieved. Therefore, further studies and improvements of the technique are required to increase the total resection rate without neglecting the complications that may develop postoperatively.

Keywords

- ▶ Petroclival meningioma
- ▶ superior petrosal vein
- ▶ superior petrosal sinus
- ▶ modified transpetrosal–transtentorial approach

received
 September 23, 2020
 accepted after revision
 December 29, 2020

⁶
 © 2021. Thieme. All rights reserved.
 Georg Thieme Verlag KG,
 Rüdigerstraße 14,
 70469 Stuttgart, Germany

DOI <https://doi.org/10.1055/s-0041-1731753>.
 ISSN 2193-6315.

Introduction

Petroclival meningioma (PCM) accounts for only 2% of all meningiomas. PCMs are in close vicinity to the internal carotid and basilar artery, perforating arteries, brainstem, and cranial nerves (CNs). This vicinity makes PCM surgery one of the most challenging surgery of skull base lesions.^{1–4} Al-Mefty et al defined true PCMs as those originating from upper two-thirds of the clivus with CN V as the most lateral border of the tumor.¹ Therefore, to achieve total resection while preserving vital structures, a wide corridor for visualization, dissection, and resection is pivotal in the choice of the surgical approach.⁵ Hakuba et al first described the combined transpetrosal approach in 1988, and over the years, several approaches to the petroclival area has been described.^{6,7}

In the transpetrosal approach, one of the most crucial factors is the preservation of the superior petrosal vein (SPV) and superior petrosal sinus (SPS).⁸ Several authors recommended that surgeons feel free to sacrifice the SPV to better visualize the lesion and optimize safe decompression. These studies reported no difference in the rate of vascular complications or postoperative auditory function whether the SPV is sacrificed or preserved.^{9–12} However, literature review and experiences from large series suggested that obliterating the SPV may be associated with complications. A recent systematic review showed that although the incidence of complications due to SPV obliteration are low, the sequelae might be worse than the natural history of the treated pathology.¹³ Therefore, it was suggested to preserve SPV to optimize outcome.

This current study describes step-by-step the modified transpetrosal–transtentorial approach (MTTA), a modification of the combined transpetrosal approach, with SPV and SPS preservation. In addition, the experience in true PCM management using MTTA was retrospectively analyzed.

Material and Methods



A^{Q3} retrospective analysis of 26 patients whose tumors met the definition of true PCM with diameter ≥ 25 mm and underwent surgery using the MTTA was performed. Patient demo-

graphic data, symptoms, and radiologic findings were reviewed. Magnetic resonance imaging (MRI) evaluation includes inferior tumor extension, presence of hydrocephalus, and basilar artery and cavernous sinus involvement. The brainstem compression was also evaluated and categorized into three grades, namely, grade 1: $<25\%$ compression; grade 2: $\geq 25\%$ but $<50\%$ compression; and grade 3: $\geq 50\%$ compression. Based on tumor size, patients were categorized into two groups: (1) large tumor: 25 to 44 mm and (2) giant tumor: >45 mm.¹⁴ Angiography was performed to evaluate the venous anatomy and the feeding arteries, extent of resection was evaluated using postoperative MRI. Neurologic outcome was assessed postoperatively and at 6 months of follow-up.

Operative Technique

Patient Positioning and Skin Incision

The patient was placed in the “park bench” position. The temporal region was kept in horizontal plane, and the head was elevated $\sim 35^\circ$, resulting in a kyphotic curve in the upper thoracic and cervical spine. Intraoperative neuromonitoring (IOM) was prepared afterward. Skin incision started at the upper margin of the zygomatic arch, ~ 2 to 3 cm anterior to external auditory meatus, and ran upward until 1 cm below the superior temporal line, backward around the ear lobe, and then downward 2 to 3 cm behind the posterior margin of the mastoid process to the mastoid tip. Subsequently, the skin flap was turned inferolaterally and elevated off the temporalis muscle, pericranium, and suboccipital muscles. In addition, the temporalis muscle was elevated and retracted anteriorly and the suboccipital muscles caudally.

Craniotomy and Cosmetic Mastoidotomy

An occipitotemporal craniotomy involving the retrosigmoid and temporal regions was performed. Furthermore, the outer table of the mastoid process was split (cosmetic mastoidotomy; **Fig. 1**). The inner table was separated from the outer table using a high-speed drill until the posterior half of the sigmoid sinus was exposed. The mastoid air cells and antrum were drilled until the lateral semicircular canal

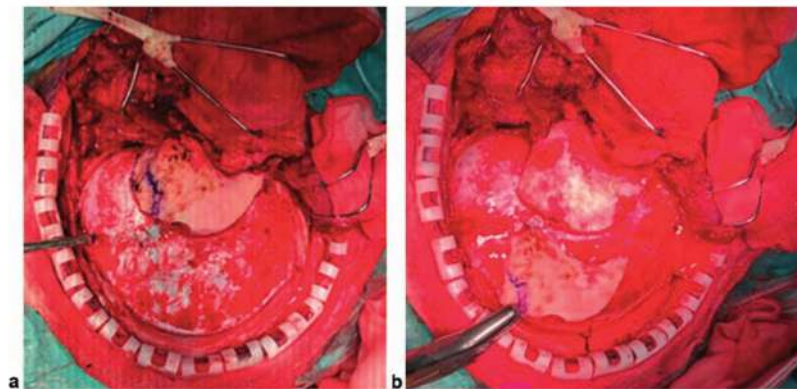

Fig. 1 (a) Dura and transverse sinus exposure after temporo-occipital bone flap. (b) Removal of the outer table of the mastoid process (cosmetic mastoidotomy).

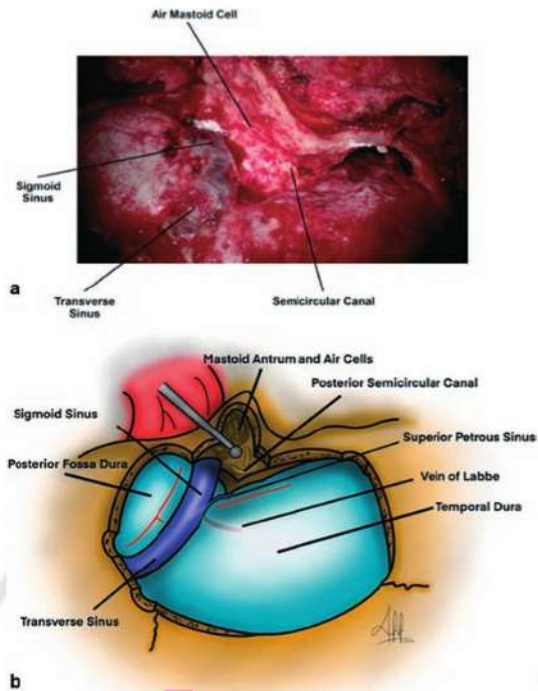

Fig. 2 (a) Exposure of the sigmoid sinus and the semicircular canal after the mastoid drilling. (b) schematic illustration of the final dural exposure. The dural incision is performed on the red line (retrosigmoid and temporal incision).

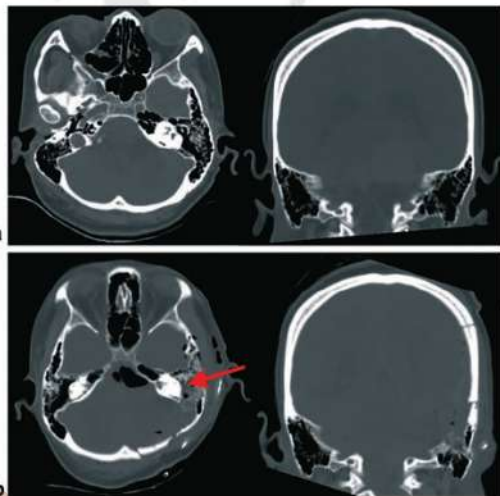

Fig. 3 Comparison between preoperative (a) and postoperative (b) computed tomography scan showed the extent of the mastoid drilling. Note that the semicircular canal was preserved (red arrow).

became exposed (→Figs. 2 and 3). Subsequently, the middle meningeal artery was coagulated and transected at the foramen spinosum. The partial petrosectomy and supratentorial bone removal allow the surgeon to better visualize tumor parts extending to the supratentorial compartment.

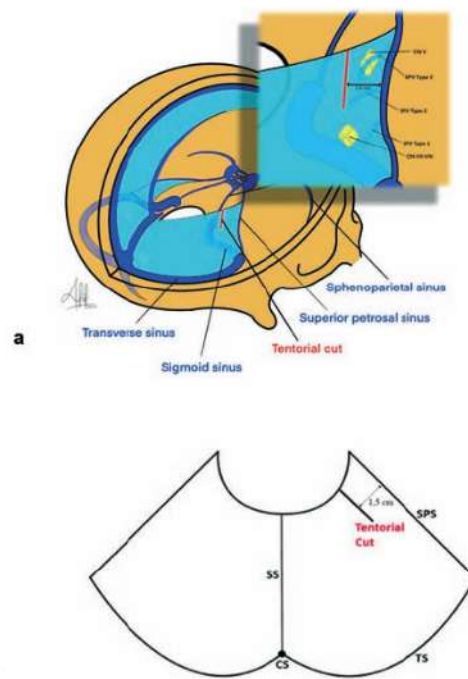

Fig. 4 (a) Schematic figure of the tentorium and location of the tentorial cut (CS^{ca}, cavernous sinus; SPS, superior petrosal sinus; SS, sigmoid sinus; TS, transverse sinus). (b) Microscopic subtemporal view of the tentorial cutting. Identification of the trochlear nerve is mandatory before the tentorial cutting.

Dural Incision

Subtemporal and retrosigmoid durotomies were performed, and the subtemporal dura was opened in a linear shape along the inferior temporal lobe. Anteriorly, the incision was performed as far as needed. The posterior margin of the dural opening was the vein of Labbé without cutting the SPS. Also, the posterior fossa dura was opened, leaving 5 mm of dural fringe both along the posterior margin of the sigmoid sinus and along the inferior margin of the transverse sinus (→Fig. 2b).

Cisternostomy

The cerebellomedullary cistern was carefully opened and cerebrospinal fluid (CSF) was drained to achieve brain relaxation.

Table 1 Patient characteristics

Patient	Sex, age (yr)	Preoperative neurologic deficit	Widest diameter	Middle fossa extension	Cavernous involvement	Inferior extension	BA involvement	Brainstem compression	Resection	Postoperative neurologic deficit	Postoperative complications
1	F, 43	Unilateral CN III	4.9 cm	+	+	IAM	Displaced	3	Subtotal	Persist	-
2	F, 43	Headache, hemiparesis	4.8 cm	+	-	-	Nondisplaced	1	Subtotal	Persist	-
3	F, 46	Unilateral CN III, IV, VI	5 cm	+	+	IAM	Displaced	3	Subtotal	Persist	Temporary CN VII, VIII deficit
4	F, 37	Unilateral CN III	4.8 cm	+	+	IAM	Encased	2	Subtotal	Persist	Temporary CN VIII deficit
5	F, 45	Unilateral CN IV, V1, V2	5.1 cm	+	+	IAM	Displaced	3	Subtotal	Persist	-
6	F, 38	Headache	5.3 cm	+	-	IAM, JF	Displaced	3	Subtotal	Relieved	Permanent CN IV deficit
7	F, 47	Headache, hemiparesis	4.5 cm	+	-	IAM	Displaced	2	Total	Relieved	-
8	F, 65	Unilateral CN VII	3.5 cm	+	-	-	Displaced	1	Total	Worsen	Permanent CN VII deficit
9	M, 46	Unilateral CN VII	5.2 cm	+	-	IAM, JF	Displaced	3	Total	Relieved	-
10	F, 55	Unilateral CN V1, V2, V3	3 cm	+	-	-	Non displaced	1	Total	Relieved	CSF leakage
11	F, 42	Headache, hemiparesis	4.8 cm	+	-	IAM	Displaced	3	Total	Relieved	-
12	F, 46	Unilateral CN III, IV, VI	5.2 cm	+	+	IAM	Displaced	3	Subtotal	Persist	Temporary CN VIII deficit
13	F, 58	Headache, hemiparesis	5 cm	+	-	IAM	Displaced	3	Total	Relieved	-
14	F, 45	Headache	3.2 cm	+	-	IAM	Encased	2	Total	Relieved	-
15	M, 35	Headache, unilateral CN V1, V2, VII	4.6 cm	+	-	IAM	Displaced	2	Total	Relieved	-
16	F, 39	Headache, unilateral CN VII, VIII	3.7 cm	+	-	IAM	Displaced	2	Total	Relieved	-
17	F, 52	Headache, Unilateral CN VIII	4.9 cm	+	-	IAM, JF	Displaced	3	Subtotal	Persist	-
18	F, 36	Unilateral CN VII, tetraparesis	4.5 cm	+	+	IAM, JF	Displaced	3	Subtotal	Relieved	Temporary CN VIII deficit

Table 1 (Continued)

Patient	Sex, age (yr)	Preoperative neurologic deficit	Widest diameter	Middle fossa extension	Cavernous involvement	Inferior extension	BA involvement	Brainstem compression	Resection	Postoperative neurologic deficit	Postoperative complications
19	F, 39	Headache, hemiparesis	5.4 cm	+	+	IAM	Displaced	2	Subtotal	Persist	Temporary CN VII deficit
20	M, 54	Headache	4.2 cm	+	-	IAM	Displaced	3	Total	Relieved	-
21	M, 39	Headache	3.1 cm	+	-	-	Non displaced	1	Total	Relieved	Temporary CN VII, VIII deficit
22	F, 57	Headache	5.2 cm	+	+	IAM	Encased	1	Subtotal	Deceased	Infarct PCA (deceased)
23	F, 43	Unilateral CN IX, X, XI, XII, tetraparesis	5.6 cm	+	+	IAM, JF	Displaced	3	Subtotal	Relieved	Temporary CN IV, VIII deficit
24	F, 48	Hemiparesis	4.1 cm	+	-	IAM	Displaced	3	Total	Relieved	-
25	F, 29	Headache, hemiparesis	4 cm	+	-	IAM, JF	Encased	3	Subtotal	Relieved	Permanent CN VI deficit
26	F, 63	Headache	4.1 cm	+	-	IAM, JF	Displaced	2	Subtotal	Relieved	-

Abbreviations: BA, basilar artery; CN, cranial nerve; IAM, internal auditory meatus; JF, jugular foramen.

Tentorial Incision

The cerebellar tentorium was incised via the temporal dural opening, parallel and 1.5 cm away from the SPS, with extension to the hiatus. This proposed 1.5-cm distance from the SPS is a safe distance and avoids entering venous lacunas. Identification and preservation of CN IV before cutting the tentorium is mandatory (► Fig. 4). With tentorial incision and retraction of the temporal lobe, the supratentorial portion of the tumor can be debulked, and early brainstem decompression can be obtained.

Tumor Detachment and Resection

Detachment of the tumor from its matrix was performed to minimize blood loss during tumor resection. The petroclival region was widely exposed from the retrosigmoid dural opening. Identification of the CN VII/VIII complex is needed before tumor debulking. Furthermore, the tumor was debulked in piece-meal fashion starting in the tumor center portion. Then, dissection of the arachnoid plane of the tumor and separation from the surrounding normal structures was performed. CNs V and VI and SPV were found lateral to the tumor. All adjacent CNs and SPV were preserved by a meticulous blunt and sharp dissection.

Result

Clinical Characteristics

Twenty-six cases of PCM were reviewed. The mean patient age was 45.6 years (range: 27–65 years), and the female-to-male ratio was 4.5:1 (22 females and 4 males). Fifty-four percent of 22 patients complained of severe headache on presentation. There was also complaint of CN deficit, with CN VII deficit being the most common (present in 42% of patients), followed by deficits of CNs III and V (present in 15.4%).

Radiographic and Pathologic Characteristics

The average tumor size (measured as maximum diameter) was 45.2 mm. Furthermore, inferior tumor extension was noted in 22 cases (15 cases reaching the internal auditory meatus [IAM] only and 7 cases reaching the jugular foramen). The basilar artery was displaced by tumor in 19 patients (73%) and circumferentially encased by tumor in 4 patients (15.4%). Most of the tumors compressed the brainstem: grade I: 5 patients (19.2%); grade II: 7 patients (26.9%); and grade 3: 14 patients (53.8%). Histopathology report showed 25 (96.1%) patients had WHO grade I meningioma and 1 patient (3.8%) had grade II meningioma.

Tumor Resection and SPV preservation

Total resection was achieved in 12 patients (46.2%). In the remaining patients, the tumor was resected subtotally (54.8%). Among these were nine patients with tumor extension into the cavernous sinus (34.7%). Other reasons for subtotal removal were tumor attachment to brainstem, nerves or vessels and IOM warning. The SPV was preserved in all patients, as judged by the senior neurosurgeon, who operated on all cases.

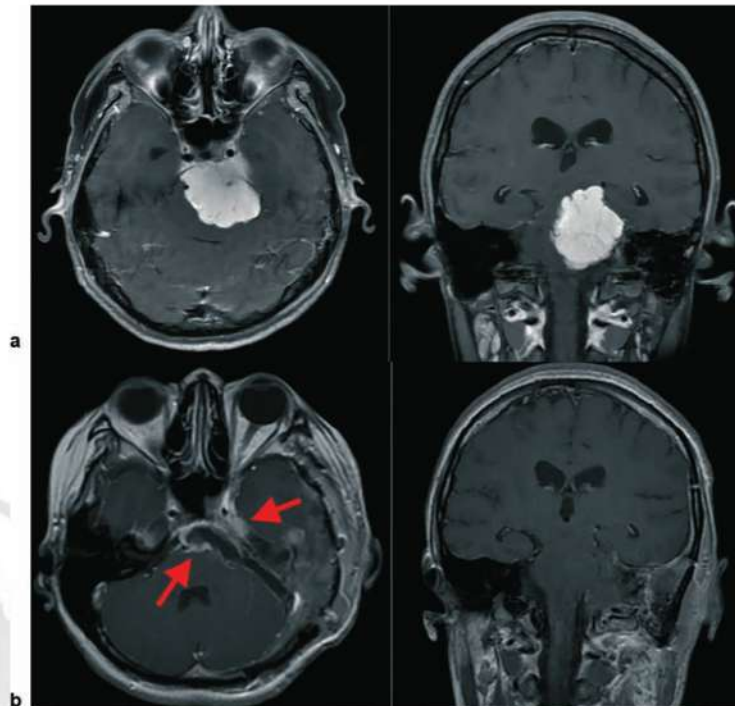

Fig. 5 (a) Preoperative magnetic resonance imaging (MRI). Within the left petroclival region, there is a homogenous contrast-enhanced extra-axial mass with dural tail. A supratentorial extension of the mass was found in this case. The mass extends to the inferior clivus inferiorly and causes grade 3 brainstem compression. (b) Postoperative MRI showed residual tumor in the cavernous sinus and at the brainstem surface (red arrows).

Outcomes

Postoperative clinical improvement and persistency of the symptoms were observed in 16 (61.5%) and 8 (30.7%) patients, respectively. There was one postoperative death (perioperative mortality rate of 3.8%), which occurred during postoperative intensive care due to posterior cerebral artery (PCA) infarction. A CSF leak (otorrhea) occurred in one patient (3.8%) and was treated by a lumbar drain. The otorrhea stopped 3 days. Permanent postoperative CN deficit was observed in three patients (11.5%), with deficits of CNs IV, VI, and VII. Transient postoperative CN deficits were observed in seven patients (26.92%), affecting the CNs IV, VII, and VIII. All findings are summarized in **Table 1**.

25

Illustrative Case

Case 1 (Patient 25)

A 29-year-old woman presented with a paroxysmal headache a month before admission. The patient also complained of a slight weakness of the right extremity. Preoperative MRI revealed a left PCM (**Fig. 5**). As seen on angiography, the tumor was supplied by the left meningohypophyseal trunk, and ascending pharyngeal artery. Angiography further depicted the location of the SPV and the SPS (**Fig. 6**). Embolization of the ascending pharyngeal artery was performed before surgery. Postoperative MRI showed the subtotal removal of the tumor. Subsequently, clinical condition of the patient significantly improved.

56

13

Case 2 (Patient 18)

A 43-year-old woman presented with weakness of all the extremities for 1 year before admission. The patient also complained of headache and right facial weakness. Preoperative MRI showed a PCM extending to the thalamic region (**Fig. 7**). Furthermore, the mass significantly compressed the brainstem and displaced the basilar artery to the contralateral side. The patient underwent embolization of the ascending pharyngeal artery before tumor resection. During the surgery, no clear interface between the tumor and the brainstem was seen. Surgery was stopped due to an IOM warning. Postoperative MRI showed the subtotally resected tumor. The patient's weakness and headache subsided 2 months after surgery. Hearing loss was observed postoperatively, which relieved after 4 months.

Discussion

Options for surgical approaches for PCM range from orbitozygomatic to posterior fossa, with or without petrosectomy depending on the tumor size, extension to the middle and posterior fossae, and CN deficits. The anterior transpetrosal approach (subtemporal) is best suited for PCM located medially to the IAM with minimal extension to the posterior fossa.¹⁵ The retrosigmoid approach offers a wider operative field around the clivus and brainstem,¹⁶ whereas the posterior transtentorial approach is appropriate for lesions in the upper and middle clivus.^{7,17–19} In this study, PCM was

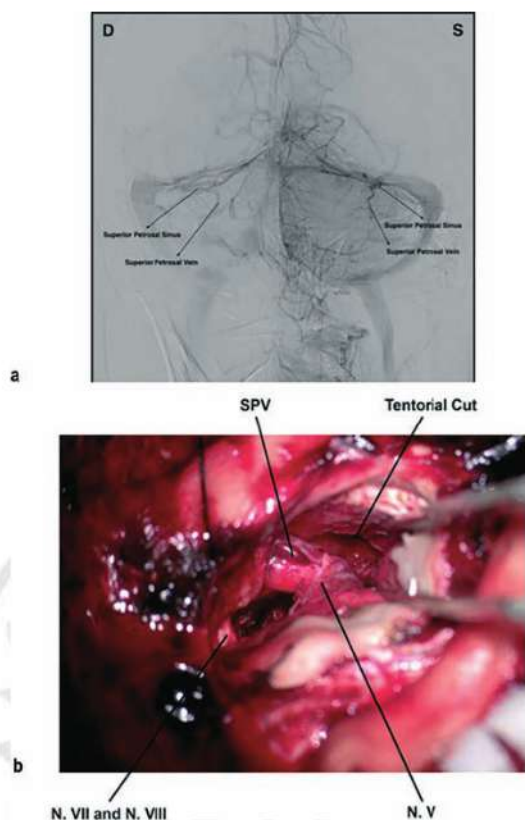

Fig. 6 ^{OS} (a) Anteroposterior view of the preoperative angiography showed the superior petrosal vein (SPV) and superior petrosal sinus (SPS). (b) Microscopic retrosigmoid view after tumor resection. Note that the SPV was preserved and drained to the SPS on the lateral side of the trigeminal nerve.

managed from a different approach allowing to preserve the SPV and SPS complex.

The technique was originally performed by Kenji Ohata, and reported by Kunihiro et al in 2014. They considered the technique as a modification of Hakuba's approaches by limiting the petrous drilling and proposed it for retrochiasmatic craniopharyngioma removal.²⁰ Furthermore, they emphasized that this approach offers wider exposure of retrochiasmatic lesions and unique posterior-to-anterior and inferior-to-superior visualization of the inferior and posterior surfaces of the chiasm, the floor of the third ventricle, and the tuber cinereum area. This technique was developed based on an attempt to preserve the facial and cochlear nerve functions. Disadvantages are the occasional occurrence of transient CN III palsy and increased risk of CSF leakage due to wide opening. Haq et al, used Ohata technique in removing PCM and proposed an additional modification of the subtemporal dural incision for preserving the SPV. Tentorial incision was made by opening the presigmoid dura (Trautmann's triangle) along the sigmoid sinus toward the edge of the SPS with taking the SPV position into

account.⁸ This allows the surgeon to have a better corridor for reaching the superior extension of a PCM.

In the MTTA, another modification, namely the temporal and retrosigmoid dural incision, was used for preserving the SPS. Preoperative MR venography (MRV) or angiography are helpful for planning of the approach. The MTTA has several advantages including better visualization, minimal brain retraction, easy tumor detachment, early brainstem decompression, adequate supratentorial exposure with preservation of the SPV-SPS complex, and, possibly, shorter surgery duration. Without drilling the petrous apex, there will be no risk of CSF leakage and injury to the inner ear. On the other hand, the dural and tentorial incision have a higher risk of injuring the vein of Labbé and the trochlear nerve. This approach will leave the tumor extension in the Meckel's cave and the cavernous sinus. The advantages and limitations of published approaches and their modification are described below (→ Table 2).

One of the main problems affecting the extent of resection and complication rate is tumor adherence to the brainstem, the vessels, and the CNs. These structures have to be meticulously dissected to prevent further damage and intraoperative rupture of vessels. Tumor adherence could be seen as destruction of the arachnoidal plane on T1-weighted magnetic resonance images.²¹ Brainstem compression and edema formation contribute to surgery difficulty. Resection of tumor adhering to the brainstem is not advisable as it may harm the perforating branches from the vertebralbasilar artery to the brainstem. Anatomical knowledge supported by IOM is essential during the surgery in this area. PCMs may affect CNs V, VII, VIII, IX, X, and XI posteriorly, CN VI medially, and the brainstem medially and posteriorly, and extend to the cavernous sinus, IAM, and jugular foramen. Sometimes, PCMs may also displace CN V laterally and superiorly, CN VI laterally and posteriorly, CNs VII/VIII, IX/X/XI posteriorly, CN XII posterior and inferiorly, and the brainstem posteriorly.^{1,22} We were unable to expose the Meckel cave due to preservation of the petrous apex. The other limitation is that tumor extending into the cavernous sinus cannot be exposed and resected as shown in → Fig. 8.

Despite being an important anatomical landmark, the SPV limits the range of cerebellar retraction and visualization of the superior corridor.²³ Narayan et al summarized the reported cases and studies of complications following SPV sacrifice showing a complication rate of 0.3 to 31% resulting in an overall morbidity of up to 7%.¹³ Cheng reported that complications following SPV obliteration were underreported, but could be significant.²⁴ Another interesting study was conducted by Zhao et al who performed brainstem monitoring after an occlusion test during microvascular decompression for trigeminal neuralgia. Of the five patients who had pathologic brainstem monitoring results, three developed significant complications after sacrificing the SPV.²⁵

The SPS is one of the dural venous sinuses that drain the cavernous sinus. To prevent subsequent postoperative complications, avoidance of SPS sacrifice is needed. Furthermore, it is important to avoid temporal lobe mobilization (by separating it from the underlying dura or tentorium).^{8,26–29} The MTTA can spare the SPS-SPV complex by cutting the dura

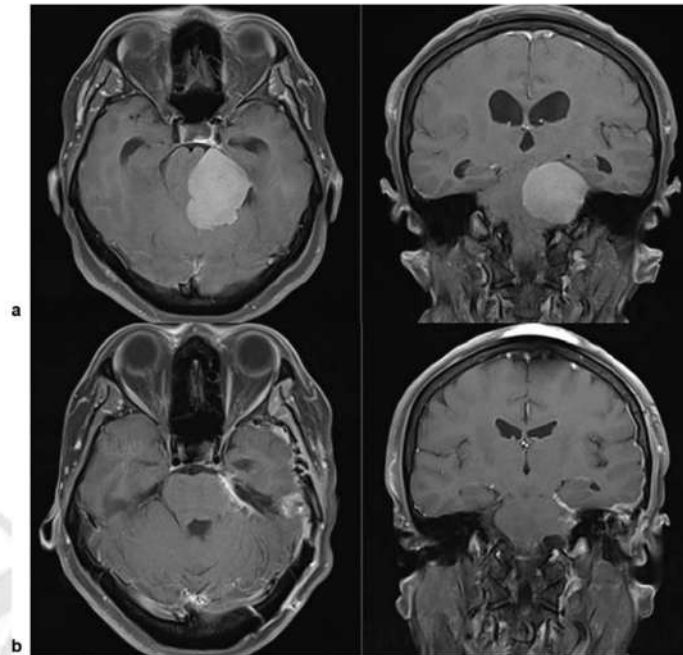

Fig. 7 Preoperative magnetic resonance imaging (MRI) showed homogenous contrast-enhanced mass at the left petroclival region. Two-month postoperative MRI: Tumor infiltration of brainstem arachnoid made total resection without high risk of brainstem infarction impossible.

Table 2 Summary of previously published surgical approaches for petroclival meningioma

Study ^{Q6}	Approach	No. of patients	Percentage of total resection	Advantage	Disadvantage
Kunihiro et al ²⁰	Minimum anterior and posterior combined transpetrosal approach	16	93.8 (15)	<ul style="list-style-type: none"> Wide posterior-to-anterior and inferior-to-superior exposure of the surfaces of the chiasm, the floor of third ventricle, and the tuber cinereum area 	<ul style="list-style-type: none"> Time-consuming and difficult procedure Cranial nerve (CN) damage (transient oculomotor nerve palsy)
Haq et al ⁸	Petrosal approach with SPV preservation (dural incision technique)	45	NA	<ul style="list-style-type: none"> Possibly lower risk of postoperative venous complications such as venous infarction or hemorrhage 	<ul style="list-style-type: none"> Preservation of the SPV is not always possible during the petrosal approach Tumors involving the petrous apex may encase the SPV
Zhao et al ³¹	Retrosigmoid transtentorial approach	64	71.9% (46)	<ul style="list-style-type: none"> Less traumatic, simpler approach, less time consuming Avoidance of traction injury of the vein of Labbé More exposure without more traction of cerebellum and venous sinus Earlier exposure and handling of brain-tumor boundary and tumor matrix without necessarily extensive resection of the petrous bone, drilling of the suprameatal bone, and exposing the internal structures of petrosal bone 	<ul style="list-style-type: none"> For the petroclivospheoidal type of PCMs^{Q7}, the rate of GTR was only 52.2% (12 cases in 23 patients), the rate of new postoperative CN deficits was up to 47.8%, higher rate of progress and death during follow-up This route appears to have limitations for the lesions reaching the middle cranial fossa through Meckel's cave and/or extending above the tentorium through the tentorium cerebelli hiatus or infiltrating the tentorium itself The resection of tumor was mainly achieved through neurovascular windows, increasing, the risk of iatrogenic injury of neurovascular structures

Table 2 (Continued)

Study ^{Q6}	Approach	No. of patients	Percentage of total resection	Advantage	Disadvantage
Spiesberger et al ³²	Combined anterior transpetrosal and subtemporal/transcavernous approach	2 cadaveric specimen	NA	<ul style="list-style-type: none"> Provides a wide anterolateral exposure of the brainstem, cerebral peduncles, and adjacent neurovascular structures from the level of the internal auditory canal caudally to the level of the anterior clinoid process cranially, useful for large tumor lesions 	<ul style="list-style-type: none"> Temporal lobe retraction that carries the risk of brain contusion Risk of CN deficits (especially CNs III and IV) Risk of a vein of Labbé infarction

Abbreviations: GTR, gross total resection; PCMs, petroclival meningiomas; RTTA, retrosigmoid-transtentorial approach; SPV, superior petrosal vein.

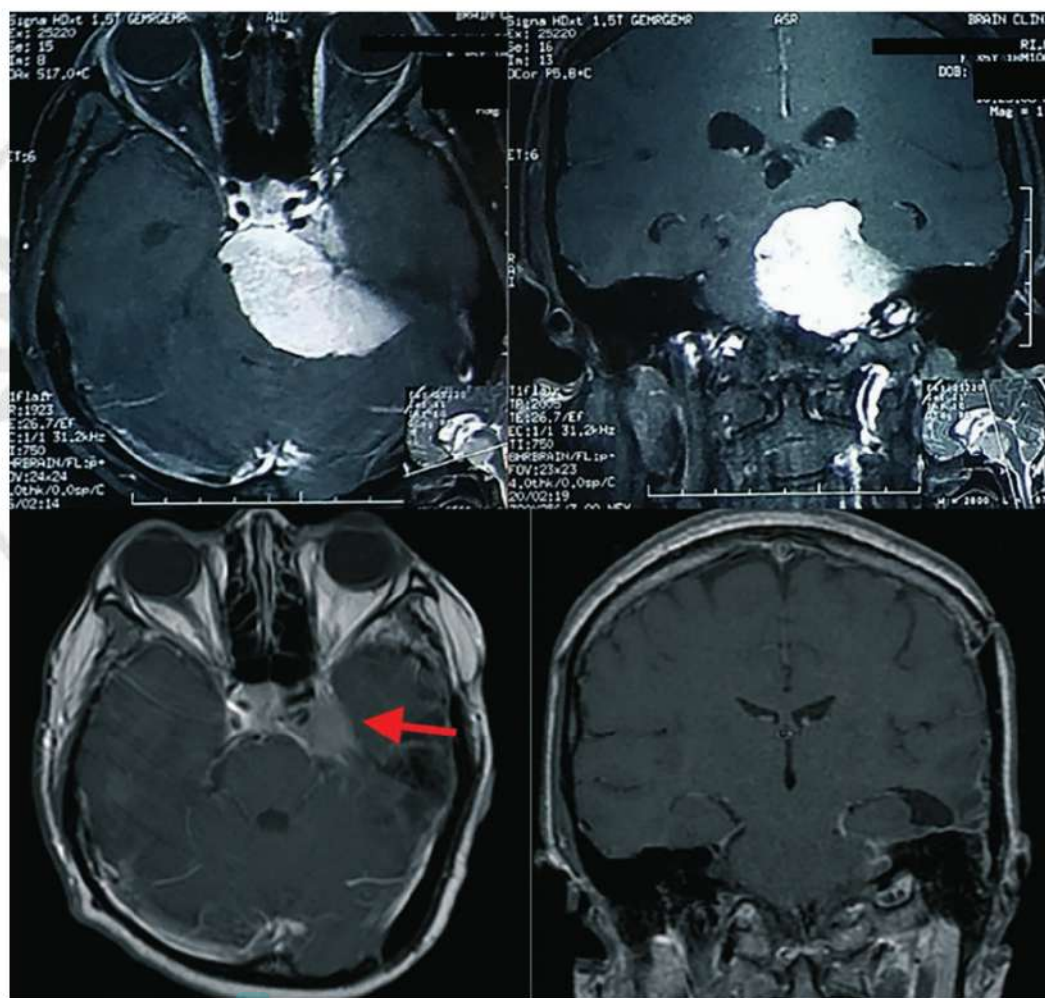

Fig. 8^{Q8} Pre- and postoperative magnetic resonance imaging (MRI) showing tumor extension into the cavernous sinus. Removal of the cavernous part of the tumor is limited if using the modified transpetrosal–transtentorial approach. (red arrow)

in distance to that vein complex. Postsurgical MRI in some patients showed patent SPV-SPS complex, but they are difficult to visualize, probably due to obliteration after prolonged compression. We believe that MTTA not only

increases the chance of complete removal but also lessens the risk of morbidity, including CN deficits. By considering all preoperative factors, better surgical results with less postoperative deficits can be achieved.³⁰

Conclusion



PCMs⁵⁵ remain a challenge for skull base surgeons. Total resection with preservation of CNs and important neurovascular structure is mandatory to minimize the recurrence rate, morbidity, and mortality while achieving better functional outcome. MTTA offers adequate visualization to help achieve maximal resection in PCMs. Preservation of the SPS-SPV complex should be attempted whenever possible to minimize the rate of complications.

54

Statement of Ethics

Consent was obtained directly from the patients.

Funding

None.

Conflict of Interest

None declared.

Acknowledgments

The completion of this paper could not have been possible without the support and assistance of seniors of the Faculty of Medicine, Universitas Airlangga, and many others whose names cannot be mentioned one by one.



References⁵¹⁰

- Almefty R, Dunn IF, Pravdenkova S, Abolfotoh M, Al-Mefty O. True petroclival meningiomas: results of surgical management. *J Neurosurg* 2014;120(01):40–51
- Diluna ML, Bulsara KR. Surgery for petroclival meningiomas: a comprehensive review of outcomes in the skull base surgery era. *Skull Base* 2010;20(05):337–342
- Muelleman TJ, Peterson J, Chowdhury NI, Gorup J, Camarata P, Lin J. Individualized surgical approach planning for petroclival tumors using a 3D printer. *J Neurol Surg B Skull Base* 2016;77(03):243–248
- Nanda A, Javalkar V, Banerjee AD. Petroclival meningiomas: study on outcomes, complications and recurrence rates. *J Neurosurg* 2011;114(05):1268–1277
- Bambakidis NC, Gonzalez LF, Amin-Hanjani S, et al. Combined skull base approaches to the posterior fossa. Technical note. *Neurosurg Focus* 2005;19(02):E8
- Hakuba A. The transpetrosal-transtentorial approach and its application in the therapy of retrochiasmatic craniopharyngiomas. In: Samii M, ed. *Surgery in and around the Brain Stem and the Third Ventricle*. Berlin: Springer; 1986:396–402
- Xu F, Karamelas I, Megerian CA, Selman WR, Bambakidis NC. Petroclival meningiomas: an update on surgical approaches, decision making, and treatment results. *Neurosurg Focus* 2013;35(06):E11
- Haq IBI, Susilo RI, Goto T, Ohata K. Dural incision in the petrosal approach with preservation of the superior petrosal vein. *J Neurosurg* 2016;124(04):1074–1078
- Gharabaghi A, Koerbel A, Löwenheim H, Kaminsky J, Samii M, Tatagiba M. The impact of petrosal vein preservation on postoperative auditory function in surgery of petrous apex meningiomas. *Neurosurgery* 2006;59(01, Suppl 1):ONS68–ONS74, discussion ONS68–ONS74
- Pathmanaban ON, O'Brien F, Al-Tamimi YZ, Hammerbeck-Ward CL, Rutherford SA, King AT. Safety of superior petrosal vein sacrifice during microvascular decompression of the trigeminal nerve. *World Neurosurg* 2017;103:84–87
- Strauss C, Neu M, Bischoff B, Romstöck J. Clinical and neurophysiological observations after superior petrosal vein obstruction during surgery of the cerebellopontine angle: case report. *Neurosurgery* 2001;48(05):1157–1159, discussion 1159–1161
- Xia Y, Kim TY, Mashouf LA, et al. Absence of ischemic injury after sacrificing the superior petrosal vein during microvascular decompression. *Oper Neurosurg (Hagerstown)* 2020;18(03):316–320
- Narayan V, Savardekar AR, Patra DP, et al. Safety profile of superior petrosal vein (the vein of Dandy) sacrifice in neurosurgical procedures: a systematic review. *Neurosurg Focus* 2018;45(01):E3
- Natarajan SK, Sekhar LN, Schessel D, Morita A. Petroclival meningiomas: multimodality treatment and outcomes at long-term follow-up. *Neurosurgery* 2007;60(06):965–979, discussion 979–981
- Erkmen K, Pravdenkova S, Al-Mefty O. Surgical management of petroclival meningiomas: factors determining the choice of approach. *Neurosurg Focus* 2005;19(02):E7
- Chang SW, Wu A, Gore P, et al. Quantitative comparison of Kawase's approach versus the retrosigmoid approach: implications for tumors involving both middle and posterior fossae. *Neurosurgery* 2009;64(03):ons44–ons51, discussion ons51–ons52
- Siwanuwatn R, Deshmukh P, Figueiredo EG, Crawford NR, Spetzler RF, Preul MC. Quantitative analysis of the working area and angle of attack for the retrosigmoid, combined petrosal, and transcochlear approaches to the petroclival region. *J Neurosurg* 2006;104(01):137–142
- Morrison AW, King TT. Experiences with a translabyrinthine-transtentorial approach to the cerebellopontine angle. Technical note. *J Neurosurg* 1973;38(03):382–390
- Tummala RP, Coscarella E, Morcos JJ. Transpetrosal approaches to the posterior fossa. *Neurosurg Focus* 2005;19(02):E6
- Kunihiro N, Goto T, Ishibashi K, Ohata K. Surgical outcomes of the minimum anterior and posterior combined transpetrosal approach for resection of retrochiasmatic craniopharyngiomas with complicated conditions. *J Neurosurg* 2014;120(01):1–11
- Nicosia L, Pietro SD, Catapano M, et al. Petroclival meningiomas: radiological features essential for surgeons. *Ecancermedicalscience* 2019;13:907
- Beer-Furlan A, Vellutini EA, Gomes MQT, et al. Approach selection and surgical planning in posterior cranial fossa meningiomas: how I do it. *J Neurol Surg B Skull Base* 2019;80(04):380–391
- Sakata K, Al-Mefty O, Yamamoto I, Diaz Day J. Venous consideration in petrosal approach: microsurgical anatomy of the temporal bridging vein. *Neurosurgery* 2000;47(01):153–160, discussion 160–161
- Cheng L. Complications after obliteration of the superior petrosal vein: are they rare or just underreported? *J Clin Neurosci* 2016;31:1–3
- Zhao X, Hao S, Wang M, Han C, Xing D, Wang C. Management of veins during microvascular decompression for idiopathic trigeminal neuralgia. *Br J Neurosurg* 2018;32(05):484–488
- Rhoton AL Jr. The posterior fossa veins. *Neurosurgery* 2000;47(03):S69–S92
- Rhoton AL Jr. The temporal bone and transtemporal approaches. *Neurosurgery* 2000;47(03):S211–S265
- Hafez A, Nader R, Al-Mefty O. Preservation of the superior petrosal sinus during the petrosal approach. *J Neurosurg* 2011;114(05):1294–1298
- Matsushima K, Ribas ESC, Kiyosue H, Komune N, Miki K, Rhoton AL. Absence of the superior petrosal veins and sinus: surgical considerations. *Surg Neurol Int* 2015;6:34
- Ehresman JS, Garzon-Muvdi T, Rogers D, et al. Risk of developing postoperative deficits based on tumor location after surgical resection of an intracranial meningioma. *J Neurol Surg B Skull Base* 2019;80(01):59–66
- Zhao Z, Yuan X, Yuan J, et al. Retrosigmoid-transtentorial approach for petroclival meningiomas: operative technique and clinical outcome. *Chinese Neurosurg J* 2016;2(01):1–11
- Spiessberger A, Baumann F, Stauffer A, et al. Extended exposure of the petroclival junction: the combined anterior transpetrosal and subtemporal/transcavernous approach. *Surg Neurol Int* 2018;9(01):259

Author Query Form (JNLSA/202915st)

Special Instructions: Author please write responses to queries directly on proofs and then return back.

Q1: AU: Please confirm that given names (red), middle names (black) and surnames (green) have been identified correctly. Author names in bibliographic citations and online will appear as: Haq IBI, Wahyuhadi J, Suryonurafif A, Arifianto MR, Susilo RI, Nagm A, Goto T, Ohata K. Modified Transpetrosal-Transtentorial Approach for Resection of Large and Giant Petroclival Meningioma: Technical Nuance and Surgical Experiences. Please confirm if this is correct.

Q2: AU: Please confirm whether the edit in the sentence "There was also complaint..." retains the intended meaning.

Q3: AU: Please confirm whether the edit in the sentence "A retrospective analysis of 26 cases was..." retains the intended meaning.

Q4: AU: Please confirm the abbreviations and provide the full form of "N.IV" used in the image.

Q5: AU: Please check whether "N." could be changed to "CN" (cranial nerve) in the images of the figure.

Q6: AU: Please confirm the edit in the first two columns in Table 2.

Q7: AU: "PMCs" has been changed to "PCMs" (petroclival meningiomas). Please confirm.

Q8: AU: Please provide the significance of the arrow in the image.

Q9: AU: Please confirm whether the edit in the sentence "PCMs remain a challenge..." retains the intended meaning.

Q10: AU: A duplicate of Ref. 8 has been deleted and references have been renumbered accordingly. Please check for accuracy.



THIEME

15.Modified Transpetrosal-Transtentorial Approach for Resection of Large and Giant Petroclival Meningioma Technical Nuance and Surgical

ORIGINALITY REPORT

18%

SIMILARITY INDEX

8%

INTERNET SOURCES

16%

PUBLICATIONS

0%

STUDENT PAPERS

PRIMARY SOURCES

1	asianjns.org Internet Source	1%
2	"12 Posterior Clinoid", Georg Thieme Verlag KG, 2019 Publication	1%
3	Eddie Tung Wee Tan. "The transpetrosal-ridge approach - a modification of the combined transpetrosal approach.", World Neurosurgery: X, 2019 Publication	1%
4	Meningiomas, 2009. Publication	1%
5	Surgery in and around the Brain Stem and the Third Ventricle, 1986. Publication	1%
6	www.thieme-connect.de Internet Source	1%
7	Acta Neurochirurgica Supplementum, 1991. Publication	1%

1 %

8

thieme-connect.de

Internet Source

1 %

9

napier-surface.worktribe.com

Internet Source

1 %

10

Ahmad Hafez, Remi Nader, Ossama Al-Mefty.
"Preservation of the superior petrosal sinus
during the petrosal approach", Journal of
Neurosurgery, 2011

Publication

<1 %

11

push-zb.helmholtz-muenchen.de

Internet Source

<1 %

12

www.neuromadoacustico.com.br

Internet Source

<1 %

13

Christine Lodberg Hvas, Anne-Mette Hvas.
"Hemostasis and Fibrinolysis following
Aneurysmal Subarachnoid Hemorrhage: A
Systematic Review on Additional Knowledge
from Dynamic Assays and Potential
Treatment Targets", Seminars in Thrombosis
and Hemostasis, 2021

Publication

<1 %

14

Oyama, Kenichi, Ph.D., Daniel M. Prevedello,
Leo F. S. Ditzel Filho, Jun Muto, Ph.D.,
Ramazan Gun, Edward E. Kerr, Bradley A.

<1 %

Otto, and Ricardo L. Carrau. "Anatomic comparison of the endonasal and transpetrosal approaches for interpeduncular fossa access", Neurosurgical FOCUS, 2014.

Publication

15

André Beer-Furlan, Eduardo A.S. Vellutini, Leonardo Balsalobre, Aldo C. Stamm. "Endoscopic Endonasal Approach to Ventral Posterior Fossa Meningiomas", Neurosurgery Clinics of North America, 2015

Publication

16

Hakuba, A.. "Transpetrosal-transtentorial approach and its application in the therapy of retrochiasmatic craniopharyngiomas", Surgical Neurology, 198510

Publication

17

ebin.pub
Internet Source

<1 %

<1 %

<1 %

18

Alireza Gharabaghi, Andrei Koerbel, Löwenheim Hubert, Jan Kaminsky, Madjid Samii, Marcos Tatagiba. "The Impact of Petrosal Vein Preservation on Postoperative Auditory Function in Surgery of Petrous Apex Meningiomas", Operative Neurosurgery, 2006

Publication

19

Yuanxuan Xia, Timothy Y Kim, Leila A Mashouf, Kisha K Patel et al. "Absence of Ischemic Injury after Sacrificing the Superior

<1 %

<1 %

Petrosal Vein during Microvascular Decompression", Operative Neurosurgery, 2020

Publication

20

dokumen.pub
Internet Source

<1 %

21

"Skull Base Surgery of the Posterior Fossa", Springer Science and Business Media LLC, 2018

Publication

<1 %

22

Atsufumi Nagahama, Takeo Goto, Alhusain Nagm, Yuta Tanoue et al. "Spheno-Orbital Meningioma: Surgical Outcomes and Management of Recurrence", World Neurosurgery, 2019

Publication

<1 %

23

Laura Salgado-Lopez, Avital Perry, Christopher S. Graffeo, Lucas P. Carlstrom et al. "Anatomical Step-by-Step Dissection of Complex Skull Base Approaches for Trainees: Surgical Anatomy of the Middle Fossa Approaches and Anterior Petrosectomy, Surgical Principles, and Illustrative Cases", Journal of Neurological Surgery Part B: Skull Base, 2021

Publication

<1 %

24

Alex D. Sweeney, Matthew L. Carlson, Moneeb Ehtesham, Reid C. Thompson, David

<1 %

S. Haynes. "Surgical Approaches for Vestibular Schwannoma", Current Otorhinolaryngology Reports, 2014

Publication

25

Hiroki Morisako, Takeo Goto, Hiroki Ohata, Sachin Ranganatha Goudihalli, Keisuke Shirosaka, Kenji Ohata. "Safe maximal resection of primary cavernous sinus meningiomas via a minimal anterior and posterior combined transpetrosal approach", Neurosurgical Focus, 2018

Publication

<1 %

26

Jun Yang, Yan-Hong Liu, Shun-Chang Ma, Lin Wei, Rui-Sheng Lin, Jian-Fa Qi, Ye-Shuai Hu, Chun-Jiang Yu. "Subtemporal Transtentorial Petrosalapex Approach for Giant Petroclival Meningiomas: Analyzation and Evaluation of the Clinical Application", Journal of Neurological Surgery Part B: Skull Base, 2012

Publication

<1 %

27

Shibao, Shunsuke, Masahiro Toda, Maaya Orii, Hirokazu Fujiwara, and Kazunari Yoshida. "Various patterns of the middle cerebral vein and preservation of venous drainage during the anterior transpetrosal approach", Journal of Neurosurgery, 2015.

Publication

<1 %

28

c3052fb7-fb8d-478e-bc7f-
012f71802b25.filesusr.com

Internet Source

<1 %

29

vdoc.pub

Internet Source

<1 %

30

www.frontiersin.org

Internet Source

<1 %

31

www.vsijournal.org

Internet Source

<1 %

32

Cranial Craniofacial and Skull Base Surgery,
2010.

Publication

<1 %

33

Ken Matsushima, Toshio Matsushima,
Yoshihiro Kuga, Yuji Kodama, Kohei Inoue,
Hideyuki Ohnishi, Albert L. Rhoton.

"Classification of the Superior Petrosal Veins
and Sinus Based on Drainage Pattern",
Operative Neurosurgery, 2014

Publication

<1 %

34

Laligam N. Sekhar, Gordana Juric-Sekhar,
Harley Brito da Silva, James S. Pridgeon. "Skull
Base Meningiomas", Neurosurgery, 2015

Publication

<1 %

35

Masato Ito, Yoshinori Higuchi, Kentaro
Horiguchi, Shigeki Nakano et al. "An aberrant
venous channel mimicking the

<1 %

perilabyrinthine cells in the petrous bone of a patient with vestibular schwannoma: illustrative case", Journal of Neurosurgery: Case Lessons, 2021

Publication

36

Murilo S Meneses. "Surgical Approaches to the Petrous Apex: Distances and Relations with Cranial Morphology", Skull Base Surgery, 02/2004

Publication

37

Radek Frič, Per Kristian Eide. "The presigmoid approach for removal of tumours causing ventral compression of the brainstem. Surgical results and postoperative quality of life", British Journal of Neurosurgery, 2010

Publication

38

Robert F. Spetzler. "The combined supra- and infratentorial approach for lesions of the petrous and clival regions; experience with 46 cases", Journal of Neurosurgery, 04/1992

Publication

39

"Need for Gross Total Resection of Cranial Base Meningiomas", Georg Thieme Verlag KG, 2014

Publication

40

Albert L. Rhoton. "The Temporal Bone and Transtemporal Approaches", Neurosurgery, 09/2000

<1 %

<1 %

<1 %

<1 %

<1 %

41

Brandon D. Liebelt, Sean M. Barber, Viren R. Desai, Richard Harper et al. "Superior Petrosal Vein Sacrifice During Microvascular Decompression: Perioperative Complication Rates and Comparison with Venous Preservation", World Neurosurgery, 2017

Publication

<1 %

42

Cavernous Sinus, 2009.

Publication

<1 %

43

Eguchi, Kuniki, Adriana Tahara, Satoshi Yamaguchi, Toshinori Matsushige, Takafumi Mitsuhara, Alexandros Theodoros Panagopoulos, Paulo Henrique Pires Aguiar, and Kaoru Kurisu. "Feasibility and Limitations of the Retrosigmoid and Presigmoid Approaches Combined With the Anterior Petrosal Approach to Meningiomas in the Petroclival Area :", Neurosurgery Quarterly, 2013.

Publication

<1 %

44

In-Ho Jung, Jihwan Yoo, Hun Ho Park, Chang-Ki Hong. "Differences in surgical outcome between petroclival meningioma and anterior petrous meningioma", Acta Neurochirurgica, 2021

Publication

<1 %

45

Microsurgical Anatomy and Surgery of the Posterior Cranial Fossa, 2015.

Publication

<1 %

46

Ricardo Ramina, Marco Tatagiba. "Samii's Essentials in Neurosurgery", Springer Science and Business Media LLC, 2008

Publication

<1 %

47

Ricky H Wong, Kenneth De Los Reyes, Puya Alikhani, Sananthan Sivakanthan, Jamie van Gompel, Harry van Loveren, Siviero Agazzi. "The Subtemporal Approach to Retroinfundibular Craniopharyngiomas: A New Look at an Old Approach", Operative Neurosurgery, 2015

Publication

<1 %

48

Sâmia Yasin Wayhs, Guilherme Alves Lepski, Leonardo Frighetto, Gustavo Rassier Isolan. "Petroclival meningiomas: Remaining controversies in light of minimally invasive approaches", Clinical Neurology and Neurosurgery, 2017

Publication

<1 %

49

Vijayakumar Javalkar, Anirban Banerjee, Anil Nanda. "Posterior Cranial Fossa Meningiomas", Journal of Neurological Surgery Part B: Skull Base, 2012

Publication

<1 %

50

Yutaka Sawamura, Nicolas de Tribolet.
"Osteoplastic mastoidectomy followed by
single-flap temporo-suboccipital craniotomy:
combined supra- and infratentorial
approach", Journal of Clinical Neuroscience,
1998

Publication

<1 %

51

pdfs.semanticscholar.org

Internet Source

<1 %

52

thieme-connect.com

Internet Source

<1 %

53

Baocheng Gao, Yongfa Zhang, Jiang Tan,
Jinsong Ouyang, Bai Tai, Xianbao Cao, Tao Li,
Shuang Hu. "Surgical Treatment and Clinical
Outcomes of Petroclival Meningiomas: A
Single-Center Experience of 107 Patients",
Frontiers in Oncology, 2021

Publication

<1 %

54

Irwan Barlian Immadoel Haq, Takeo Goto,
Toshiyuki Kawashima, Kazuhiro Yamanaka,
Masahiko Osawa, Kenji Ohata, Hisae Mori.
"Malignant transformation of a vestibular
schwannoma to malignant peripheral nerve
sheath tumor 10 years after Gamma Knife
Surgery: Case report", Interdisciplinary
Neurosurgery, 2019

Publication

<1 %

55

"Principles of Neuro-Oncology", Springer
Science and Business Media LLC, 2021

Publication

<1 %

56

A. Spiessberger, F. Baumann, A. Stauffer, B.
Moriggl. "Extended Exposure of the
Petroclival Junction: The Combined Anterior
Transpetrosal and
Subtemporal/Transcavernous Approach",
Georg Thieme Verlag KG, 2018

Publication

<1 %

57

Waseem Masalha, Dieter Henrik Heiland,
Christine Steiert, Marie T. Krueger et al. "A
Retrospective Evaluation of the
Retrosigmoidal Approach for Petroclival
Meningioma Surgery and Prognostic Factors
Affecting Clinical Outcome", Frontiers in
Oncology, 2022

Publication

<1 %

Exclude quotes On

Exclude matches Off

Exclude bibliography On

15.Modified Transpetrosal-Transtentorial Approach for Resection of Large and Giant Petroclival Meningioma Technical Nuance and Surgical

GRADEMARK REPORT

FINAL GRADE

/100

GENERAL COMMENTS

Instructor

PAGE 1

PAGE 2

PAGE 3

PAGE 4

PAGE 5

PAGE 6

PAGE 7

PAGE 8

PAGE 9

PAGE 10

PAGE 11