

Management of impacted maxillary central incisor and abnormality of labial frenulum in children case report

by Tiarisna Hidayatun Nisa

Submission date: 25-Nov-2022 01:25PM (UTC+0800)

Submission ID: 1962941049

File name: r_and_abnormality_of_labial_frenulum_in_children_case_report.pdf (837.07K)

Word count: 2588

Character count: 14254

21

Case report



Management of impacted maxillary central incisor and abnormality of labial frenulum in children: case report

Tiarisna Hidayatun Nisa, Prawati Nuraini, Sindy Cornelia Nelwan, Seno Pradopo, Soegeng Wahlujo, Betadion, Udijanto Tedjosongko, Ilvana Adiwirastuti, Barnabas Bonardo

Corresponding author: Prawati Nuraini, Department Pediatric Dentistry, Dentistry Faculty, Universitas Airlangga, Surabaya, Indonesia. prawati-n@fkg.unair.ac.id

Received: 26 Apr 2022 - **Accepted:** 03 Jun 2022 - **Published:** 28 Jun 2022

Keywords: Impacted incisor, surgical exposure, frenectomy, case report

Copyright: Tiarisna Hidayatun Nisa et al. Pan African Medical Journal (ISSN: 1937-8688). This is an Open Access article distributed under the terms of the Creative Commons Attribution International 4.0 License (<https://creativecommons.org/licenses/by/4.0/>), which permits unrestricted use, distribution, and reproduction in any medium, provided the original work is properly cited.

Cite this article: Tiarisna Hidayatun Nisa et al. Management of impacted maxillary central incisor and abnormality of labial frenulum in children: case report. Pan African Medical Journal. 2022;42(158). 10.11604/pamj.2022.42.158.35122

Available online at: <https://www.panafrican-med-journal.com//content/article/42/158/full>

Management of impacted maxillary central incisor and abnormality of labial frenulum in children: case report

Tiarisna Hidayatun Nisa¹, Prawati Nuraini^{1,&}, Sindy Cornelia Nelwan¹, Seno Pradopo¹, Soegeng Wahlujo¹, Betadion¹, Udijanto Tedjosongko¹, Ilvana Adiwirastuti¹, Barnabas Bonardo¹

¹Department Pediatric Dentistry, Dentistry Faculty, Universitas Airlangga, Surabaya, Indonesia

&Corresponding author

Prawati Nuraini, Department Pediatric Dentistry, Dentistry Faculty, Universitas Airlangga, Surabaya, Indonesia

Abstract

Deposition of the maxillary permanent central incisor is a rare occurrence in dental practice. It is a difficult condition to treat due to its importance to facial esthetics. If complications are to be avoided, early detection of such teeth is important. The present case report of impacted maxillary central incisor encased within an abnormally thickened labial frenulum. A 9-year-old boy, came with his parents to the Pediatric Dentistry Specialist, Dental and Oral Hospital, Airlangga University (UNAIR) with a chief complaint that his left maxillary front teeth did not grow while his right front teeth had

grown perfectly. From the anamnesis, the patient had experienced a falling trauma when he was young, which caused the deciduous tooth to fall out. Good general health, no history of allergies, and no medical history of case management. This is a fixed orthodontic treatment with surgical exposure of impacted teeth and frenectomy of labial frenulum. After the crown of the impacted incisor was surgically exposed, eruption ball chain was bonded to traction the incisor. The left maxillary incisor fully erupted and normally to percussion, mobility, and sensitivity testing with good attached gingiva in the next 9 months. Management abnormality of labial frenulum in this case with frenectomy by using electrocautery for minimalized trauma in children. Fixed orthodontic therapy was continued to achieve proper alignment leading to good esthetic and functional rehabilitation. The treatment of an unerupted tooth will depend on its state, position, and presence of enough space in the dental arch to accommodate.

Introduction

Missing upper incisors can have a substantial impact on dental and facial aesthetics, and are regarded as the least pleasing occlusal feature in US studies [1]. Few studies have reported functional problems associated with missing anterior teeth, although some speech difficulties have been reported, particularly the "s" sound [2]. Because the absence of upper incisors is considered unattractive, it can affect self-esteem and overall social interaction, so it is important to identify and treat the problem early [1]. Usually, once two-thirds of the rooting is complete, the tooth will grow. Impacted teeth do not break through the dental arch in the expected time. Studies have shown that some teeth that do not erupt after the normal eruption time require surgical exposure and orthodontic rearrangement to their normal physiological position in the dental arch [2]. The present case report of impacted maxillary central incisor encased within an abnormally thickened labial frenulum.

Patient and observation

Patient information: a 9-year-old boy, came with his parents to the Pediatric Dentistry Specialist, Dental and Oral Hospital, UNAIR, with a chief complaint that his left maxillary front teeth did not grow while his right front teeth had grown perfectly. From the medical history, the patient had experienced a falling trauma when he was young, which caused the deciduous tooth to fall out. The report showed good general health, no history of allergies, and no medical history of case management.

Clinical findings: the clinical assessment indicated an orthognathic facial profile with acceptable facial balance in all dimensions. Except for the left upper central incisor, an intraoral examination indicated the existence of all permanent teeth. The Cephalometric analysis can be seen in Table 1.

Diagnostic assessment: to have a solid picture of the location and morphology of the unerupted right permanent central incisor in the maxilla, cephalometric and panoramic (orthopantomogram or OPG) radiographs were acquired. At the mucogingival junction, a tooth bulged in the labial sulcus. Figure 1 showed the orthognathic facial profile.

Diagnosis: it was located quite high up in the alveolar bone, with a thick layer of soft tissue covering the crown vertically. The crown of the erupted permanent left central incisor was 8 mm wide at its widest point. The maxillary space available for an unerupted right permanent central incisor was 8 mm.

Dental intervention: management of abnormality of labial frenulum in this case is using frenectomy with electrocautery for minimalized trauma in children. Frenectomy is a surgical treatment that can be done with a scalpel, electrosurgery, or laser [3,4]. In the electrocautery technique, the spot was anesthetized with articaine 4% with 1:100.000 epinephrine. The hemostat was used to raise the tissue, keep it firm, and introduce it into

the vestibule's depth. The electrosurgery unit ART-E1 (Bonart Co. Ltd, Taipei country, Taiwan) was utilized. The cutting electrode was programmed with 4 RF/2MHz, a power supply of 23010 percent 50/60 Hz, and a current of 0.9A 210 VA. The output power was fixed at 38 watts RMS + 5%. (Compared with 18 watts from a standard Valley Lab Electrocautery). The working frequency was reduced by 5% to 1.5 MHz. The electrode was used to make two incisions. While the electrocautery was being used, continuous saline irrigation was administered. The hemostat was next used to release the triangular tissue of the labial frenulum. The excision region was coated with alveolar gel before suturing. It was also sutured using 3.0 silk for three stitches. The patient was recalled after 1 week for suture removal and after 1 month for follow-up as seen in Figure 2.

It was decided to perform surgical exposure of the impacted tooth, followed by bonding a bracket to the tooth labial surface and bringing it down to its natural position. Mini-Roth brackets were bonded to the permanent right upper central and lateral incisors, while molar tapes were used for anchorage. After the crown of the affected incisor was exposed surgically, a bead-sprayed chain bracket was bonded on the exposed incisor, and high-grade 0.016 NiTi was used to align the right central incisor which can be seen in Figure 3.

Follow-up and outcome of interventions: the patient's clinical crown length was normal, and the gingival contour and width were adequate. The patients were satisfied with the cosmetic results as seen in the following Figure 4. The maxillary right incisors survived well, reacted well to tapping, mobility, and sensitivity tests, and had a modest connecting gingival width at the 9-month follow-up. After all treatment objectives have been met, including an optimal overjet and overbite with a well-interdigitated class I molar relationship, the patient data did not change noticeably. The central incisors' gingival contour is acceptable. Instead of the lateral incisor, the upper right canine was modified. To avoid traumatic occlusion

and provide adequate canine-protected occlusion, occlusal modification on the upper right first premolar was done. The maxillary and mandibular teeth were stabilized using Hawley retainers once the fixed device was removed. After wearing the retainers all day for 6 months, they were only worn at night for another 1.5 years.

Patient perspective: the patient feels satisfied with the treatment result.

Patient consent: the informed consent is provided by the Dental and Oral Hospital of Airlangga University and given to the patient. The patient agreed to the informed consent, including his picture posted.

Discussion

An abnormality in the eruption of anterior teeth can have an impact on face esthetics and generate psychological issues. As a therapy option, several strategies have been created. If the affected tooth is removed, alveolar bone loss is expected. Lin *et al.* [5] stated that the loss of the alveolar bone due to resorption is almost unavoidable, and it usually occurs in the first six months after extraction. Following the healing phase, the alveolar ridge becomes thinner and weak; with these disadvantages in mind, the aims of orthodontic treatment become assisting natural tooth eruption and maintaining natural look. As a result, surgical exposure and orthodontic treatment options for such impacted teeth are accepted. Several studies have found that an impacted tooth may be realigned in the dental arch. However, some circumstances may have an effect on whether an impacted tooth can be successfully aligned: (1) the impacted tooth's position and orientation, (2) the degree of root completeness, (3) the degree of dilacerations, and (4) the presence of space for the affected tooth [2, 6].

To prevent unnecessary complications in aligning the tooth in the arch, orthodontic and surgical treatments should not be postponed [7]. Several surgical procedures for exposing impacted teeth

before orthodontic tooth movement have been described [8]. Labial impacted teeth have two most common surgical exposure techniques, including: (1) exposing the entire labial aspect of the anatomic crown with total excision of all keratinized tissue (the window approach) and (2) exposing only 4-5 mm of the most superficial portion of the labial aspect of the cusp tip while retaining 2-3 mm of keratinized tissues [9, 10]. The available room for tooth alignment was sufficient in this situation, and the tooth was brought into the correct anatomical position in the dental arch. It has been proposed and demonstrated that the "window" technique results in statistically significant loss of attachment, recession, and gingival irritation on the maxillary incisor after surgical exposure [11]. As a result, either keratinized gingiva or an apical flap must be maintained. This method seeks to achieve keratinized gingiva all the way around the emerging tooth. It is critical for a tooth to emerge via connected gingival rather than alveolar mucosa [11]. If the impacted tooth is diagnosed with its root fully grown or if it is in an unfavorable position, a combination of surgical and orthodontic therapy is required.

Conclusion

The treatment of an unerupted tooth will be determined by its condition, location, and the existence of sufficient space in the dental arch to accommodate it. When the impacted tooth is diagnosed with its root completely developed or in an unfavorable position, surgical and orthodontic therapy are necessary. The use of electrocautery improved patient comfort by reducing intra-operative bleeding, discomfort, edema, epithelization, infection, and operating time. For surgical intraoral procedures in children, electrocautery is indicated. Multidisciplinary collaboration with a full diagnostic and realistic treatment plan should be done for the optimal management of impacted teeth to obtain optimum cosmetic and functional results. In the

meanwhile, periodontal health factors should be taken into account to achieve desired results.

Competing interests

The authors declare no competing interests.

Authors' contributions

All authors read and approved the final version of the manuscript.

Acknowledgments

The authors thank the patient who agreed to have his photos taken and to Doctor Windra who helped with the data collection preparation.

Table and figures

Table 1: cephalometric analysis

Figure 1: pre-treatment profile, intra-oral, and radiograph view

Figure 2: (A) pre-operation, (B) frenectomy with electrocautery, (C) suturing, (D) removal of the surgical suture after 1 week

Figure 3: after surgical exposure, the eruption ball was bonded to impacted incisor

Figure 4: intra-oral after-braces were debonding

References

1. Shaw WC, O'Brien KD, Richmond S, Brook P. Quality control in orthodontics: risk/benefit considerations. *Br Dent J.* 1991 Jan 5;170(1): 33-7. [PubMed](#) | [Google Scholar](#)
2. Jindal G, Kumar D. Developmental malformation of primary and permanent dentition: a rare sequel of trauma. *J Contemp Dent Pract.* 2013 Sep 1;14(5): 944-7. [PubMed](#) | [Google Scholar](#)
3. Al-Falaki R, Hughes FJ, Wadia R. Minimally Invasive Treatment of Infrabony Periodontal Defects Using Dual-Wavelength Laser Therapy. *Int Sch Res Not.* 2016 Jun 2;2016: 7175919. [PubMed](#) | [Google Scholar](#)

4. Hendro OV, Laksono V, Prahasanti C. Combination of frenotomy and gingivectomy treatment with laser diodes as aesthetic corrections: a case report. *Dentino J Kedokt Gigi.* 2020;5: 194-200 G. **PubMed**
5. Lin HK, Pan YH, Salamanca E, Lin Y Te, Chang WJ. Prevention of Bone Resorption by HA-TCP + Collagen Composite after Tooth Extraction: A Case Series. *Int J Environ Res Public Health.* 2019 Nov 21;16(23): 4616. **PubMed | Google Scholar**
6. Mustafa AB. Prevalence of Impacted Pre-Molar Teeth in College of Dentistry, King Khalid University, Abha, Kingdom of Saudi Arabia. *J Int Oral Heal.* 2015 Jun;7(6): 1-3. **PubMed | Google Scholar**
7. Tanaka E, Watanabe M, Nagaoka K, Yamaguchi K, Tanne K. Orthodontic traction of an impacted maxillary central incisor. *J Clin Orthod.* 2001 Jun;35(6): 375-8. **PubMed | Google Scholar**
8. Uematsu S, Uematsu T, Furusawa K, Deguchi T, Kurihara S. Orthodontic treatment of an impacted dilacerated maxillary central incisor combined with surgical exposure and apicoectomy. *Angle Orthod.* 2004 Feb;74(1): 132-6. **PubMed | Google Scholar**
9. Kuftinec MM, Shapira Y. The impacted maxillary canine: II. Clinical approaches and solutions. *ASDC J Dent Child.* Sep-Oct 1995;62(5): 325-34. **PubMed | Google Scholar**
10. Kuftinec M, Shapira Y. The impacted maxillary canine: I. Review of concepts. *ASDC J Dent Child.* Sep-Oct 1995;62(5): 317-24. **PubMed | Google Scholar**
11. Cercadillo-Ibarguren I, Gargallo-Albiol J, Abad-Sanchez D, Echeverria-Garcia J, Berini-Aytes L, Gay-Escoda C. Periodontal health and esthetic results in impacted teeth exposed by apically positioned flap technique. *Med Oral Patol Oral y Cir Bucal.* 2011 Jan 1;16(1): e89-95. **PubMed | Google Scholar**

Table 1: cephalometric analysis

Parameter	Normal	Patient	Analysis
SNA	83,3 ± 2°	82°	Normal
SNB	81 ± 2°	78°	Md Hypo
ANB	2,5 ± 2°	4°	Class I
A-M line	2 ± 2 mm	4 mm	Normal
B-M line	-1 ± 2 mm	2 mm	Normal
Wits	1 ± 2 mm	2 mm	Class I
Go-Gn-Sn	32 ± 3°	30°	Normal
FMA	26 ± 3°	28°	Normal
I - SN	109 ± 6°	96°	Normal
I - MP	96 ± 5°	92°	Normal
I - I	125 ± 5°	138°	Retroclination
Naso labial angle	93 ± 3°	95°	Normal
Lower lip - E line	1 ± 1 mm	2 mm	Normal



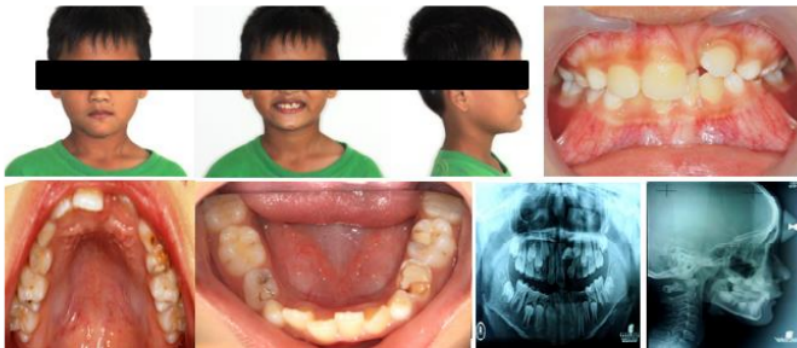

Figure 1: pre-treatment profile, intra-oral, and radiograph view



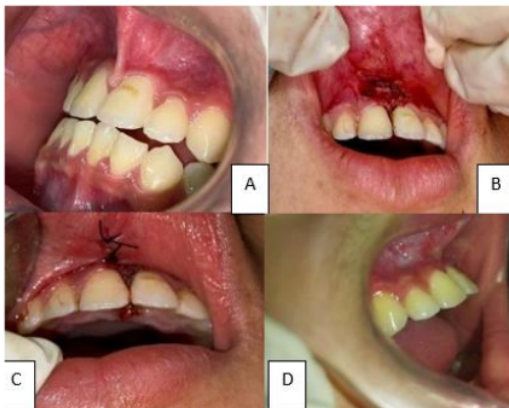

Figure 2: (A) pre-operation, (B) frenectomy with electrocautery, (C) suturing, (D) removal of the surgical suture after 1 week



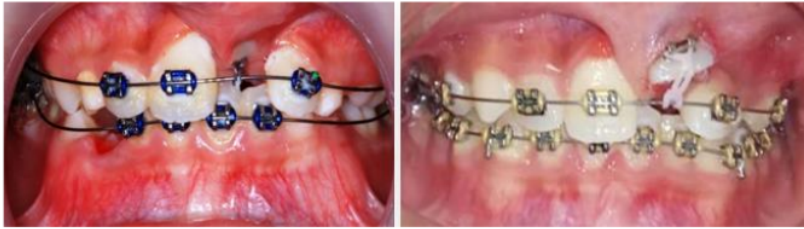

Figure 3: after surgical exposure, the eruption ball was bonded to impact incisor



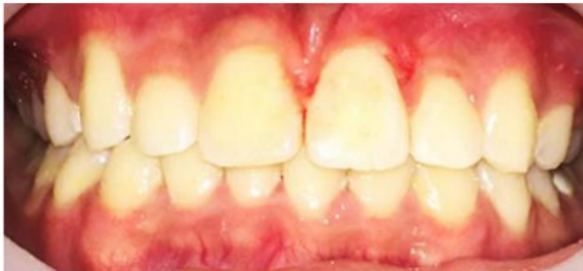

Figure 4: intra-oral after-braces were debonding

Management of impacted maxillary central incisor and abnormality of labial frenulum in children case report

ORIGINALITY REPORT

18%

SIMILARITY INDEX

13%

INTERNET SOURCES

15%

PUBLICATIONS

0%

STUDENT PAPERS

PRIMARY SOURCES

1	Mete Özer, Ismail Şener, Mehmet Bayram. "Bilaterally Impacted Maxillary Central Incisors: Surgical Exposure and Orthodontic Treatment: A Case Report", The Journal of Contemporary Dental Practice, 2006 Publication	2%
2	tsukuba.repo.nii.ac.jp Internet Source	2%
3	www.ijss-sn.com Internet Source	1%
4	garuda.ristekbrin.go.id Internet Source	1%
5	mafiadoc.com Internet Source	1%
6	ortho.jnu.ac.kr Internet Source	1%
7	acikbilim.yok.gov.tr Internet Source	1%

8	www.researchgate.net Internet Source	1 %
9	docksci.com Internet Source	1 %
10	advancesindifferenceequations.springeropen.com Internet Source	1 %
11	Anshul Sharma, Shagun Agarwal, Saumya N Pandey, Suleman A Khan. "From Disharmony to Harmony: Management of Impacted Central Incisor with the Combined Surgical and Orthodontic Approach", Journal of South Asian Association of Pediatric Dentistry, 2019 Publication	1 %
12	Mustika Pramidi, Meirina Gartika, Williyanti Soewondo. "Comparison Between Fones Method and Modified Bass Method of Toothbrushing for Children with Down Syndrome in West Java, Indonesia", Journal of Islamic Dental Association of IRAN, 2019 Publication	1 %
13	Tamara Yuanita, Ridzki A Oktavianti, Debby F Suryani, Mandojo Rukmo, Sri Kunarti, Andrie H Kusuma. "The Inhibitory Ability of Cocoa Pod Husk Extract on Enterococcus faecalis Glucosyltransferase Enzyme Activity", The Journal of Contemporary Dental Practice, 2020	<1 %

14

www.iosrjournals.org

Internet Source

<1 %

15

www.ortodoncia.ws

Internet Source

<1 %

16

Eiji Tanaka, Aki Kawazoe, Saika Nakamura, Goshi Ito, Naoto Hirose, Yuki Tanne, Nobuhiko Kawai, Kotaro Tanimoto, Kazuo Tanne. "An Adolescent Patient with Multiple Impacted Teeth", *The Angle Orthodontist*, 2008

Publication

<1 %

17

Kun Xuan. "Comprehensive and sequential management of an impacted maxillary central incisor with severe crown-root dilacerations : Treatment of an incisor with crown-root dilaceration", *Dental Traumatology*, 12/2010

Publication

<1 %

18

Srinivas Nallanchakrava, Shanthan Mettu, Nagulapally G Reddy, Keerthi Jangam. "Multidisciplinary Approach for the Management of Dilacerated Permanent Maxillary Incisor: A Case Report", *International Journal of Clinical Pediatric Dentistry*, 2020

Publication

<1 %

19

eprints.ugd.edu.mk

Internet Source

<1 %

20

Nagaveni NB. "Management of Impacted Maxillary Central Incisor by Sequential Appliance Therapy- A Clinical Case Report", International Journal of Dentistry and Oral Health, 2015

Publication

<1 %

21

Pavlidis, D.. "Treatment of an impacted dilacerated maxillary central incisor", American Journal of Orthodontics & Dentofacial Orthopedics, 201103

Publication

<1 %

22

Thomas E. Southard, Steven D. Marshall, Laura L. Bonner, Kyungsup Shin. "Practical Early Orthodontic Treatment", Wiley, 2022

Publication

<1 %

Exclude quotes On

Exclude matches Off

Exclude bibliography On

Management of impacted maxillary central incisor and abnormality of labial frenulum in children case report

GRADEMARK REPORT

FINAL GRADE

/100

GENERAL COMMENTS

Instructor

PAGE 1

PAGE 2

PAGE 3

PAGE 4

PAGE 5

PAGE 6

PAGE 7
