

Effect of *Malus sylvestris* Extract on Histopathological Features of Hypercholesterolemic Wistar Rat (*Rattus norvegicus*) Fatty Liver

by Nadhifa Aufazhafarin

Submission date: 16-Apr-2022 11:24AM (UTC+0800)

Submission ID: 1811843155

File name: 13604-Article_Text-26113-1-10-20210105NADHIFA_TANESHA.pdf (1.22M)

Word count: 3145

Character count: 17666

Effect of *Malus sylvestris* Extract on Histopathological Features of Hypercholesterolemic Wistar Rat (*Rattus norvegicus*) Fatty Liver

Nadhifa Tanesha Aufazhafarin¹, Alphania Rahniayu², Ema Qurnianingsih³, Arifa Mustika⁴

¹Student, Faculty of Medicine, Universitas Airlangga, Surabaya, Indonesia, ²Lecturer, Department of Anatomical Pathology, Faculty of Medicine, Universitas Airlangga, Surabaya, Indonesia, ³Lecturer, Department of Medical Biochemistry, Faculty of Medicine, Universitas Airlangga, Surabaya, Indonesia, ⁴Lecturer, Department of Pharmacology and Therapy, Faculty of Medicine, Universitas Airlangga, Surabaya, Indonesia

Abstract

Objective: To evaluate the effect of *Malus sylvestris* extract on improving the degree of steatosis and portal inflammation histopathological features of hypercholesterolemic *Rattus norvegicus* strain wistar. **Method:** Forty-two male rats were divided into 6 groups randomly. Hypercholesterolemic fatty liver induced by giving high-fat diet (HFD) for 46 days on groups 1 to 5, while group 6 given standard diet with the same amount of time. Simvastatin was administered in group 2 at a dose of 0.36 mg/day. Groups 3, 4, and 5 were given *Malus sylvestris* extract (MSE) as a treatment at doses of 90 mg/day, 180 mg/day, and 360 mg/day in sequential order. Simvastatin and MSE were administered for 14 days, from day 33 to 46. On day 47, all rats were sacrificed and the liver was removed for histopathological slides preparation with hematoxylin-eosin (HE) staining. Histopathological results were analyzed using Kruskal Wallis test followed by Mann Whitney test. **Result:** Histopathological analysis showed that *Malus sylvestris* extract improved steatosis and portal inflammation features compared to HFD-fed rats in group 1 ($p < 0.05$). **Conclusion:** *Malus sylvestris* extract improved the degree of steatosis and portal inflammation histopathological features of hypercholesterolemic rat fatty liver.

Keywords: Fatty Liver, Histopathological, Hypercholesterolemic, *Malus sylvestris*, Rat.

Introduction

Non-alcoholic fatty liver disease (NAFLD) is the accumulation of excess fat in the liver with more than 5% of hepatocytes containing visible lipid vacuoles or steatosis affecting at least 5% of the liver weight without heavy alcohol consumption or other secondary causes¹. The disease can progress from harmless simple non-alcoholic steatosis (NAS) to non-alcoholic steatohepatitis (NASH), a form of inflammation that damages the liver cells². Liver cell damage then can lead to fibrosis, cirrhosis, and eventually hepatocellular carcinoma (HCC), which require liver transplantation³. Although cirrhosis due to hepatitis C is the leading cause of liver transplantation in the United States, NAFLD rank the second. As prevalence continues to increase, NAFLD will become major health problems and the

major cause of liver transplantation in the future⁴. This will also increase the demand for liver transplantation with fewer good-quality organs, as more donors have steatotic livers⁵.

NAFLD has emerged as the most common chronic liver disease in developed countries. However, the prevalence of NAFLD continues to increase even in developing countries due to worldwide epidemic of obesity and other metabolic syndromes⁶. The prevalence of NAFLD worldwide is approximately 25.24%, with highest prevalence in the Middle East (31.79%) and South America (30.45%)⁷. In Asia, there is almost 10% increase in prevalence from the initial 25.28% in 1999-2005 to 33.90% in 2012-2017⁸. The data have shown that the cases will always increase and become a problem not only in Western countries but also in Asia

due to urbanization. Urbanization will lead to sedentary lifestyle with excessive dietary consumption resulting in obesity, a risk factor for NAFLD⁹. Apart from obesity, NAFLD also accompanied by hyperlipidemia, hypertension, type 2 diabetes, cardiovascular disease, and other metabolic syndromes that may affect not only the liver but also the person's systemic condition^{3,7}.

Environmental factors play an important role in the development of NAFLD, such as eating habits, daily activities, and socioeconomic factors¹⁰. Dietary patterns of high sodium and fat with low consumption of fresh fruit have been found in NAFLD patients¹¹. By eating fruits and vegetables, especially apples, can reduce the risk of NAFLD due to fiber and chemical contents in apples such as flavonoids, polyphenols, and carotenoids, which have antioxidant and anti-inflammatory effects to prevent and protect the liver from NAFLD¹². So far, there are only few studies regarding to the effect of apples on treating NAFLD and there are no studies specifically using *Malus sylvestris*. Hence, this study aimed to evaluate the effect of *Malus sylvestris* extract on improving histopathological features of hypercholesterolemic Wistar rat (*Rattus norvegicus*) fatty liver.

Materials and Methods

Malus sylvestris collection and extraction:

Malus sylvestris were collected from apple farm in Junggo Village, Bumiaji, Batu, Indonesia. The apples were washed, drained, and weighed. *Malus sylvestris* with their skins were cut into thin strips and air-dried in the shade. To maximize the drying process, apple slices were roasted at 45°C for about 48 hours or until completely dried. The dried apple slices were crushed in a blender and sieved into powder. *Malus sylvestris* powder then extracted with 96% ethanol using percolation technique. Extraction process was continued with rotary evaporator to removed the alcohol content and a thick extract will be produced.

Experimental Animal:

Forty-two male Wistar rats around 2-3 months old weighing between 125-200g were used for the study. They were cared for in clean well-ventilated cages with light/dark cycle 12 h respectively and were given water

and either a standard or high-fat diet (HFD) *ad libitum*. Before the experiment began, they will be acclimatized for seven days with a standard diet in the Experimental Animal Unit of Pharmacology Laboratory within Faculty of Medicine, Universitas Airlangga, Surabaya, Indonesia.

Experimental design¹³:

Forty-two Wistar rats were randomized and divided into 6 groups each containing 7 rats. Group I received HFD served as negative control rats. Group II received HFD and simvastatin at dose of 0,36 mg/day served as positive control rats. Group III received HFD and *Malus sylvestris* extract at dose of 90 mg/day. Group IV received HFD and *Malus sylvestris* extract at dose of 180 mg/day. Group V received HFD and *Malus sylvestris* extract at dose of 360 mg/day. Group VI received standard diet served as normal control rats. Standard or high-fat diet for the rats was given for 46 days. Simvastatin and *Malus sylvestris* extract (MSE) were administered orally by using oral gavage for 14 days (day 33-46). On day 47, all animals were euthanized using chloroform and sacrificed by cervical dislocation. The liver was removed for histopathological analysis.

Histopathological studies:

All livers were fixed by immersing it in 10% neutral buffer formalin for 24 hours. Histopathological preparations continued with dehydration, clearing, impregnation, and then making paraffin blocks, which were cut by microtome with thickness of 4-5 µm. The tissue slices were attached to glass object and then stained with hematoxylin-eosin (HE). Histopathological slides were observed per field of view under light microscope at 100x magnification to determine the observed area and 400x magnification to observe the cells more clearly. Observation of liver cells used semi quantitative scoring system to evaluate steatosis and portal inflammation features¹⁴.

²⁶ Statistical Analysis

Statistical analysis was performed using SPSS 20 for windows and the results were represented as mean. All results were analyzed statistically by Kruskal Wallis test, followed by Mann Whitney test to determine the significant difference between groups.

Result

The results were considered to be statistically significant when $p < 0.05$. Mean rank value of steatosis and portal inflammation from statistical analysis can be seen in Table 1.

Table 1: Effect of MSE on histopathological features of hypercholesterolemic rats

Histopathology Features	Group I	Group II	Group III	Group IV	Group V	Group VI
Steatosis	33.71a	19.86b	22.64b	18.00b	17.07b	14.29b
Portal Inflammation	34.86a	20.14b	20.14b	18.33b	14.71b	17.43b

Values are represented in mean. Different superscript letters indicate significant difference ($p < 0.05$).

Under the microscope, rats in normal control groups showed normal liver histology with minimal steatosis and portal inflammation features (Fig. 1F and 2F). Rats fed with HFD in positive control group showed severe fat vacuoles accumulation (steatosis) in liver cell cytoplasm (Fig. 1A) as well as inflammatory cell infiltration in portal area (Fig. 2A). However, Fig. 1B and 2B showed reduced fatty change and inflammatory cell in the portal area in simvastatin group, this suggest that the drug could alleviate steatosis and portal inflammation. All doses of MSE also showed similar result as simvastatin group by improving steatosis (Fig. 1C, 1D, 1E) and portal inflammation (Fig. 2C, 2D, 2E) features compared to positive control group.

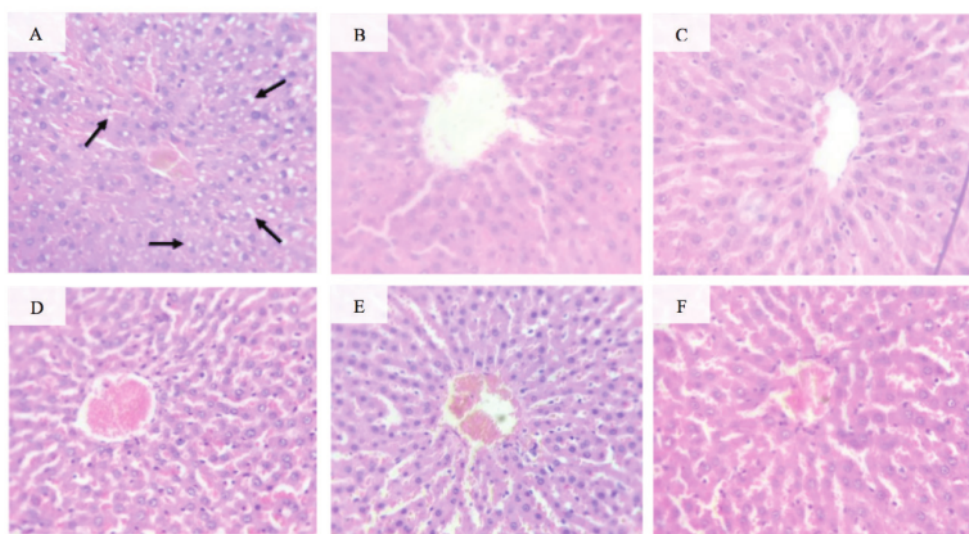

Figure 1. Effect of MSE on improving steatosis features in liver histopathology

(A) Liver tissue of HFD induced rats. Black arrows indicate fatty vacuoles in liver cell cytoplasm (steatosis). (B) Liver tissue of rats treated with simvastatin. (C) Liver tissue of rats treated with MSE at doses of 90 mg/day. (D) Liver tissue of rats treated with MSE at doses of 180 mg/day. (E) Liver tissue of rats treated with MSE at doses of 360 mg/day. (F) Liver tissue of normal control rats.

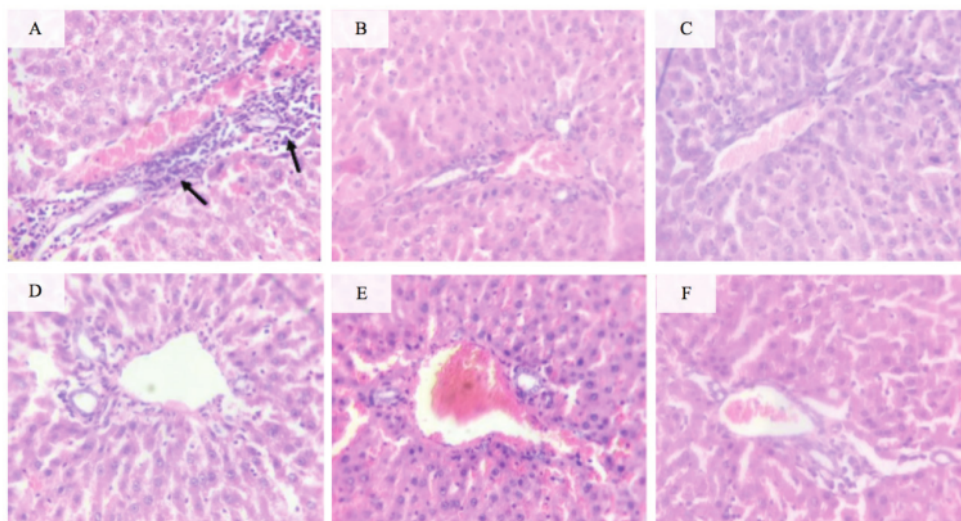

Figure 2. Effect of MSE on improving portal inflammation features in liver histopathology

(A) Liver tissue of HFD induced rats. Black arrows indicate inflammatory cells that fill the portal area. (B) Liver tissue of rats treated with simvastatin. (C) Liver tissue of rats treated with MSE at doses of 90 mg/day. (D) Liver tissue of rats treated with MSE at doses of 180 mg/day. (E) Liver tissue of rats treated with MSE at doses of 360 mg/day. (F) Liver tissue of normal control rats.

Discussion

Accumulation of lipid droplets in liver cells can be macrovesicular or microvesicular, which is rich in triacylglycerol (TAG). Liver does not store TAG in normal conditions, but exposure to stress due to excessive intake of fat or carbohydrates such as HFD consumption may cause fat accumulation in the liver¹⁵. This is associated with lipotoxicity because it increases mitochondrial stress. Mitochondrial dysfunction increased reactive oxygen species (ROS) production, which reduces antioxidants that act as a defense against oxidative stress in the liver¹⁶. Ongoing oxidative stress may lead to lipid peroxidation that causes lesions to liver cells leading to degeneration and necrosis¹⁷. The end products of lipid peroxidation, malondialdehyde, have chemoattractant properties that activate stellate cells as collagen producers and pro-inflammatory cytokines such as tumor necrosis factor alpha (TNF- α) that activates c-Jun N-terminal kinases (JNK) pathway and nuclear factor kappa light chain enhancer of activated B cells (NF- κ B), induce the release for more pro-inflammatory cytokines mediating liver inflammation¹⁸. This may lead to NASH with mixed lesion of necrosis, inflammatory

infiltrates, and fibrosis, in addition to steatosis¹⁹.

This study showed that MSE give hepatoprotective effect by improving steatosis and portal inflammation features compared to rats fed with HFD. This might be due to the presence of polyphenols and pectin in *Malus sylvestris*, which have metabolic regulatory, antioxidant, and anti-inflammatory properties. Polyphenols reduce TAG accumulation by various mechanisms, including inhibition of lipogenesis and promotion of fatty acid catabolism by down-regulating sterol regulatory element-binding protein 1c (SREBP-1c), which has a major role in lipogenesis²⁰. Dietary fiber has also been shown to reduce the risk of NAFLD. Pectin is one of the dissolved dietary fibers found in apple in high concentrations, which increase the amount of intestinal microbiota that ferments pectin into short chain fatty acids (SCFAs) in large intestine²¹. SCFAs, containing 2-5 carbons such as propionate inhibit carbohydrate response element binding protein (ChREBP), acetyl-coenzyme A carboxylase (ACC), and fatty acid synthase (FAS) which plays role in liver lipogenesis²².

Polyphenols showed anti-inflammatory effect through several signaling pathways, such as by suppressing the activation of the NF- κ B pathway, decreasing JNK phosphorylation protein, reducing levels of serum inflammatory cytokines, and increasing antioxidant defenses via the nuclear factor erythroid 2-related factor 2 (Nrf2) pathway^{23,24}. In addition to polyphenols, other components in apples, such as pectin and its fermented products (SCFAs), can inhibit the secretion of TNF- α and NF- κ B activation that suppress the progression of liver damage²⁵.

The ability of apple extract on improving histopathological features of fatty liver can also be seen from previous studies with similar results with this study^{26,27,28}. In addition, apple extract also showed lower levels of serum total cholesterol, low-density lipoprotein cholesterol (LDL-c), and triglycerides (TG) compared to Western diet (high fat and sugar) group²⁸. Further research is needed to investigate certain active ingredient isolates in *Malus sylvestris* extract, which have dominant role on ameliorating NAFLD histopathological features. It is also necessary to examine the effects of *Malus sylvestris* extract other than histopathological studies, as the diagnosis of NAFLD may be made by other tests²⁹.

Conclusion

Malus sylvestris extract improve the degree of steatosis and portal inflammation histopathological features of hypercholesterolemic rat fatty liver. This shows that *Malus sylvestris* provide hepatoprotective effect that could act as a potential treatment for NAFLD.

Conflict of Interest: The authors declare no conflict of interest.

Ethical Clearance: This study had been approved by Faculty of Medicine, Universitas Airlangga, Surabaya, Indonesia.

Source of Funding: Self funding.

Acknowledgements: The authors are thankful to the authorities of Faculty of Medicine, Universitas Airlangga for providing the necessary facilities for this experiment.

References

1. Abd El-Kader SM, El-Den Ashmawy EMS. Non-alcoholic fatty liver disease: The diagnosis and management. *World Journal of Hepatology*. 2015; 7(6): 846–858.
2. Ahmed M. Non-alcoholic fatty liver disease in 2015. *World Journal of Hepatology*. 2015; 7(11): 1450–1459.
3. Metrakos P, Nilsson T. Non-alcoholic fatty liver disease--a chronic disease of the 21st century. *Journal of Biomedical Research*. 2018; 32(5): 327–335.
4. Wong RJ, Aguilar M, Cheung R, Perumpail RB, Harrison SA, Younossi ZM, Ahmed A. Nonalcoholic steatohepatitis is the second leading etiology of liver disease among adults awaiting liver transplantation in the United States. *Gastroenterology*. 2015; 148(3): 547–555.
5. Mikolasevic I, Filipec-Kanizaj T, Mijic M, Jakopic I, Milic S, Hrstic I, Burra P. Nonalcoholic fatty liver disease and liver transplantation - Where do we stand?. *World Journal of Gastroenterology*. 2018; 24(14): 1491–1506.
6. Pappachan JM, Babu S, Krishnan B, Ravindran NC. Non-alcoholic Fatty Liver Disease: A Clinical Update. *Journal of Clinical and Translational Hepatology*. 2017; 5(4): 384–393.
7. Younossi ZM, Koenig AB, Abdelatif D, Fazel Y, Henry L, Wymer M. Global epidemiology of nonalcoholic fatty liver disease—Meta-analytic assessment of prevalence, incidence, and outcomes. *Hepatology*. 2016; 64(1): 73–84.
8. Li J, Zou B, Yeo YH, Feng Y, Xie X, Lee DH, Fujii H, Wu Y, Kam LY, Ji F, Li X, Chien N, Wei M, Ogawa E, Zhao C, Wu X, Stave CD, Henry L, Barnett S, Takahashi H, Furusyo N, Eguchi Y, Hsu YC, Lee TY, Ren W, Qin C, Jun DW, Toyoda H, Wong VWS, Cheung R, Zhu Q, Nguyen MH. Prevalence, incidence, and outcome of non-alcoholic fatty liver disease in Asia, 1999–2019: a systematic review and meta-analysis. *The Lancet Gastroenterology and Hepatology*. 2019; 4 (5): 389–398.
9. Fan JG, Kim SU, Wong VWS. New trends on obesity and NAFLD in Asia. *Journal of hepatology*. 2017; 67(4): 862–873.
10. Younossi Z, Anstee QM, Marietti M, Hardy T, Henry L, Eslam M, George J, Bugianesi E. Global burden of NAFLD and NASH: Trends, predictions, risk factors and prevention. *Nature Reviews Gastroenterology and Hepatology*. 2018; 15(1): 11–

- 20.
11. McCarthy EM, Rinella ME. The Role of Diet and Nutrient Composition in Nonalcoholic Fatty Liver Disease. *Journal of the Academy of Nutrition and Dietetics*. 2012; 112(3): 401-409.
12. Corcoran MP, McKay DL, Blumberg JB. Flavonoid basics: Chemistry, sources, mechanisms of action, and safety. *Journal of Nutrition in Gerontology and Geriatrics*. 2012; 31(3): 176-189.
13. Nurman Z, Masrul, Sastri S. Pengaruh Pektin Buah Apel (*Malus Sylvestris Mill*) Terhadap Kadar LDL Kolesterol pada Tikus Putih Jantan (*Rattus Novergicus*) Hiperkolesterolemia. *Jurnal Kesehatan Andalas*. 2017; 6(3): 679.
14. Brunt EM, Janney CG, Di Bisceglie AM, Neuschwander-Tetri BA, Bacon BR. Nonalcoholic steatohepatitis: a proposal for grading and staging the histological lesions. *The American Journal of Gastroenterology*. 1999; 94(9), 2467-2474.
15. Nassir F, Rector RS, Hammoud GM, Ibdah JA. Pathogenesis and prevention of hepatic steatosis. *Gastroenterology and Hepatology*. 2015; 11(3): 167-175.
16. Neuschwander-Tetri BA. Hepatic lipotoxicity and the pathogenesis of nonalcoholic steatohepatitis: the central role of nontriglyceride fatty acid metabolites. *Hepatology*. 2010; 52(2): 774-788.
17. Aguirre L, Portillo MP, Hijona E, Bujanda L. Effects of resveratrol and other polyphenols in hepatic steatosis. *World Journal of Gastroenterology*. 2014; 20(23): 7366-7380.
18. Tilg H, Moschen AR. Insulin resistance, inflammation, and non-alcoholic fatty liver disease. *Trends In Endocrinology and Metabolism*. 2008; 19(10): 371-379.
19. Angulo P, Lindor KD. Non-alcoholic fatty liver disease. *Journal of Gastroenterology and Hepatology*. 2002; 17: S186-S190
20. Rodriguez-Ramiro I, Vauzour D, Minihane AM. Polyphenols and non-alcoholic fatty liver disease: Impact and mechanisms. In *Proceedings of the Nutrition Society*. 2016; 75(1): 47-60.
21. Tian L, Scholte J, Borewicz K, van den Bogert B, Smidt H, Scheurink AJ, Gruppen H, Schols HA. Effects of pectin supplementation on the fermentation patterns of different structural carbohydrates in rats. *Molecular nutrition & food research*. 2016; 60(10): 2256-2266.
22. Tilg H, Cani PD, Mayer EA. Gut microbiome and liver diseases. *Gut*. 2016; 65(12): 2035-2044.
23. Li S, Tan HY, Wang N, Cheung F, Hong M, Feng Y. The Potential and Action Mechanism of Polyphenols in the Treatment of Liver Diseases. *Oxidative Medicine and Cellular Longevity*. 2018; 8394818.
24. Abenavoli L, Milic N, Luzzi F, Boccuto L, De Lorenzo A. Polyphenols treatment in patients with nonalcoholic fatty liver disease. *Journal of Translational Internal Medicine*. 2017; 5(3): 144-147.
25. Li W, Zhang K, Yang H. Pectin Alleviates High Fat (Lard) Diet-Induced Nonalcoholic Fatty Liver Disease in Mice: Possible Role of Short-Chain Fatty Acids and Gut Microbiota Regulated by Pectin. *Journal of Agricultural and Food Chemistry*. 2018; 66(30): 8015-8025.
26. Li D, Liu F, Wang X, Li X. Apple Polyphenol Extract Alleviates High-Fat-Diet-Induced Hepatic Steatosis in Male C57BL/6 Mice by Targeting LKB1/AMPK Pathway. *Journal of Agricultural and Food Chemistry*. 2019; 67(44): 12208-12218.
27. Skinner RC, Warren DC, Lateef SN, Benedito VA, Tou JC. Apple pomace consumption favorably alters hepatic lipid metabolism in young female Sprague-Dawley rats fed a western diet. *Nutrients*. 2018; 10(12): 1882.
28. Cho KD, Han CK, Lee BH. Loss of body weight and fat and improved lipid profiles in obese rats fed apple pomace or apple juice concentrate. *Journal of Medicinal Food*. 2013; 16(9): 823-830.
29. Wilkins T, Tadmok A, Hepburn I, Schade RR. Nonalcoholic fatty liver disease: Diagnosis and management. *American Family Physician*. 2013; 88(1): 35-42.

Effect of Malus sylvestris Extract on Histopathological Features of Hypercholesterolemic Wistar Rat (Rattus norvegicus) Fatty Liver

ORIGINALITY REPORT

27%

SIMILARITY INDEX

24%

INTERNET SOURCES

23%

PUBLICATIONS

3%

STUDENT PAPERS

PRIMARY SOURCES

- 1** Xu Wang, Jiewen Xie, Juan Pang, Hanyue Zhang et al. "Serum SHBG is associated with the development and regression of non-alcoholic fatty liver disease: a prospective study", *The Journal of Clinical Endocrinology & Metabolism*, 2019
Publication 4%
- 2** cris.maastrichtuniversity.nl
Internet Source 2%
- 3** Shehab M Abd El-Kader. "Non-alcoholic fatty liver disease: The diagnosis and management", *World Journal of Hepatology*, 2015
Publication 1%
- 4** www.hindawi.com
Internet Source 1%
- 5** apicareonline.com
Internet Source 1%

6	Submitted to Universitas Airlangga Student Paper	1 %
7	pjmhsonline.com Internet Source	1 %
8	www.ijphrd.com Internet Source	1 %
9	Qisen Xiang, Zhigang Liu, Yutang Wang, Haifang Xiao, Wanqiang Wu, Chunxia Xiao, Xuebo Liu. "Carnosic acid attenuates lipopolysaccharide-induced liver injury in rats via fortifying cellular antioxidant defense system", Food and Chemical Toxicology, 2013 Publication	1 %
10	Junxi Liu, Shiu Lun Au Yeung, Man Ki Kwok, June Yue Yan Leung, Lai Ling Hui, Gabriel Matthew Leung, C. Mary Schooling. "The effect of liver enzymes on body composition: A Mendelian randomization study", PLOS ONE, 2020 Publication	1 %
11	"Evidence and Rational Based Research on Chinese Drugs", Springer Science and Business Media LLC, 2013 Publication	1 %
12	ejournal.unesa.ac.id Internet Source	1 %

13	pdfs.semanticscholar.org Internet Source	1 %
14	www.science.gov Internet Source	1 %
15	Monjur Ahmed. "Non-alcoholic fatty liver disease in 2015", World Journal of Hepatology, 2015 Publication	1 %
16	www.njleg.state.nj.us Internet Source	1 %
17	joe.bioscientifica.com Internet Source	1 %
18	pubmed.ncbi.nlm.nih.gov Internet Source	1 %
19	www.frontiersin.org Internet Source	1 %
20	www.jrheum.org Internet Source	1 %
21	www.researchgate.net Internet Source	1 %
22	www.jemds.com Internet Source	1 %
23	E. Sanmuga Priya, S. Venkataraman. " Anti-inflammatory Effect of . Seeds on Acute and	<1 %

Subacute Inflammation in Experimental Rat Models ", Pharmaceutical Biology, 2008

Publication

24

Tatjana Boroja, Jelena Katanić, Gvozden Rosić, Dragica Selaković et al. "Summer savory (*Satureja hortensis* L.) extract: Phytochemical profile and modulation of cisplatin-induced liver, renal and testicular toxicity", *Food and Chemical Toxicology*, 2018

Publication

<1 %

25

Wenfeng Li, Kun Zhang, Hongyan Yang. "Pectin Alleviates High Fat (Lard) Diet-Induced Nonalcoholic Fatty Liver Disease in Mice: Possible Role of Short-Chain Fatty Acids and Gut Microbiota Regulated by Pectin", *Journal of Agricultural and Food Chemistry*, 2018

Publication

<1 %

26

www.nature.com

Internet Source

<1 %

27

library.ehaweb.org

Internet Source

<1 %

28

www.e-journal.unair.ac.id

Internet Source

<1 %

29

www.karger.com

Internet Source

<1 %

30

www.ncbi.nlm.nih.gov

Internet Source

<1 %

31

Tania M. Welzel, Barry I. Graubard, Stefan Zeuzem, Hashem B. El-Serag, Jessica A. Davila, Katherine A. McGlynn. "Metabolic syndrome increases the risk of primary liver cancer in the United States: A study in the SEER-medicare database", *Hepatology*, 2011

Publication

<1 %

32

www.reproduction-online.org

Internet Source

<1 %

Exclude quotes Off

Exclude matches < 10 words

Exclude bibliography On

Effect of Malus sylvestris Extract on Histopathological Features of Hypercholesterolemic Wistar Rat (Rattus norvegicus) Fatty Liver

GRADEMARK REPORT

FINAL GRADE

/0

GENERAL COMMENTS

Instructor

PAGE 1

PAGE 2

PAGE 3

PAGE 4

PAGE 5

PAGE 6
