

Source details

British Journal of Neurosurgery Scopus coverage years: from 1987 to Present	CiteScore 2021 2.2	(j)
Publisher: Taylor & Francis ISSN: 0268-8697 E-ISSN: 1360-046X Subject area: Medicine: Surgery Medicine: Neurology (clinical)	SJR 2021 0.322	Ū
Source type: Journal View all documents > Set document alert Save to source list Source Homepage	SNIP 2021 0.577	Ó

CiteScore CiteScore rank & trend Scopus content coverage

i Improved CiteScore methodology
 CiteScore 2021 counts the citations received in 2018-2021 to articles, reviews, conference papers, book chapters and data
 papers published in 2018-2021, and divides this by the number of publications published in 2018-2021. Learn more >

1,322 Citations to date

546 Documents to date

CiteScoreTracker 2022 ①

Last updated on 05 April, 2023 • Updated monthly

2.4 =



CiteScore rank 2021 ①

Category	Rank	Percentile
Medicine — Surgery	#217/469	53rd
Medicine — Neurology (clinical)	#232/359	35th

View CiteScore methodology > CiteScore FAQ > Add CiteScore to your site c°

Q

About Scopus

What is Scopus Content coverage Scopus blog Scopus API Privacy matters

Language

日本語版を表示する

查看简体中文版本 查看繁體中文版本

Просмотр версии на русском языке

Customer Service

Help Tutorials Contact us

ELSEVIER

Terms and conditions iangle Privacy policy in a structure policy in the second structure policy is the second structure policy of the second structure policy is the second structure policy of the second structure policy is the second structure policy of the second structure policy is the second structure policy of the second structure po

 $\label{eq:copyright} \ensuremath{\textcircled{C}} \ensuremath{\textcircled{C}} \ensuremath{\texttt{E}} \ensuremath{\texttt{E}} \ensuremath{\texttt{C}} \ensuremath{\texttt{E}} \ensuremath{\texttt{E}} \ensuremath{\texttt{E}} \ensuremath{\texttt{C}} \ensuremath{\texttt{E}} \ensure$

RELX

									SCIMAGO INSTITUTION	S RANKINGS
SJR	Scimago Journal & Country Rank							Enter Journal 1	Fitle, ISSN or Publisher Name	Q,
		Home	Journal Rankings	Country Rankings	Viz Tools	Help	About Us			

COUNTRY United Kingdom	SUBJECT AREA AND CATEGORY Medicine Medicine (miscellaneous) Neurology (clinical) Surgery	PUBLISHER Informa Healthcare	H-INDEX
PUBLICATION TYPE Journals	ISSN 02688697, 1360046X	COVERAGE 1987-2021	INFORMATION Homepage How to publish in this journal patrick.mitchell@ncl.ac.uk

SCOPE

The British Journal of Neurosurgery is a leading international forum for debate in the field of neurosurgery, publishing original peer-reviewed articles of the highest quality, along with comment and correspondence on all topics of current interest to neurosurgeons worldwide. Coverage includes all aspects of case assessment and surgical practice, as well as wide-ranging research, with an emphasis on clinical rather than experimental material. Special emphasis is placed on postgraduate education with review articles on basic neurosciences and on the theory behind advances in techniques, investigation and clinical management. All papers are submitted to rigorous and independent peer-review, ensuring the journal's wide citation and its appearance in the major abstracting and indexing services.

 $\ensuremath{\bigcirc}$ Join the conversation about this journal

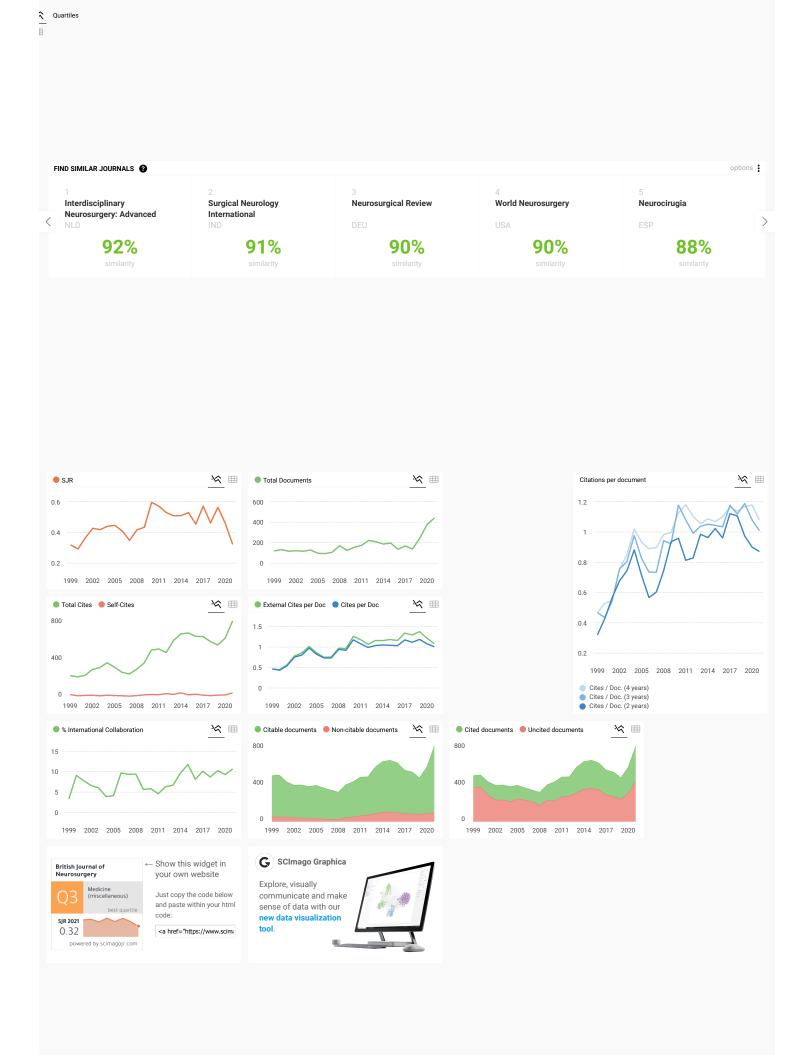

Metrics based on Scopus® data as of April 2022

Leave a comment	
Name	
Email (will not be published)	
Submit	
The users of Opine and	Journal & Country Rank have the possibility to dialogue through comments linked to a

The users of Scimago Journal & Country Rank have the possibility to dialogue through comments linked to a specific journal. The purpose is to have a forum in which general doubts about the processes of publication in the journal, experiences and other issues derived from the publication of papers are resolved. For topics on particular articles, maintain the dialogue through the usual channels with your editor.

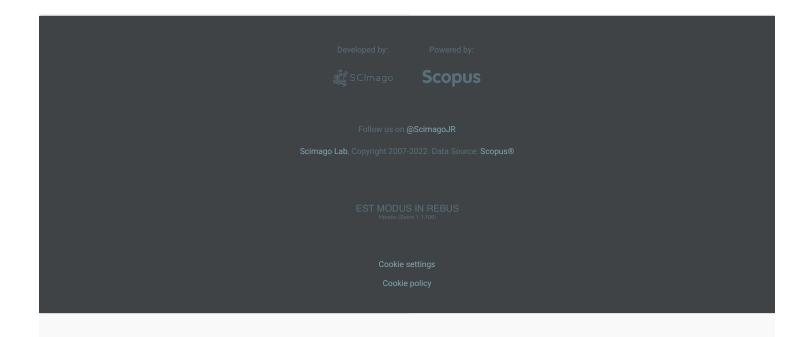

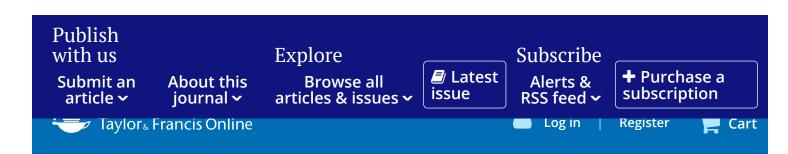

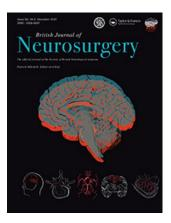

Browse this journal

- Latest articles
- Current issue
- List of issues
- > Open access articles
- Most read articles
- > Most cited articles



Home ► All Journals ► British Journal of Neurosurgery ► List of Issues ► Volume 34, Issue 6

British Journal of Neurosurgery 54, ISSUE 0 (2020)

Publish with us Explore Subscribe Purchase a 🖻 Latest Alerts & Submit an About this Browse all issue subscription article 🗸 journal ~ articles & issues ~ RSS feed ∽ < Issue Issue Issue Issu > 5 3 4 6 Browse by section (All) ~ ΙΞ Display order (Default) ~ 🖌 Download citations 🛛 Download PDFs 🖉 Download issue **Case Report** Report Cranial nerve palsies due to incidental durotomy in lumbar Spine surgery: a case report > Thea Overgaard Wichmann, Sanja Karabegovic & Mikkel Mylius Rasmussen Pages: 599-601 Published online: 13 Oct 2018 170 1 0 Views CrossRef citations Altmetric

Original Articles

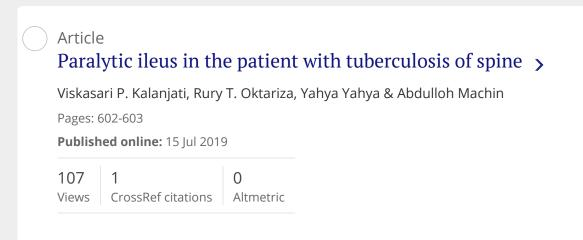

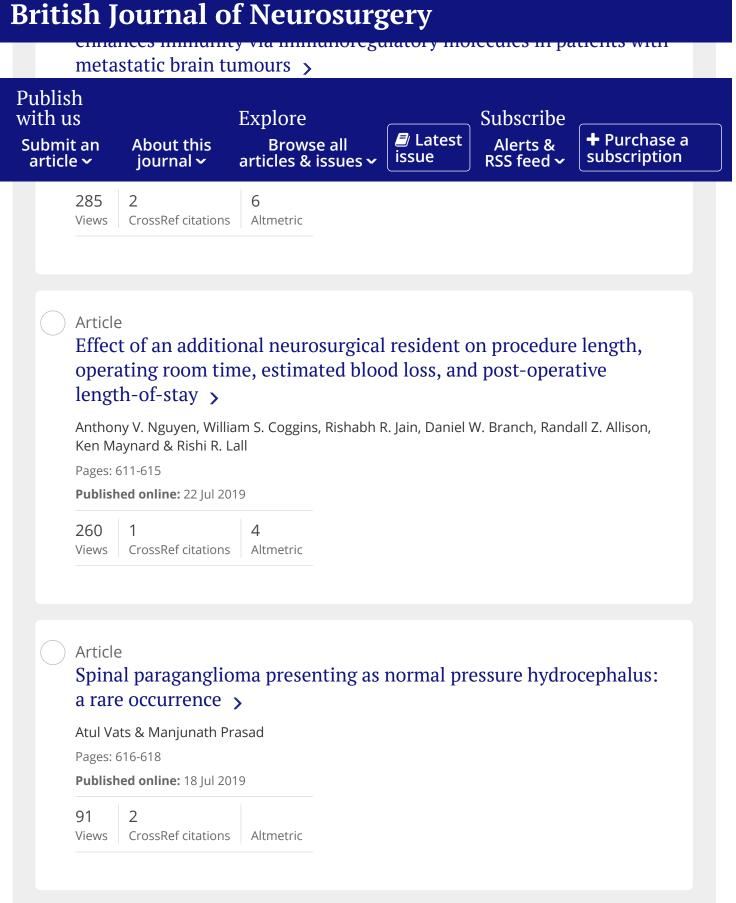

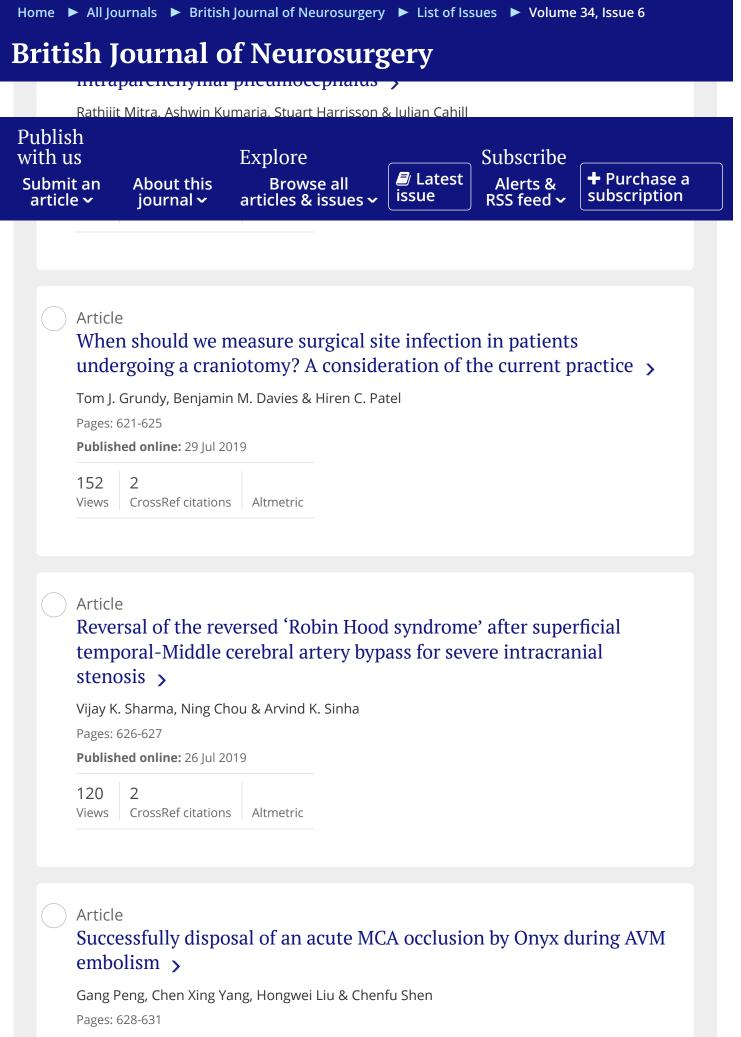

Published online: 13 Sep 2019

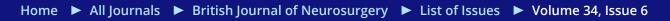

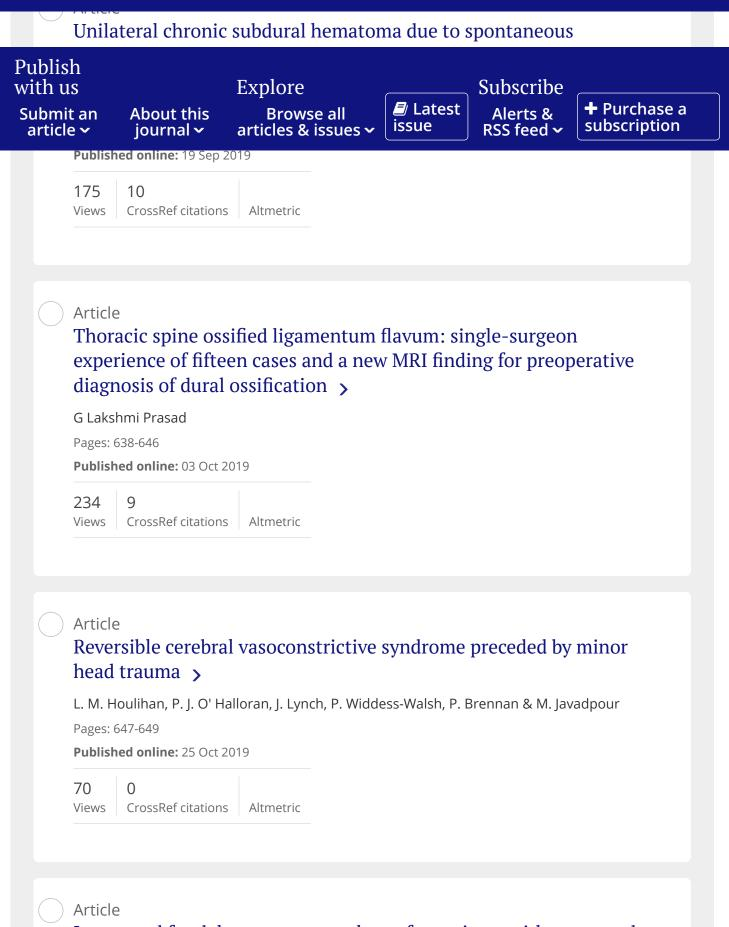

Integrated fundal assessment pathway for patients with suspected shunt malfunction via digital retinal images >

C. Akhunbay-Fudge, F. Evans, V. Long, P. Chumas, R. Corns & A. Sheikh

Pages: 650-653

Published online: 23 Oct 2019

Home ► All Journals ► British Journal of Neurosurgery ► List of Issues ► Volume 34, Issue 6

British Journal of Neurosurgery

th us Ibmit an rticle ~	About this journal ∽	Explore Browse all articles & issues ~	Latest issue	Subscribe Alerts & RSS feed ~	+ Purchase a subscription
Pages:	ernej Zorman, Rob 654-657 hed online: 17 Oct 20 3 CrossRef citations	Altmetric	a & Umang Jash	Patei	
-	ading of strum	a ovarii tumour		-	shunt: first
Josepl Pages:	-	Ort review of the Polyzoidis, Shobha Ra 019 Altmetric		-	

Explosion of dermoid cyst into five intracranial spaces- a rare event >

Raghvendra Ramdasi, Smita Thorve & Chandresh Karnavat

Pages: 667-668

Article

Published online: 12 Nov 2019

Home ► All Journals ► British Journal of Neurosurgery ► List of Issues ► Volume 34, Issue 6

British Journal of Neurosurgery

blish					
bhish bhit an rticle 🗸	About this journal ∽	Explore Browse all articles & issues ~	Latest issue	Subscribe Alerts & RSS feed ~	+ Purchase a subscription
	s. 009-071 shed online: 20 Nov 2	2010			
84 Views	2				
tho Junic Pages Publi	racranial subara racic spinal reg hi Yokosuka, Shunsu s: 672-676 shed online: 20 Nov 2	achnoid hemorrha gion: case report a uke Fukaya, Shinji Yamo 2019	nd literatu	re review >	
183 Views		s Altmetric			6
\sim					
	zure and cognit	tive outcomes of p eries of 12 pediatr	-		
Seiz disc Yao V Zhan Pages	zure and cognit connection: a so Wang, Chao Zhang, X	eries of 12 pediatr Kiu Wang, Lin Sang, Feng	ic patients	>	an Hu & Kai

Article

Hydrocephalus due to aqueductal stenosis presenting with acute bilateral ptosis: case report >

Mingxing Wu, Xiushan Ge, Yanbin Li, Jiye Li, Minglei Ma, Di Wu, Xiaoyin Peng & Bingke Zhang Pages: 683-685

Publis	sh					
with u Subm artic	us it an	About this journal ~	Explore Browse all articles & issues	Latest issue	Subscribe Alerts & RSS feed ~	Purchase a subscription
	Pages: 6	-	ıkitachalam & Rayappa 019	a Chinnusamy		
	201 Views	5 CrossRef citations	Altmetric			
	Syste Conno A. Shet Sonabe Pages: 6	e <mark>ry plus adjuv</mark> <mark>m lymphoma</mark> r J. Kinslow, Ali I. Ra	ae, Alfred I. Neugut, Ch nn, Michael B. Sisti, Jeff ang	nristopher M. Ad	dams, Simon K. C	heng, Sameer
\bigcirc	malfo Coskur	udescence of t ormation type n Yolas & Ayhan Ka	the syringomyelia 1 with duraplast	•	ery of Chiari	
		697-700 ned online: 20 Jan 20 2 CrossRef citations				

Article

Treatment of low flow, indirect cavernous sinus dural arteriovenous fistulas with external manual carotid compression – the UK

Publisi	ieu onine. os reb.	2020			
Publish vith us Submit an article ~	About this journal 、	Explore Browse all articles & issues ~	Latest issue	Subscribe Alerts & RSS feed ~	+ Purchase a subscription
Article	9				
Com disce poste Idris Se Pages:	paring the po ectomy and fu	5	U		

Rare giant primary intracranial angioleiomyoma in lateral ventricle: a case report and the literature review >

Jiangwei Ding, Feng Wang, Yuan Li & Tao Sun

Pages: 710-714

Published online: 31 Jan 2020

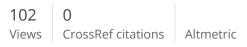

Review Article



Proximal junctional kyphosis following T10-pelvis fusion presenting with neurologic compromise: case presentations and review of the literature >

Matthew Piazza, Patricia Zadnik Sullivan, Peter Madsen, Marc Branche, Brendan McShane, Anissa Saylany, Nikhil Sharma, Vincent Arlet & Ali Ozturk

Pages: 715-720

Published online: 18 Mar 2020

Home ► All Journals ► British Journal of Neurosurgery ► List of Issues ► Volume 34, Issue 6

British Journal of Neurosurgery

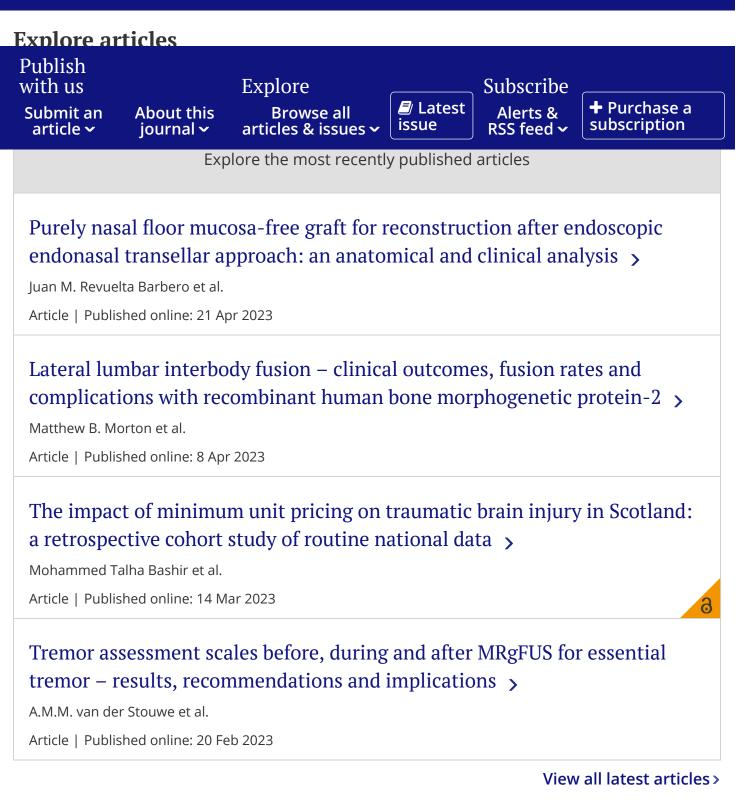

Home ► All Journals ► British Journal of Neurosurgery ► List of Issues ► Volume 34, Iss	Home	🕨 🕨 🕨 🕨	ournals 🕨 🕨	British	Journal of Neurosurgery		List of Issues		Volume 34, Issu	e 6
---	------	---------	-------------	---------	-------------------------	--	----------------	--	-----------------	-----

AULIUIS R&D professionals Open journals Publish with us Subscribe Explore Purchase a 🖅 Latest Alerts & Submit an About this Browse all issue subscription journal 🗸 articles & issues ~ RSS feed ✓ article 🗸 **Opportunities** Help and information Reprints and e-prints Help and contact Advertising solutions Newsroom Accelerated publication All journals Corporate access solutions Books

Keep up to date

Register to receive personalised research and resources by email



Sign me up



Copyright © 2023 Informa UK Limited Privacy policy Cookies Terms & conditions

Taylor & Francis Group

an informa business

Accessibility

Registered in England & Wales No. 3099067 5 Howick Place | London | SW1P 1WG

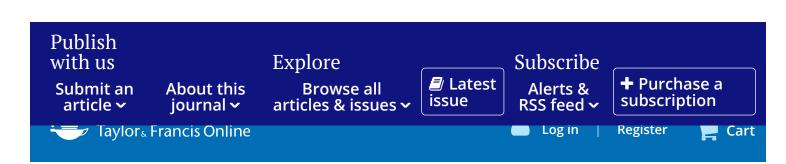

Ready to submit?

Start a new manuscript submission or continue a submission in progress

	Go to submission site 🗹
Submission information	
> Instructions for authors	
> Editorial policies 🕑	
Editing services	
Editing services site	
About this journal	
Journal metrics	
> Aims & scope	
> Journal information	
Society information	
> Editorial board	
> News & call for papers	

Editorial board

Editor-in-Chief:

Nitin Mukerji - South Tees Hospital, UK

of British Neurological Surgeons (SBNS)

Alistair Jenkins - President of Society of British Neurological Surgeons (SBNS)

Publish with us		Explore		Subscribe	
Submit an article 🗸	About this journal ~	Browse all articles & issues ~	┛ Latest issue	Alerts & RSS feed ∽	+ Purchase a subscription
ASSOCIATE E	aitors.				

Keyoumars Ashkan - Kings College Hospitals, London, UK

Julian Cahill - Royal Hallamshire Hospitals, Sheffield, UK

Amedeo Calisto - Oxford University Hospitals, Oxford, UK

Aswin Chari - Great Ormond Street Hospital, London, UK

Ian Coulter - Royal Victoria Infirmary, Newcastle, UK

Andreas Demetriades - Royal Infirmary of Edinburgh, Edinburgh, UK

Pasquale Gallo - Birmingham Childrens Hospital, Birmingham, UK

Kaushik Ghosh - Royal Preston Hospital, Preston, UK

Gregory James - Great Ormond Street Hospital, London, UK

Paul Leach - University Hospital of Wales, Cardiff, UK

Nitin Mukerji - James Cook University Hospital, Middlesbrough, UK

Ravi Nannapaneni - University Hospital of Wales, Cardiff, UK

Philip O'Halloran - Queen Elizabeth Hospital, Birmingham, UK

Mohamed Okasha - Ninewells Hospital, Dundee, UK

KS Manjunath Prasad - James Cook University Hospital, Middlesbrough, UK

Heinke Pulhorn - Ninewells Hospital, Dundee, UK

Iain Robertson - Queens Medical Centre, Nottingham, UK

Asim Sheikh - Leeds General Infirmary, Leeds, UK

Navneet Singh - St. Georges Hospital, London, UK

Saurabh Sinha - Royal Hallamshire Hospitals, Sheffield, UK

Home 🕨 All Journals 🕨 British Journal of Neurosurgery 🕨 Editorial Board						
British Journal of Neurosurgery						
Sample our Medicine Dentistry Nursing						
Publish with us Submit an article ~	About this journal ~	Explore Browse all articles & issues ~	Latest issue	Subscribe Alerts & RSS feed ~	➡ Purchase a subscription	
Information for		O	Open access			
Authors		Overview				
R&D professionals		Open journals				
Editors		Open Select				
Librarians		Do	Dove Medical Press			
Societies		F1	F1000Research			
Opportunities		He	Help and information			
Reprints and e-prints		He	Help and contact			
Advertising solutions		Ne	Newsroom			
Accelerated publication		All	All journals			
Corporate access solutions		Bc	Books			

Keep up to date

Register to receive personalised research and resources by email





Copyright © 2023 Informa UK Limited Privacy policy Cookies Terms & conditions



Accessibility

Registered in England & Wales No. 3099067 5 Howick Place | London | SW1P 1WG



Ready to submit?

Start a new manuscript submission or continue a submission in progress

	Go to submission site 🗹
Submission information	
> Instructions for authors	
> Editorial policies 🕑	
Editing services	
Editing services site	
About this journal	
Journal metrics	
> Aims & scope	
> Journal information	
Society information	
> Editorial board	
> News & call for papers	

Editorial board

Editor-in-Chief:

Nitin Mukerji - South Tees Hospital, UK

of British Neurological Surgeons (SBNS)

Alistair Jenkins - President of Society of British Neurological Surgeons (SBNS)

Publish with us		Explore		Subscribe		
Submit an article 🗸	About this journal ~	Browse all articles & issues ~	┛ Latest issue	Alerts & RSS feed ∽	+ Purchase a subscription	
Associate Eultors.						

Keyoumars Ashkan - Kings College Hospitals, London, UK

Julian Cahill - Royal Hallamshire Hospitals, Sheffield, UK

Amedeo Calisto - Oxford University Hospitals, Oxford, UK

Aswin Chari - Great Ormond Street Hospital, London, UK

Ian Coulter - Royal Victoria Infirmary, Newcastle, UK

Andreas Demetriades - Royal Infirmary of Edinburgh, Edinburgh, UK

Pasquale Gallo - Birmingham Childrens Hospital, Birmingham, UK

Kaushik Ghosh - Royal Preston Hospital, Preston, UK

Gregory James - Great Ormond Street Hospital, London, UK

Paul Leach - University Hospital of Wales, Cardiff, UK

Nitin Mukerji - James Cook University Hospital, Middlesbrough, UK

Ravi Nannapaneni - University Hospital of Wales, Cardiff, UK

Philip O'Halloran - Queen Elizabeth Hospital, Birmingham, UK

Mohamed Okasha - Ninewells Hospital, Dundee, UK

KS Manjunath Prasad - James Cook University Hospital, Middlesbrough, UK

Heinke Pulhorn - Ninewells Hospital, Dundee, UK

Iain Robertson - Queens Medical Centre, Nottingham, UK

Asim Sheikh - Leeds General Infirmary, Leeds, UK

Navneet Singh - St. Georges Hospital, London, UK

Saurabh Sinha - Royal Hallamshire Hospitals, Sheffield, UK

Home 🕨 All Journals 🕨 British Journal of Neurosurgery 🕨 Editorial Board						
British Journal of Neurosurgery						
Sample our Medicine Dentistry Nursing						
Publish with us Submit an article ~	About this journal ~	Explore Browse all articles & issues ~	Latest issue	Subscribe Alerts & RSS feed ~	➡ Purchase a subscription	
Information for		O	Open access			
Authors		Overview				
R&D professionals		Open journals				
Editors		Open Select				
Librarians		Do	Dove Medical Press			
Societies		F1	F1000Research			
Opportunities		He	Help and information			
Reprints and e-prints		He	Help and contact			
Advertising solutions		Ne	Newsroom			
Accelerated publication		All	All journals			
Corporate access solutions		Bc	Books			

Keep up to date

Register to receive personalised research and resources by email





Copyright © 2023 Informa UK Limited Privacy policy Cookies Terms & conditions



Accessibility

Registered in England & Wales No. 3099067 5 Howick Place | London | SW1P 1WG



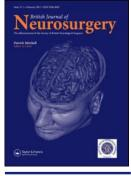

ISSN: 0268-8697 (Print) 1360-046X (Online) Journal homepage: https://www.tandfonline.com/loi/ibjn20

Paralytic ileus in the patient with tuberculosis of spine

Viskasari P. Kalanjati, Rury T. Oktariza, Yahya Yahya & Abdulloh Machin

To cite this article: Viskasari P. Kalanjati, Rury T. Oktariza, Yahya Yahya & Abdulloh Machin (2019): Paralytic ileus in the patient with tuberculosis of spine, British Journal of Neurosurgery, DOI: 10.1080/02688697.2019.1639621

To link to this article: <u>https://doi.org/10.1080/02688697.2019.1639621</u>

1	ſ	1	1	1

Published online: 15 Jul 2019.



🖉 Submit your article to this journal 🗹

Article views: 19



🖸 View related articles 🗹



View Crossmark data 🗹

ORIGINAL ARTICLE

Paralytic ileus in the patient with tuberculosis of spine

Viskasari P. Kalanjati* (b, Rury T. Oktariza*, Yahya Yahya and Abdulloh Machin

Faculty of Medicine, Universitas Airlangga—Dr. Soetomo General Hospital, Surabaya, Indonesia

ABSTRACT

Background: We reported a patient with spinal tuberculosis and paralytic ileus. A 56-year-old Javanese male presented with lower limb paralysis and bowel obstruction 2 weeks prior to admission. He was found to have hypoalbuminemia and hypesthesia from the T7/T9 levels and below. Other than increased alanine aminotransferase, hematology and blood chemical tests were normal. MRI and plain abdominal radiographs confirmed the diagnosis of spinal tuberculosis at the T5/6 level and paralytic ileus. Tubercles in the lymphoid tissue of the intestinal submucosa were not seen. **Conclusion:** Paralytic ileus may occur in spinal TB.

Introduction

Dorsal spinal TB is typically associated with neurological complications due to the narrow canal and thoracic kyphosis.^{1,2} Destruction of the intervertebral disk space and vertebral bodies often leads to anterior wedging, kyphosis and gibbus formation.^{3,4} Paraplegia and autonomic nervous system impairment may occur.^{5,6} Here we report a case of spinal tuberculosis accompanied by paralytic ileus and hypoalbuminemia, which were improved gradually after initial treatment.

Case report

A 56-year-old Javanese male was admitted complaining of weakness of both legs for 2 weeks. He complained of fatigue decreased sensitivity from approximately below the rib cage. He had difficulties with micturition and defecation and mild dull abdominal pain for 9 days. He denied any fever or chronic cough history and was previously well. There were no affected family or neighbours. Vital signs were normal. The abdomen was distended and tympanic. His body mass index was 24.2. Neurological examination revealed paraplegia and hypesthesia from the T7/T9 levels and below. Reflexes were within normal limits.

Hematological and blood chemical examinations other than high ALT and low albumin levels, were within normal limits (ALT 131 U/L, albumin 2.88 g/dL). A paralytic ileus appearance was seen on abdominal x-rays (Figure 1). A Chest x-ray was clear. Spinal MRI showed destructions of the right T5 and both T6 pedicles. There was a paravertebral abcess at T5/6 compressing the spinal cord and forming a curtain sign appearance causing edema at these levels. Abdominal MRI did not show evidence of TB of the gastrointestinal tract or lymphadenopathy (Figure 2).

An NG tube was inserted. The patient was treated for hypoalbuminemia and ileus with intravenous aminofusin and 5% dextrose in water solutions, ranitidine and vitamins B1, B6 and B12. Anti TB chemotherapy was commenced 500 mg of isoniazid,

R)

Figure 1. A plain abdominal x-ray of the patient showed coiled spring and bowel dilatation mixed with prominent fecal material with distribution until pelvic cavity.

450 mg of rifampicin, 1000 mg of ethambutol, 1500 mg pyrazinamide daily. Within 9 days, abdominal fullness improved and general condition improved. Further treatment and investigation were halted due to the patient's wishes.

CONTACT Viskasari P. Kalanjati 🔯 vkalanjati@gmail.com, viskasari-p-k@fk.unair.ac.id 💼 Faculty of Medicine, Universitas Airlangga—Dr. Soetomo General Hospital, Surabaya, Indonesia. *Equal first authors



ARTICLE HISTORY

KEYWORDS

inflammation

Revised 10 June 2019 Accepted 1 July 2019

Received 15 February 2019

Pott's disease; paraplegia;

intestinal obstruction;

Check for updates

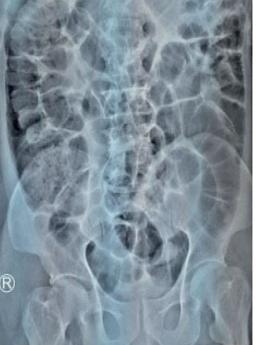

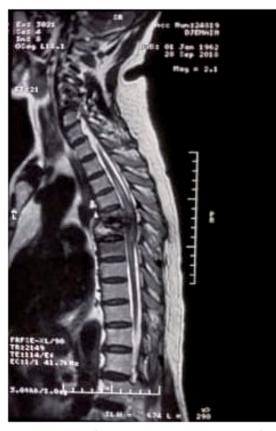

Figure 2. A sagittal view of cervicothoracal MRI with contrast of the patient showed destruction of the fifth and sixth thoracic vertebral bodies and a compression of the spinal cord by an abcess at the concomitant levels.

Discussion

Our patient suffered from spinal TB was suspected of having abdominal TB as well. We found no electrolyte disturbances that often accompany paralytic ileus. Several medications have been associated with paralytic ileus, including anticholinergics, opiates, calcium channel blockers, clonidine, and psychotropic but our patient was taking no such medications.^{7,8}

The abdominal imaging did not show the cause of the ileus. It can be caused by bowel obstruction from TB but we found no evidence of that.

Autonomic nervous system impairment due to the spondylosis tuberculosis could cause a sympathetic and parasympathetic outflow disturbance to the gastrointestinal tract; this would disrupt the peristalsis and cause adynamic ileus.^{9,10}

Instead of mechanical obstruction, pseudo-obstruction due to neuropathy was the likely mechanism in this case. Inflammation affecting the lateral horn of the spinal cord may cause over-activity of the sympathetics.^{9–11} The autonomic imbalance lead to impaired peristalsis.^{11–13} In addition; the enteric nervous system may also be compromised, thus contributing to the pathophysiology.^{12,13}

Adynamic ileus has been reported previously in spinal cord injury due to causes other than tuberculosis i.e. thoracolumbar compression fractures of T8, T12 and L4;¹⁴ post-lumbar spinal surgery due to the severe lumbar spinal stenosis of L1–L2 to L4–L5, an unstable degenerative spondylolisthesis at L4–L5 and a ruptured L4–L5 disc;¹⁵ and herpes zoster infection at L4 level.¹⁶ In these patients, specific causes of bowel mechanical obstruction were not found. The signs and symptoms of nausea, vomiting, abdominal discomfort, constipation and/or diarrhea with bowel dilatation showed in the abdominal x-rays were reported.^{14–16}

Conclusion

Paralytic ileus in a patient with spinal tuberculosis could be due to the mechanical or neurological complications.

Disclosure statement

No potential conflict of interest was reported by the authors.

ORCID

Viskasari P. Kalanjati 向 http://orcid.org/0000-0002-7005-0025

References

- Garg RK, Somvanshi DS. Spinal tuberculosis: a review. J Spinal Cord Med 2011;34:440–54.
- Ha KY, Kim YH. Late onset of progressive neurological deficits in severe angular kyphosis related to tuberculosis spondylitis. *Eur Spine J* 2016;25:1039–46.
- 3. Jain AK, Dhammi IK. Tuberculosis of the spine: a review. *Clin Orthop Relat Res* 2007;460:39–49.
- Jain AK, Kumar J. Tuberculosis of spine: neurological deficit. Eur Spine J 2013;22:624–33.
- Debi U, Ravisankar V, Prasad KK, Sinha SK, Sharma AK. Abdominal tuberculosis of the gastrointestinal tract: revisited. WJG 2014;20: 14831–40.
- Chalya PL, Mchembe MD, Mshana SE, Rambau P, Jaka H, Mabula JB. Tuberculous bowel obstruction at a university teaching hospital in Northwestern Tanzania: a surgical experience with 118 cases. World J Emerg Surg 2013;8:12.
- Wells CI, O'Grady G, Bissett IP. Acute colonic pseudo-obstruction: a systematic review of aetiology and mechanisms. WJG 2017;23:5634–44.
- Carreiro FT, Coelho SC, Horta AB, Sa J. Adynamic ileus and diarrhoea: a rare adverse effect of antidepressants. *BMJ Case Rep. 2015*; 2015:bcr2014208095.
- Wrenn SM, Parsons CS, Yang M, Malhotra AK. Acute large bowel pseudo-obstruction due to atrophic visceral myopathy: a case report. *Int J Surg Case Rep* 2017;33:79–83.
- Awad RA. Neurogenic bowel dysfunction in patients with spinal cord injury, myelomeningocele, multiple sclerosis and Parkinson's disease. WJG 2011;17:5035–48.
- Brock C, Brock B, Pedersen AG, Drewes AM, Jessen N, Farmer A. Assessment of the cardiovascular and gastrointestinal autonomic complications of diabetes. WJD 2016;7:321–32.
- Turner MP, Arndtz S, MacFaul G. Acute colonic pseudo-obstruction associated with abdominal paracentesis. *BMJ Case Rep* 2017;2017: bcr2016216077.
- 13. Watson N. Late ileus in paraplegia. Paraplegia 1981;19:13-6.
- Treadwell EL, Cunningham PR, Kowalski HM, Weaver MD. Thoracolumbar compression fractures presenting with an acute ileus. *J Natl Med Assoc* 1990;82:669–72.
- Feldman RA, Karl RC. Diagnosis and treatment of Ogilvie's syndrome after lumbar spinal surgery. Report of three cases. J Neurosurg 1992;76: 1012–6.
- Chung JY, Park JS, Kim YS. A rare cause of acute colonic pseudoobstruction: Ogilvie's syndrome caused by herpes zoster. J Neurogastroenterol Motil. 2017;23:616–7.