

Psychological Aspects of Precocious Puberty Child During the COVID-19 Pandemic

by Nur Rochmah

Submission date: 17-Mar-2023 11:07AM (UTC+0800)

Submission ID: 2039046294

File name: cts_of_Precocious_Puberty_Child_During_the_COVID-19_Pandemic.pdf (371.47K)

Word count: 3966

Character count: 21411

CASE REPORT

13

Psychological aspects of precocious puberty child during the COVID-19 pandemic

Nurul Ima Suciwiayati¹, Nur Rochmah²*, Muhammad Faizi², Fadhil Abiyyu¹

¹Faculty of Medicine, Universitas Airlangga, Dr Soetomo General Academic Hospital, Surabaya, Indonesia.

²Department of Child Health, Faculty of Medicine, Universitas Airlangga, Dr Soetomo General Academic Hospital, Surabaya, Indonesia.

Article Info

Received Apr 23, 2022
Revised Jun 17, 2022
Accepted Jul 20, 2022
Published Dec 1, 2022

25

Corresponding author:

Nur Rochmah
nur-r@fk.unair.ac.id

38

Keywords:

Precocious Puberty (PP)
Psychological aspect
COVID-19
Mental health

14

This is an open access article
under the CC BY-NC-SA
license
(<https://creativecommons.org/licenses/by-nc-sa/4.0/>)



ABSTRACT

37

Objective: To present a longitudinal case of a child with organic Central Precocious Puberty (CPP) that focused on medical, growth and development, and parent's psychological aspect during the COVID-19 pandemic.

Case Report: A 14-month old girl attended with major complaints of breasts enlargement and menstruation. The Tanner's stage was at A1M3P1 and the vagina showed reddish-brown spots. The patient's bone age was advanced (3 years and 6 months). USG examination showed a corpus uterine: cervix ratio of 2:1. GnRH stimulation test showed an elevated of FSH/LH and estradiol. MRI showed an extra-axial dense mass that leads to Hypothalamic Hamartoma (HH). The definitive diagnosis of this patient was organic CPP with HH. The patient was managed with GnRH analog. Precocious puberty (PP) becomes a financial and psychosocial burden for parents. The COVID-19 pandemic adds a double burden for the parents.⁴

Conclusion: During the COVID-19 pandemic, parents with PP children had a good psychological aspect if the child was comprehensively handled with adequate motivation and psychoeducation.

Cite this as : Suciwiayati, N.I., Rochmah, N., Faizi, M., et al. (2022). Psychological aspects of precocious puberty child during the COVID-19 pandemic. *Majalah Obstetri & Ginekologi*, 30(3), 139-145.
<https://doi.org/10.20473/mog.V30I32022.139-145>.

28

INTRODUCTION

Precocious puberty (PP) is a common condition in pediatric endocrinology cases. It is defined as the development of pubertal changes before 8 years old in girls. PP is responsible for early progression of secondary sexual characteristics, rapid bone maturation, final height reduction, inappropriate body appearance, and psychological behavioral abnormalities.^{1,2}

18

It is classified into central precocious puberty (CPP) and peripheral precocious puberty (PPP) types. CPP accounts for 80% of patients with PP. The frequency of CPP ranges between 1/5.000 – 1/10.000 and more frequent in girls. Gender ratio for girls:boys is between

3 : 1.³ Based on the data, 13 CPP cases were reported in Dr. Soetomo General Academic Hospital, Surabaya, Indonesia from January 2012 to June 2015 with girls : boys proportion was 10 : 3.

PP becomes a financial and psychosocial burdens for parents. Furthermore, the COVID-19 pandemic worsens the situation. An Italian study described that during and after the COVID-19 lockdown, the incidence of newly diagnosed and pubertal progression of CPP increased.⁴ A previous study explained that psychological stress caused by parents or parental conflicts could induce early puberty. The impact of COVID-19 increased stress and behavioral changes due to quarantine or social isolation.⁵ Parents may also pass their psychological



distress to children, leading to improper parenting behaviors, which may affect medical treatment and the outcome of children with PP.⁶

In this case report, we reported the monitoring of a child with organic CPP with Hypothalamic Hamartoma (HH) that focused on medical, growth and development, and parent's psychological aspect.

CASE REPORT

A 14-month-old girl attended the pediatric endocrinology outpatient, Dr. Soetomo General Hospital, on June 26, 2019 with major complaints of breasts enlargement and menstruation. The mother reported that she realized her daughter had breast development since six months of age and early menstruation was observed at 9-month of age for 3 days, then stopped, and happened again at 1-year of age. It started with brown blood and then bright red blood with mucus. Pubic and armpit hair were not found. There was no history of disease, trauma and drug or corticosteroid use in long time.

She was the third daughter and there was no history of taking any medicine nor radiation exposure during pregnancy. She was delivered spontaneously by midwife. The birth weight and length was 3100 gr and 49 cm. The patient had exclusive breastfeeding until 22-month-old then continued with formula milk. The immunization was up to date. She was able to stand at

age 11-month-old and walk by herself at age 13-month-old, talk fluently at age 17-month-old. The mother reported her first menstruating when she was 11-year-old and her father got bed wetting when he was 13-year-old. The father and the mother height are 160 cm and 150 cm. The mid parental height was 164 cm and the child predictive adult height was 140 – 157 cm.

Physical examination presented an alert girl, with body weight and height were 10 kg and 83 cm. Percentage of ideal body weight was classified as good nutrition. Growth velocity was 7.6 - 8.3 cm/year. Blood pressure was 90/50 mmHg, heart rate was 110 beats/minute, respiratory rate was 24 beats/minute, and axillary temperature was 36°C. Examination of head, neck, lungs, heart, abdomen and extremities were within normal limits. WHO Z-score plotting showed normal WAZ, WLZ, HcAZ and LAZ >2SD.

The patient had tanner stage 1 of armpit hair development, tanner stage 3 of breast development, and tanner stage 1 of pubic hair and genital development (AIM3P1). There were sign of vaginal discharge, labia minor development, and menstruation. Based on history taking and physical examination the working diagnose of this patient was suspicious PP. The patient was examined for bone age using Greulich and Pyle method and it was found that the predicted patient age was 3-year and 6-month with chronological age of 14 month. Ultrasonography (USG) showed a corpus uterine : cervix ratio was 2 : 1 (normal ratio <1).



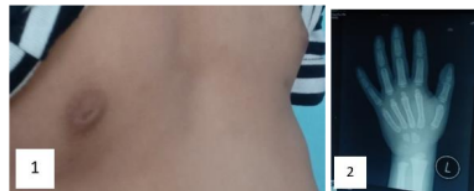

Figure 1 & 2. (1) Patient's breasts (Stage 3 breast development). (2) X-Ray of patient's left palm

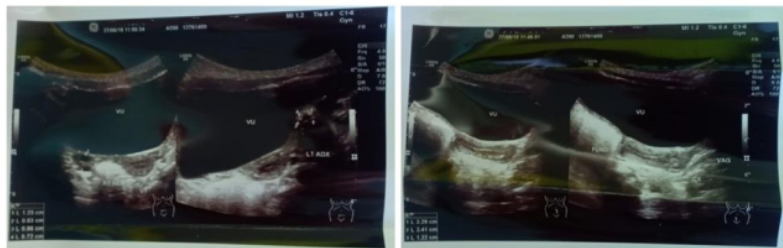

Figure 3. USG of patient's uterus and cervix

Table 1. Hormonal examination (GnRH Stimulation Test)

	Basal		2 hours after Leuprorelin		Normal value
	N	Interpretation	N	Interpretation	
LH	6.55	Elevated	23.33	Elevated	0.1 - 3.1
FSH	5.23	Normal	12.69	Elevated	0.46 - 5.98
Estradiol	28.67	Elevated	39.03	Elevated	6.00 - 27.00

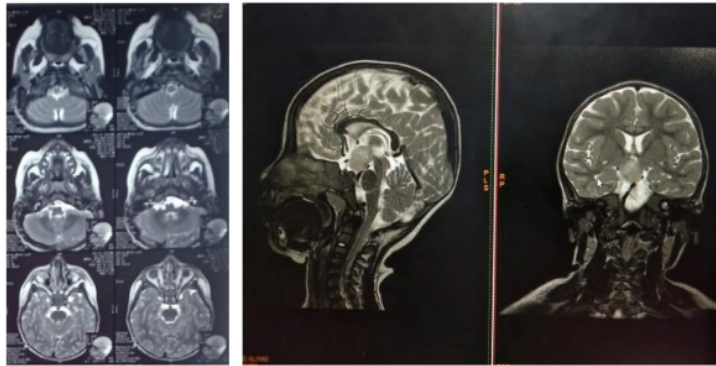

Figure 4. Patient's head MRI

33

A Gonadotropin-Releasing Hormone (GnRH) stimulation test is needed to differentiate CPP and PPP. CPP theoretically has hormonal abnormality and high level of estradiol, Follicle Stimulating Hormone (FSH) and Luteinizing Hormone (LH) after GnRH stimulation test.² The genes GABRA1, LIN28B, NPYR, TAC3, and TACR3 are associated with CPP.⁸ Laboratory examination after GnRH stimulation test found a high level of FSH/LH, FSH and LH ratio >1, and high level of estrogen. Head Magnetic Resonance Imaging (MRI) showed an extra-axial dense mass, 2.2 x 1.5 x 1.7 cm, in supra-cellular (from tuburus cinereum) that leads to HH. The definitive diagnosis of this patient was organic CPP with HH. The patient was in good condition after medication, and no adverse event occurred. Moreover, the patient had an MRI for follow-up.

DISCUSSION

Medical aspect

The patient was monitored for medical aspects from February - August 2020. Diagnosis of PP underlies on the growth spurt, advanced bone age, secondary sexual characteristic and an elevated LH, FSH, estradiol after GnRH stimulation test.^{1,9} At the final follow-up at 28-month, the patient had a good treatment compliance, LH

and FSH level was 0.16 and 1.15, and 4-year old of bone age (chronological age was 28-month).

Puberty is the developmental process that causes the secondary sexual characteristics and the capacity to reproduce. Breast development is one of the secondary sexual characteristics which normally (thelarche: the onset of breast buds) starts between 8 and 13 years of age, followed within a few years by pubic hair growth (pubarche: the onset of pubic hair).^{1,9} It begins with the activation of the hypothalamic-pituitary-gonadal axis and ends with the attainment of reproductive capability and the acquisition of adult body in terms of composition and habitus.

Pathological conditions in which puberty occurs early are divided into PP, premature adrenarche, McCune-Albright syndrome, and premature thelarche.¹⁰ Menstruation is an important phase which is influenced by the psychological (signs of adulthood, female identity) and physiological factors (normal hypothalamus-pituitary-ovarian axis, basis for fertility and reproduction).¹¹ Early menarche is menarche which occurs at the age before 10-year old and part of PP. Early menarche increases the risk of obesity, hypertension, type 2 diabetes mellitus, ischemic heart disease, stroke, cardiovascular disease, and cancer.^{11,12}



Table 2. Patient’s medical aspect monitoring schedule

Parameters	Month of observation					
	1	2	3	4	5	6
Patient’s complaints	✓	✓	✓	✓	✓	✓
Vital signs and clinical symptoms	✓	✓	✓	✓	✓	✓
Bone age	✓					✓
Laboratory Results						
LH	✓					✓
FSH	✓					✓
Estradiol						✓
Regularity of drug injection	✓	✓	✓	✓	✓	✓
No drug side effect	✓	✓	✓	✓	✓	✓

The patient’s bone age (3-year and 6-month) increased because the increasing bone age in PP is ≥ 2.5 SD or ≥ 2 years from chronological age and bone age/chronological age ratio is >1 .⁹ Sex steroid hormone (estradiol) influences growth stimulation in girls. Hence, it stimulates bone maturation and at the end of the puberty, the bone stops growing. To assess the extent a child has grown, it is necessary to calculate the stage of sexual development, height, and bone age.^{7,13}

GnRH stimulation test is a gold standard to identify CPP. The results of the GnRH stimulation test that showed a LH and FSH ratio >1 and an increase in LH 5-8 IU/liter confirmed the diagnosis of CPP.¹⁴ Head MRI intends to evaluate intracranial lesion in CPP. Most causes of CPP are idiopathic and in selective cases are resulted by organic causes.^{15,16} HH is a disorder of the central nervous system (CNS) and relates to endocrinological and neurological disorders. HH as progenitor hypothalamus-pituitary-gonad axis, which contains normal neuron (astrocytes), expresses TgF alpha and beta to produce GnRH. The appearance of endocrinology symptoms are PP, obesity, acromegaly, and hypopituitarism.¹⁷ The incidence of HH has increased with the use of MRI.¹⁰ Kumar et al., mentioned that the HH prevalence on CPP was around 21% - 49%.¹⁸

HH without neurological symptoms does not require surgery, thus long-term medical therapy is a must. Medical therapy is a GnRH analog to suppress the hypothalamus-pituitary-gonad pathway by giving constant stimulation to gonadotroph pituitary cells. The stimulation will result in the desensitization of gonadotroph cells and the suppression of gonadotropin (LH and FSH) production which in the end will reduce sex hormone production from gonad (ovarium).¹⁹ The goals of the therapy are to slow down the growth rate and the bone maturation, prevent short adult height, avoid emotional and psychological stress.² The patient

received an intramuscular injection of leuporelin acetate 1.8 mg every 4 weeks. In general, the treatment can be stopped at the age of physiological puberty (10 – 11 years old for girls). Development of puberty will reoccur about one year (± 18 -month) after stopping the treatment. In idiopathic CPP, the earlier therapy is started, the better the prognosis will be. In organic CPP, the prognosis depends on the cause and location of the lesion in the CNS.²⁰

Growth and development aspect

The patient was monitored for growth and development aspects from February - August 2020. During the observation, it showed that the patient's height did not increase significantly (<5 cm/year) and the height curve started to slope and corresponded to the mid parental height. Tanner’s stage regressed to A1M2P1. The aspects of language development, fine and gross motor skills, social personal, and cognitive-intelligence functions were good.

Growing up is a hallmark of puberty with the height rate becomes sudden (height spurt). Premature puberty will lead to a decrease in adult height to compensate for premature maturation of the bones. PP shortens the duration of prepubertal and pubertal growth so that they can not reach the maximum peak amplitude. The therapy is aimed to restore the duration of prepubertal in order to reach the target of the height prediction.^{20,21} Tanner's stage is a parameter that is used to determine the sex maturity rating from a value of 1 to 5.¹⁴ The development of breasts and pubic hair is the main concern in girls during puberty. Development of secondary sex characteristics, which are ovarian and uterine size, growth rate, and bone maturation are monitored by clinically, sonographically, and radiologically. In most of the patients, the reduction occurred after 6 months of treatment.²²



Table 3. Patient’s growth and development aspect monitoring schedule

Parameters	Month of observation					
	1	2	3	4	5	6
Growth Aspect						
Height	✓	✓	✓	✓	✓	✓
Weight	✓	✓	✓	✓	✓	✓
Head Circumference	✓					✓
Development Aspect						
Denver II	✓			✓		✓
CAT CLAMS	✓			✓		✓

Developmental Quotient (DQ) is a scoring system that describes the proportion of normal children’s development at that age. The development of children is said to be normal if DQ in language and visual-motor skills and Full Scale DQ are >85.²³ The patient has Denver II and FSDQ >85. According to some studies, there is no intellectual function and academic score difference between PP patient and normal child. However, there is a difference in performance IQ, which the former scores lower. This is presumably because early maturation is associated with lower spatial development due to weakness in the function of the right hemisphere.²⁴ Early puberty is linked with a higher risk of mental health and behavior problems. Maturation abnormality due to early puberty is influenced by sudden hormonal changes that lead to emotional overload and behavioral changes.²⁵

Parent’s psychological aspect in COVID-19 pandemic era

The parent’s psychological aspect was measured by the Parental Stress Scale (PSS). The PSS is developed by Berry and Jones in 1995 to measure the levels of stress experienced by the parents. The tool consists of 18 self-report scale items that represent positive and negative themes of parenthood. Respondents agree or disagree in terms of their typical relationship with their children with a 5-point scale. Overall possible score on the scale range from 18 – 90 and the higher the score, the higher the level of parental stress. Higher level of parental stress relates to lower level of parental sensitivity to the child, poorer child behavior, and lower quality of parent-child relationships. The validity of PSS scores was supported by predicted correlations with measures of relevant emotions and role satisfaction and significant discrimination between mothers of children in treatment for emotional/behavioral problems and developmental disabilities and mothers of children not receiving treatment.²⁶ COVID-19 pandemic led to community-wide measures, affecting parents and

²⁴ children. Parents of children with PP were reported having a higher level of stress, worse mental health, and a financial burden.^{27,28} Psychoeducation and motivation from health workers at all levels of health facilities are urgently needed.

In this case, the PSS is presented. The questionnaire was filled out by the patient’s parents (parent-reported). The result of PSS score was 24 which is a low level of PSS. It indicates that PP patients who are treated have a good influence on the psychosocial condition of the parents. The existence of good psychoeducation and government health insurance to get the convenience of treatment have an effect on the psychology of the parents. Children with abnormal puberty may have an early evaluation to improve patients prognosis and quality of life. The limitation of this case report was that it only presented one case, so there was a lack of ability to generalize.

CONCLUSION

We presented a longitudinal case of 14-month old girl with organic CPP with HH, in which long term GnRH analog was chosen as the main therapy. From the result of 6-month observation, it obtained a good medical and growth and development aspect outcomes. The parent’s psychological aspect which measured by the PSS score showed a good score when the PP patient handled comprehensively with good motivation and psycho-education during the COVID-19 pandemic.

DISCLOSURES

Acknowledgment

⁷ Thanks to all the study participants and the endocrine team of Dr. Soetomo General Academic Hospital, Surabaya, Indonesia, for their support.



Conflict of interest

The authors report there are no competing interests to declare.

Patient's consent for publication

The patient's parents signed the informed consent form and agreed that this case report is published.

Funding

This research has received no external funding.

Author contribution

All authors have contributed to all processes in this research, including preparation, data gathering and analysis, drafting and approval for publication of this manuscript.

REFERENCES

1. Fuqua JS. Treatment and outcomes of precocious puberty: an update. *J Clin Endocrinol Metab.* 2013;98(6):2198-207. doi: 10.1210/jc.2013-1024. Epub 2013 Mar 20. PMID: 23515450.
2. Berberoğlu M. Precocious puberty and normal variant puberty: definition, etiology, diagnosis and current management. *J Clin Res Pediatr Endocrinol.* 2009;1(4):164-74. doi: 10.4274/jcrpe.v1i4.3. Epub 2009 May 2. PMID: 21274291; PMCID: PMC3005651.
3. Phillip M, Lazar L. Precocious puberty: growth and genetics. *Horm Res.* 2005;64 Suppl 2:56-61. doi: 10.1159/000087760. PMID: 16286772.
4. Stagi S, De Masi S, Bencini E, et al. Increased incidence of precocious and accelerated puberty in females during and after the Italian lockdown for the coronavirus 2019 (COVID-19) pandemic. *Ital J Pediatr.* 2020;46(1):165. doi: 10.1186/s13052-020-00931-3. PMID: 33148304; PMCID: PMC7609833.
5. Chioma L, Bizzarri C, Verzani M, et al. Sedentary lifestyle and precocious puberty in girls during the COVID-19 pandemic: an Italian experience. *Endocr Connect.* 2022;11(2):e210650. doi: 10.1530/EC-21-0650. PMID: 35029543; PMCID: PMC8859940.
6. Demaria F, Vicari S. COVID-19 quarantine: Psychological impact and support for children and parents. *Ital J Pediatr.* 2021;47(1):58. doi: 10.1186/s13052-021-01005-8. PMID: 33750452; PMCID: PMC7941406.
7. Kim HK, Kee SJ, Seo JY, et al. Gonadotropin-releasing hormone stimulation test for precocious puberty. *Korean J Lab Med.* 2011;31(4):244-9. doi: 10.3343/kjlm.2011.31.4.244. Epub 2011 Oct 3. PMID: 22016677; PMCID: PMC3190002.
8. Shim YS, Lee HS, Hwang JS. Genetic factors in precocious puberty. *Clin Exp Pediatr.* 2022;65(4):172-81. doi: 10.3345/cep.2021.00521. Epub 2021 Oct 18. PMID: 34665958; PMCID: PMC8990949.
9. Faizi M, Artati RD, Pulungan AB. Diagnosis dan tata laksana pubertas prekoks sentral. *Pedoman Praktek Klinik Ikatan Dokter Anak Indonesia.* [Internet]. 2017. Available from: <http://spesialis1.ika.fk.unair.ac.id/wp-content/uploads/2018/03/PPK-Pubertas-Prekoks-Sentral.pdf>
10. Kotwal N, Yanamandra U, Menon AS, et al. Central precocious puberty due to hypothalamic hamartoma in a six-month-old infant girl. *Indian J Endocrinol Metab.* 2012;16(4):627-30. doi: 10.4103/2230-8210.98027. PMID: 22837930; PMCID: PMC3401770.
11. Manjila S, Vogel TW, Chen Y, et al. Hypothalamic hamartoma simulating a suprasellar arachnoid cyst: resolution of precocious puberty following microsurgical lesion resection. *J Neurosurg Pediatr.* 2014;14(1):101-7. doi: 10.3171/2014.4.PEDS13371. Epub 2014 May 16. PMID: 24835046.
12. Batubara JR, Bambang Tridjaja AAP, Pulungan AB. *Buku ajar endokrinologi anak [Textbook on pediatric endocrinology].* Edisi I. Jakarta: Badan Penerbit IDAI; 2010.
13. Cailliet P, Laurent M, Bastuji-Garin S, et al. Optimal management of elderly cancer patients: usefulness of the Comprehensive Geriatric Assessment. *Clin Interv Aging.* 2014;9:1645-60. doi: 10.2147/CIA.S57849. PMID: 25302022; PMCID: PMC4189720.
14. Hochberg Z. *Practical algorithms in pediatric endocrinology.* Karger Medical and Scientific Publishers; 2007.
15. Chalumeau M, Chemaitilly W, Trivin C, et al. Central precocious puberty in girls: an evidence-based diagnosis tree to predict central nervous system abnormalities. *Pediatrics.* 2002;109(1):61-7. doi: 10.1542/peds.109.1.61. PMID: 11773542.
16. Brown JJ, Warne GL. Growth in precocious puberty. *Indian J Pediatr.* 2006;73(1):81-8. doi: 10.1007/BF02758267. PMID: 16444068.
17. García H, Youlton R, Burrows R, et al.; Rama de Endocrinología Pediátrica de la Sociedad Chilena de Pediatría. Consenso sobre el diagnóstico y tratamiento de la pubertad precoz central [Consensus on the diagnosis and treatment of central early puberty]. *Rev Med Chil.* 2003;131(1):95-110. Spanish. PMID: 12643227.

18. Ng SM, Kumar Y, Cody D, et al. Cranial MRI scans are indicated in all girls with central precocious puberty. *Arch Dis Child*. 2003;88(5):414-8; discussion 414-8. doi: 10.1136/adc.88.5.414. PMID: 12716713; PMCID: PMC1719560.
19. Léger J, Reynaud R, Czernichow P. Do all girls with apparent idiopathic precocious puberty require gonadotropin-releasing hormone agonist treatment? *J Pediatr*. 2000;137(6):819-25. doi: 10.1067/mpd.2000.109201. PMID: 11113839.
20. Léger J, Carel JC. Central Precocious Puberty - Management and Long-term Outcomes. *Eur Endocrinol*. 2015;11(1):45-6. doi: 10.17925/EE.2015.11.01.45. Epub 2015 Apr 11. PMID: 29632569; PMCID: PMC5819064.
21. Xhrouet-Heinrichs D, Lagrou K, Heinrichs C, et al. Longitudinal study of behavioral and affective patterns in girls with central precocious puberty during long-acting triptorelin therapy. *Acta Paediatr*. 1997;86(8):808-15. doi: 10.1111/j.1651-2227.1997.tb08602.x. PMID: 9307158.
22. Stoppelbein L, Greening L, Moll G, et al. Factor analyses of the Pediatric Symptom Checklist-17 with African-American and Caucasian pediatric populations. *J Pediatr Psychol*. 2012;37(3):348-57. doi: 10.1093/jpepsy/jsr103. Epub 2011 Dec 14. PMID: 22171075.
23. Mensah FK, Bayer JK, Wake M, et al. Early puberty and childhood social and behavioral adjustment. *J Adolesc Health*. 2013;53(1):118-24. doi: 10.1016/j.jadohealth.2012.12.018. Epub 2013 Apr 1. PMID: 23558038.
24. Mendle J, Turkheimer E, Emery RE. Detrimental psychological outcomes associated with early pubertal timing in adolescent girls. *Dev Rev*. 2007;27(2):151-71. doi: 10.1016/j.dr.2006.11.001. PMID: 20740062; PMCID: PMC2927128.
25. Williams VSL, Soliman AM, Barrett AM, et al. Review and evaluation of patient-centered psychosocial assessments for children with central precocious puberty or early puberty. *J Pediatr Endocrinol Metab*. 2018;31(5):485-95. doi: 10.1515/jpem-2017-0465. PMID: 29649000.
26. Berry JO, Jones WH. The parental stress scale: Initial psychometric evidence. *J Soc Pers Relat*. 1995;12(3):463-472. doi:10.1177/0265407595123009.
27. A L van Tilburg M, Edlynn E, Maddaloni M, et al. High levels of stress due to the SARS-CoV-2 pandemic among parents of children with and without chronic conditions across the USA. *Children (Basel)*. 2020;7(10):193. doi: 10.3390/children7100193. PMID: 33096787; PMCID: PMC7589303.
28. Kaltiala-Heino R, Marttunen M, Rantanen P, et al. Early puberty is associated with mental health problems in middle adolescence. *Soc Sci Med*. 2003;57(6):1055-64. doi: 10.1016/s0277-9536(02)00480-x. PMID: 12878105.



Psychological Aspects of Precocious Puberty Child During the COVID-19 Pandemic

ORIGINALITY REPORT

19%

SIMILARITY INDEX

16%

INTERNET SOURCES

15%

PUBLICATIONS

0%

STUDENT PAPERS

PRIMARY SOURCES

1	eprints.lancs.ac.uk Internet Source	1%
2	www.library.nd.gov Internet Source	1%
3	www.coursehero.com Internet Source	1%
4	ijbs-udayana.org Internet Source	1%
5	repository.unair.ac.id Internet Source	1%
6	www.frontiersin.org Internet Source	1%
7	Nur Rochmah, Muhammad Faizi, Suhasta Nova, Retno Asih Setyoningrum, Sukmawati Basuki, Anang Endaryanto. "CTLA-4 CT-60 A/G and CTLA-4 1822 C/T Gene Polymorphisms in Indonesians with Type 1 Diabetes Mellitus", The Application of Clinical Genetics, 2022 Publication	1%

8	www.ncbi.nlm.nih.gov Internet Source	1 %
9	ijotonweb.org Internet Source	1 %
10	pubmed.ncbi.nlm.nih.gov Internet Source	1 %
11	www.scielo.br Internet Source	1 %
12	"Handbook of Growth and Growth Monitoring in Health and Disease", Springer Nature, 2012 Publication	1 %
13	lib.pusan.ac.kr Internet Source	1 %
14	media.neliti.com Internet Source	<1 %
15	journals.cambridge.com.au Internet Source	<1 %
16	www.hindawi.com Internet Source	<1 %
17	Naveen Mehrotra. "Intracranial tumors in first year of life: the CHEO experience", Child s Nervous System, 06/24/2009 Publication	<1 %
18	mansapublishers.com Internet Source	<1 %

19	www.biomedcentral.com Internet Source	<1 %
20	www.semmes-murphey.com Internet Source	<1 %
21	John S. Fuqua. "Treatment and Outcomes of Precocious Puberty: An Update", The Journal of Clinical Endocrinology & Metabolism, 2013 Publication	<1 %
22	garuda.kemdikbud.go.id Internet Source	<1 %
23	D Xhrouet-Heinrichs. "Longitudinal study of behavioral and affective patterns in girls with central precocious puberty during long-acting triptorelin therapy", Acta Paediatrica, 01/21/2008 Publication	<1 %
24	www.bzu.edu.pk Internet Source	<1 %
25	www.ijscia.com Internet Source	<1 %
26	www.mdpi.com Internet Source	<1 %
27	Lee, Dong Seong, Na Yung Ryoo, Sun Hee Lee, Sollip Kim, and Jae Hyun Kim. "Basal luteinizing hormone and follicular stimulating hormone: is it sufficient for the diagnosis of	<1 %

precocious puberty in girls?", *Annals of Pediatric Endocrinology & Metabolism*, 2013.

Publication

28

Yu Ding, Juan Li, Yongguo Yu, Peirong Yang, Huaiyuan Li, Yongnian Shen, Xiaodong Huang, Shijian Liu. "Evaluation of basal sex hormone levels for activation of the hypothalamic-pituitary-gonadal axis", *Journal of Pediatric Endocrinology and Metabolism*, 2018

Publication

29

Kazuki Matsubara, Shinji Higuchi, Yoh Watanabe, Kana Kitayama, Yuki Yamada, Tohru Yorifuji. "Increased frequency of central precocious puberty during the coronavirus disease (COVID-19) pandemic at a single center in the Osaka Metropolitan Area of Japan", *Clinical Pediatric Endocrinology*, 2022

Publication

30

Research and Perspectives in Endocrine Interactions, 2015.

Publication

31

acikbilim.yok.gov.tr

Internet Source

32

hopkinshumanitarianhealth.org

Internet Source

33

Haldar, Avijit, Saumen K. Pal, Sandip Chakraborty, Mausumi Hazorika, Subhransu

<1 %

<1 %

<1 %

<1 %

<1 %

<1 %

Pan, Debasis Majumdar, Chanchal K. Biswas, Aditi Patra, Rouhollah Mirmahmoudi, and Bukkaaraya S. Prakash. "Endocrine markers for identifying prolificacy potential and predicting fetal number in goats", Animal Reproduction Science, 2013.

Publication

34

Mark A. Ferro, Samantha B. Meyer, Jennifer Yessis, Shannon V. Reaume, Ellen Lipman, Jan Willem Gorter. "COVID-19-Related Psychological and Psychosocial Distress Among Parents and Youth With Physical Illness: A Longitudinal Study", Frontiers in Psychiatry, 2021

Publication

<1 %

35

www.pubmedcentral.nih.gov

Internet Source

<1 %

36

"The Human Hypothalamus", Springer Science and Business Media LLC, 2021

Publication

<1 %

37

"When Puberty is Precocious", Springer Science and Business Media LLC, 2007

Publication

<1 %

38

Kyu Hee Choi, Seung Chan Park. "An increasing tendency of precocious puberty among Korean children from the perspective of COVID-19 pandemic effect", Frontiers in Pediatrics, 2022

<1 %

Publication

Exclude quotes On

Exclude bibliography On

Exclude matches Off

Psychological Aspects of Precocious Puberty Child During the COVID-19 Pandemic

GRADEMARK REPORT

FINAL GRADE

/100

GENERAL COMMENTS

Instructor

PAGE 1

PAGE 2

PAGE 3

PAGE 4

PAGE 5

PAGE 6

PAGE 7
